

## CASE REPORT

# Autoimmunity and immunodeficiency at the crossroad: autoimmune disorders as the presenting feature of selective IgM deficiency

Corrado Campochiaro,<sup>1</sup> Sirin Atay,<sup>1</sup> Kristina E N Clark,<sup>1</sup> Voon Ong,<sup>2</sup> Christopher P Denton<sup>2</sup>

<sup>1</sup>Centre for Rheumatology and Connective Tissue Diseases, Royal Free Hospital, London, UK  
<sup>2</sup>Department of Experimental Rheumatology, Centre for Rheumatology and Connective Tissue Diseases, Royal Free Hospital, London, UK

**Correspondence to**  
 Dr Christopher P Denton,  
 c.denton@ucl.ac.uk

Accepted 17 December 2018

## SUMMARY

Selective immunoglobulin M deficiency (sIgMD) is an immunodeficiency with undefined pathogenesis and commonly presenting with recurrent infections.<sup>1</sup> The European Society for Immunodeficiencies Registry defines sIgMD as a serum IgM level repeatedly below 2 SD of normal with normal levels of serum IgA, IgG and IgG subclasses, normal vaccination responses, absence of T-cell defects and absence of causative external factors. Rarely it can also be associated with autoimmune diseases.<sup>2–7</sup> Here we describe a patient with primary sIgMD; who presented with multiple autoimmune diseases without a history of recurrent infections and we provide a short literature review on sIgMD and autoimmune diseases.

sIgMD diagnosed after the onset of autoimmune diseases.<sup>8</sup>

## CASE PRESENTATION

The patient was referred to our Rheumatology Department in 2011, at the age of 28 years. He presented with psoriasis and severe Raynaud's signs. He also had Hashimoto's disease and history of dysautonomia. The Raynaud's signs started when he was 14 years old. Over the years, he had developed chilblains on both fingers and toes. He never had true digital ulceration or cutaneous vasculitis. During his first presentation, he also had a degree of synovitis of the hands, arthralgias of both wrists and PIP joints, puffy fingers and myalgias.

## INVESTIGATIONS

Given his background of multiple autoimmune diseases, we suspected an underlying disorder and checked serum Ig levels (nephelometry). Surprisingly, before starting the therapy, his IgM serum levels were below the normal range (0.1 g/L) with normal serum IgG (7.5 g/L) and IgA (2.1 g/L). The patient had never been treated with corticosteroids or immunosuppressant drugs which could cause immunodeficiency and there was no family history of any immunodeficiency. The Ig serum levels were repeated after 6 months, before starting any immunosuppressive treatment, and they confirmed the presence of low serum IgM (0.1 g/L) with normal serum IgG (7.3 g/L) and IgA (2.2 g/L). IgG subclasses were also within the normal range (IgG1 4.7 g/L, IgG2 1.8 g/L, IgG3 0.4 g/L and IgG4 0.3 g/L). Immunodeficiency panel including B and T cells and HIV ruled out any other disorder in B or T cells. To confirm his sIgMD, we checked the antibody titre responses to the pneumococcal polysaccharide and tetanus antigens and they showed adequate specific antibody response.

Blood tests revealed ANA positivity >1:1000 with a coarse speckled pattern and anti-U1RNP positivity. CCP and ANCA were negative. Organ surveillance (with echocardiogram and lung function tests) did not show any lung or heart involvement.

## TREATMENT

The patient met Khan's criteria for mixed connective tissue disease (anti-U1RNP, Raynaud's

## BACKGROUND

Immunoglobulin (Ig) M is the first Ig produced by B lymphocytes during the immune response and most of the primary humoral immune responses are mediated by IgM.<sup>8</sup> IgM is found in two types: membrane-bound (located on the surface of B cells) and secreted IgM. The normal concentration of IgM in the serum is approximately 37–286 mg/dL.<sup>8</sup>

Selective IgM deficiency (sIgMD) is an immunodeficiency characterised by low serum IgM levels (<0.20 g/L in children and <0.30 g/L in adults or <2 SD below the age-adjusted mean), alongside normal number and function of B and T lymphocytes, normal serum IgG and IgA levels (the IgE levels can be increased) and without other identifiable immunodeficiency.<sup>1,8</sup>

The most common clinical manifestation of sIgMD is recurrent infections such as upper and lower respiratory tract infections (otitis media, chronic sinusitis, bronchitis, bronchiectasis and pneumonia), urinary tract infections and less frequently meningitis, sepsis, diarrhoea, cholangitis, hepatitis, chronic candidiasis, deep tissue and liver abscess.<sup>9–15</sup> Patients can also be asymptomatic or present with allergies,<sup>9</sup> autoimmune diseases and malignancies. Presentation with autoimmune diseases is more common in adults rather than children.<sup>9</sup> sIgMD is considered a rare disease with an estimated prevalence of 0.03%.<sup>16–18</sup> There have been fewer than 300 cases reported in the literature and only a few cases describing patients with



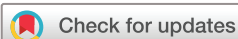

© BMJ Publishing Group Limited 2019. No commercial re-use. See rights and permissions. Published by BMJ.

**To cite:** Campochiaro C, Atay S, Clark KEN, *et al.* *BMJ Case Rep* 2019;**12**:e223180. doi:10.1136/bcr-2017-223180

phenomenon, synovitis and puffy fingers) but not for systemic lupus erythematosus (SLE) or systemic sclerosis.<sup>19</sup> He was initially treated with nifedipine, hydroxychloroquine 400 mg daily and iloprost infusions.

## OUTCOME AND FOLLOW-UP

Over 6 years, the patient has remained well and has never developed any serious infection. The IgM levels have been constantly low and remained stable with hydroxychloroquine. No modification over the other Ig classes and IgG subclasses were observed over the 6 years. The immunodeficiency panel has been repeated and confirmed the absence of B-cell and T-cell disorder. His Raynaud's and musculoskeletal symptoms have been well controlled with the therapy initially prescribed.

## DISCUSSION

SIgMD is a rare primary immunodeficiency with various clinical manifestations. The diagnosis is based on isolated low or undetectable serum IgM levels in the absence of accompanying immunodeficiencies. In this report, we presented a case of sIgMD in a patient with uncommon clinical manifestations who was previously diagnosed with multiple autoimmune diseases. To our knowledge, this is the first case describing sIgMD diagnosed after the onset of multiple autoimmune diseases and it highlights the relationship between autoimmune diseases and selective IgM deficiency. The underlying mechanism of sIgMD is still unknown. There is currently no evidence to support any specific genetic mutation nor a definitive inheritance pattern. Russell-Silver syndrome, chromosome abnormality in 22q11.2 and chromosomes 1 and 18 have been reported with sIgMD. However, these associations require further research before being confirmed.<sup>9</sup> Despite normal or elevated serum IgG and IgA levels and normal counts of T and B lymphocytes, there is an increased susceptibility to infections in patients with sIgMD; which may be explained by an impairment in B-cell or T-cell function.<sup>9</sup> A significant increase in CD8<sup>+</sup>Treg cells and CD2<sup>+</sup>low B cells has been reported in some patients.<sup>20</sup> Increased activity of IgM-specific suppressor T lymphocytes was demonstrated in a 66-year-old male patient with giant leiomyoma and sIgMD.<sup>21</sup> In one of the patients diagnosed with SLE and sIgMD,<sup>3</sup> it was found that the cell surface IgM expression was normal, thereby suggesting a possible defect in the secretion of IgM. A study on immunoglobulins in patients with sIgMD also indicates an inhibitory effect of patients' IgG on IgM production.<sup>4</sup>

We searched the English Literature and we found six cases of patients diagnosed with primary sIgMD and autoimmune diseases. Two of them had SLE<sup>2,3</sup> with single cases of Hashimoto's disease,<sup>4</sup> glomerulonephritis,<sup>5</sup> autoimmune hepatitis<sup>6</sup> and adult-onset Still Disease.<sup>7</sup> The mean age at diagnosis was 55 years. The male to female ratio is 2:3.

In all cases, the patients were diagnosed after the onset of the autoimmune disease except the patient who was diagnosed with glomerulonephritis which was initially considered as postinfectious and was subsequently confirmed histologically as autoimmune glomerulonephritis.<sup>5</sup> Only one of these five patients presented recurrent infections which is the most common clinical presentation of sIgMD.<sup>3</sup>

During the follow-up, the serum IgM levels of one patient increased after treatment thus, this case was reclassified as secondary sIgMD.<sup>4</sup> There are no follow-up data of the four remaining patients.

The relationship between low serum IgM levels and increased susceptibility to autoimmune conditions is yet to be defined since

high IgM levels can also be associated with autoimmune diseases. There are studies suggesting that the absence or decreased levels of IgM impact the removal of self-antigens and clearing of apoptotic cells.<sup>8</sup> The demonstration of the effect of IgM on B-cell development and prevention from autoantibody formation may further clarify the role of IgM in autoimmunity.<sup>22</sup> The triggering effect of recurrent infections was postulated as the cause of autoimmunity in a patient with autoimmune glomerulonephritis.<sup>5</sup> Our case raises the hypothesis that low IgM may be permissive to increased infection and immunostimulation which may predispose to autoimmunity. This may be especially the case in the context of immune dysregulation secondary to the condition.

It is clear that the pathogenesis of sIgMD is still poorly understood and its clinical manifestations can vary. The treatment for sIgMD is not specific. The use of prophylactic antibiotics is not recommended. The other therapy option is intravenous Ig. In the case of secondary sIgMD, the treatment of the associated diseases can improve the immunodeficiency. However, there is no evidence to indicate suggesting a secondary sIgMD in our patient.

## Learning points

- ▶ Selective immunoglobulin M deficiency (sIgMD) should be taken into consideration when evaluating patients with multiple autoimmune diseases as the presence of this immunodeficiency can manifest sometimes only with autoimmunity.
- ▶ The application of a simple test such as Ig levels could be highly important in detecting this overlooked immunodeficiency in patients with autoimmune diseases.
- ▶ Although there are not any specific treatments or prophylactic procedures for sIgMD, these patients should be looked after closely to prevent potentially lethal infections.
- ▶ The deficiency of serum IgM may impact the clearance of self-antigens and induce secondary autoimmune disease.

**Contributors** CC and SA: wrote the manuscript. VO, CPD and KENC revised it and substantially contributed to the latest version.

**Funding** The authors have not declared a specific grant for this research from any funding agency in the public, commercial or not-for-profit sectors.

**Competing interests** None declared.

**Patient consent** Obtained.

**Provenance and peer review** Not commissioned; externally peer reviewed.

## REFERENCES

- 1 Chovanцова Z, Kralickova P, Pejchalova A, *et al*. Selective IgM deficiency: clinical and laboratory features of 17 patients and a review of the literature. *J Clin Immunol* 2017;37:559–74.
- 2 Tanaka A, Kasahara M, Miyawaki T, *et al*. [A case of selective IgM deficiency associated with systemic lupus erythematosus]. *Nihon Jinzo Gakkai Shi* 1996;38:185–90.
- 3 Takeuchi T, Nakagawa T, Maeda Y, *et al*. Functional defect of B lymphocytes in a patient with selective IgM deficiency associated with systemic lupus erythematosus. *Autoimmunity* 2001;34:115–22.
- 4 Kimura S, Tanigawa M, Nakahashi Y, *et al*. Selective IgM deficiency in a patient with Hashimoto's disease. *Intern Med* 1993;32:302–7.
- 5 Antar M, Lamarche J, Peguero A, *et al*. A case of selective immunoglobulin M deficiency and autoimmune glomerulonephritis. *Clin Exp Nephrol* 2008;12:300–4.
- 6 Arahata M, Tajiri K, Nomoto K, *et al*. A novel type of selective immunoglobulin m deficiency in a patient with autoimmune liver cirrhosis with recurrent hepatocellular carcinoma: a case report and review of the literature. *Int Arch Allergy Immunol* 2013;161:91–6.
- 7 Oh J, McGarry D, Peppers B, *et al*. Selective IgM deficiency associated with adult-onset Still disease. *Ann Allergy Asthma Immunol* 2018;120:444–6.
- 8 Krishnaswamy G. Selective IgM deficiency UpToDate. 2017.

- 9 Louis AG, Gupta S. Primary selective IgM deficiency: an ignored immunodeficiency. *Clin Rev Allergy Immunol* 2014;46:104–11.
- 10 Hassanein HA, Elbadry MI. Selective immunoglobulin M deficiency in an adult with miliary tuberculosis: A clinically interesting coexistence. A case report and review of the literature. *Int J Mycobacteriol* 2016;5:106–10.
- 11 Gharib A, Louis AG, Agrawal S, *et al.* Syndrome of selective IgM deficiency with severe T cell deficiency associated with disseminated cutaneous mycobacterium avium intracellulaire infection. *Am J Clin Exp Immunol* 2015;4:15–27.
- 12 Phuphuakrat A, Ngamjanyaporn P, Nantiruj K, *et al.* Selective IgM deficiency in an adult presenting with Streptococcus pneumoniae septic arthritis. *J Microbiol Immunol Infect* 2016;49:150–3.
- 13 Belgemen T, Suskan E, Dogu F, *et al.* Selective immunoglobulin M deficiency presenting with recurrent impetigo: a case report and review of the literature. *Int Arch Allergy Immunol* 2009;149:283–8.
- 14 Makay B, Unsal E, Anal O, *et al.* Chronic recurrent multifocal osteomyelitis in a patient with selective immunoglobulin M deficiency. *Rheumatol Int* 2009;29:811–5.
- 15 Kiratli HK, Akar Y. Multiple recurrent hordeola associated with selective IgM deficiency. *J Aapos* 2001;5:60–1.
- 16 Cassidy JT, Nordby GL. Human serum immunoglobulin concentrations: prevalence of immunoglobulin deficiencies. *J Allergy Clin Immunol* 1975;55:35–48.
- 17 Goldstein MF, Goldstein AL, Dunsky EH, *et al.* Selective IgM immunodeficiency: retrospective analysis of 36 adult patients with review of the literature. *Ann Allergy Asthma Immunol* 2006;97:717–30.
- 18 Entezari N, Adab Z, Zeydi M, *et al.* The prevalence of Selective Immunoglobulin M Deficiency (SIgMD) in Iranian volunteer blood donors. *Hum Immunol* 2016;77:7–11.
- 19 Kahn MF, Appelboom T, Sharp S. *et al* In: Kahn MF, Peltier AP, Mayer O, Piette JC, . eds. *Les maladies systemiques*. 3rd edn. Paris: Flammarion, 1991:545–56.
- 20 Louis AG, Agrawal S, Gupta S. Analysis of subsets of B cells, Breg, CD4Treg and CD8Treg cells in adult patients with primary selective IgM deficiency. *Am J Clin Exp Immunol* 2016;5:21–32.
- 21 Matsushita S, Inoue T, Okubo H. A case of selective IgM deficiency: isotype-specific suppressor T lymphocytes. *Jpn J Med* 1984;23:149–51.
- 22 Nguyen TT, Elsner RA, Baumgarth N. Natural IgM prevents autoimmunity by enforcing B cell central tolerance induction. *J Immunol* 2015;194:1489–502.

Copyright 2018 BMJ Publishing Group. All rights reserved. For permission to reuse any of this content visit <https://www.bmj.com/company/products-services/rights-and-licensing/permissions/>  
 BMJ Case Report Fellows may re-use this article for personal use and teaching without any further permission.

Become a Fellow of BMJ Case Reports today and you can:

- ▶ Submit as many cases as you like
- ▶ Enjoy fast sympathetic peer review and rapid publication of accepted articles
- ▶ Access all the published articles
- ▶ Re-use any of the published material for personal use and teaching without further permission

For information on Institutional Fellowships contact [consortiasales@bmjgroup.com](mailto:consortiasales@bmjgroup.com)

Visit [casereports.bmj.com](http://casereports.bmj.com) for more articles like this and to become a Fellow