

ORIGINAL INVESTIGATIONS

Gadolinium-Free Cardiac MR Stress T1-Mapping to Distinguish Epicardial From Microvascular Coronary Disease



Alexander Liu, MBBS,^a Rohan S. Wijesurendra, MB, BChir,^a Joanna M. Liu, MBBS,^a Andreas Greiner, PhD,^b Michael Jerosch-Herold, PhD,^c John C. Forfar, MD, PhD,^d Keith M. Channon, MD, PhD,^e Stefan K. Piechnik, DSc, PhD, MScEE,^a Stefan Neubauer, MD,^a Rajesh K. Kharbani, MD, PhD,^e Vanessa M. Ferreira, MD, DPhil^a

ABSTRACT

BACKGROUND Novel cardiac magnetic resonance (CMR) stress T1 mapping can detect ischemia and myocardial blood volume changes without contrast agents and may be a more comprehensive ischemia biomarker than myocardial blood flow.

OBJECTIVES This study describes the performance of the first prospective validation of stress T1 mapping against invasive coronary measurements for detecting obstructive epicardial coronary artery disease (CAD), defined by fractional flow reserve (FFR <0.8), and coronary microvascular dysfunction, defined by FFR ≥0.8 and the index of microcirculatory resistance (IMR ≥25 U), compared with first-pass perfusion imaging.

METHODS Ninety subjects (60 patients with CAD; 30 healthy control subjects) underwent CMR (1.5- and 3-T) to assess left ventricular function (adenosine stress/rest T1 mapping and perfusion), and infarction (late gadolinium enhancement). FFR and IMR were assessed ≤7 days post-CMR. Stress and rest images were analyzed blinded to other information.

RESULTS Normal myocardial T1 reactivity ($\Delta T1$) was $6.2 \pm 0.4\%$ (1.5-T) and $6.2 \pm 1.3\%$ (3-T). Ischemic viable myocardium downstream of obstructive CAD showed near-abolished T1 reactivity ($\Delta T1 = 0.7 \pm 0.7\%$). Myocardium downstream of nonobstructive coronary arteries with microvascular dysfunction showed less-blunted T1 reactivity ($\Delta T1 = 3.0 \pm 0.9\%$). Stress T1 mapping significantly outperformed gadolinium-based first-pass perfusion, including late quantification of myocardial blood flow, for detecting obstructive CAD (area under the receiver-operating characteristic curve: 0.97 ± 0.02 vs. 0.91 ± 0.03 , respectively; $p < 0.001$). A $\Delta T1$ of 1.5% accurately detected obstructive CAD (sensitivity: 93%; specificity: 95%; $p < 0.001$), whereas a less-blunted $\Delta T1$ of 4.0% accurately detected microvascular dysfunction (area under the receiver-operating characteristic curve: 0.95 ± 0.03 ; sensitivity: 94%; specificity: 94%; $p < 0.001$).

CONCLUSIONS CMR stress T1 mapping accurately detected and differentiated between obstructive epicardial CAD and microvascular dysfunction, without contrast agents or radiation. (J Am Coll Cardiol 2018;71:957-68)

© 2018 The Authors. Published by Elsevier on behalf of the American College of Cardiology Foundation. This is an open access article under the CC BY license (<http://creativecommons.org/licenses/by/4.0/>).



Listen to this manuscript's
audio summary by
JACC Editor-in-Chief
Dr. Valentin Fuster.



From the ^aOxford Centre for Clinical Magnetic Resonance Research, Division of Cardiovascular Medicine, Radcliffe Department of Medicine, University of Oxford, Oxford, United Kingdom; ^bSiemens Healthcare GmbH, Erlangen, Germany; ^cBrigham and Women's Hospital, Radiology, Cardiovascular Imaging, Boston, Massachusetts; ^dOxford Heart Centre, John Radcliffe Hospital, Oxford, United Kingdom; and the ^eDivision of Cardiovascular Medicine, Radcliffe Department of Medicine, University of Oxford, Oxford, United Kingdom. This study and Dr. Liu were funded by a British Heart Foundation Clinical Research Training Fellowship grant (FS/15/11/31233). Drs. Ferreira, Piechnik, Channon, and Kharbani had received support from the National

ABBREVIATIONS AND ACRONYMS

AUC = area under the receiver-operating characteristic curve
CAD = coronary artery disease
CI = confidence interval
CMD = coronary microvascular dysfunction
CMR = cardiac magnetic resonance
GBCA = gadolinium-based contrast agents
FFR = fractional flow reserve
IMR = index of microcirculatory resistance
LGE = late gadolinium enhancement
ROC = receiver-operating characteristic

In patients with angina, accurate diagnosis of myocardial ischemia is important for guiding clinical management (1). Invasive methods, such as fractional flow reserve (FFR) and the index of microcirculatory resistance (IMR), can assess the severity of epicardial coronary artery disease (CAD) and coronary microvascular dysfunction (CMD), respectively (2,3), and are commonly evaluated during invasive angiography.

A novel cardiac magnetic resonance (CMR) technique, known as T1 mapping, has shown considerable promise for the noninvasive assessment of ischemia when performed during vasodilatory stress (4,5). In magnetic resonance, T1 relaxation time is a magnetic property of tissue that prolongs with increased free water content (6,7). T1 mapping displays the T1 values of imaged tissues

on a pixel-by-pixel basis, enabling quantitative myocardial tissue characterization. Downstream of obstructive CAD, the microcirculation in ischemic myocardium undergoes compensatory vasodilation, which increases the myocardial blood volume (8). This process increases the free water content in the ischemic myocardium, which is detectable by using T1 mapping (4,5).

In a recent proof-of-concept study (4), we showed that adenosine stress and rest T1 mapping can distinguish between normal, ischemic, infarcted, and remote myocardium without the need for gadolinium contrast agents (Figure 1). Normal myocardium in control subjects exhibited normal resting T1, with significant positive T1 reactivity during adenosine vasodilatory stress ($6.2 \pm 0.5\%$). In patients with CAD, infarcted myocardium showed distinctively high resting T1, differentiating it from all other myocardial tissue classes, without significant T1 reactivity ($0.2 \pm 1.5\%$). Ischemic myocardium showed mildly (but significantly) elevated resting T1 compared with normal, without significant T1 reactivity ($0.2 \pm 0.8\%$). Remote (nonischemic/infarcted) myocardium in

patients with CAD, although having normal resting T1, had a blunted T1 reactivity ($3.9 \pm 0.6\%$), possibly due to CMD. Normal, ischemic, infarcted, and remote myocardium have distinctive rest and stress T1 profiles that allow their differentiation from each other.

Based on these observations, we performed the first clinical validation of CMR T1 mapping against invasive coronary measures for detecting the following: 1) obstructive epicardial CAD, defined according to $\text{FFR} < 0.8$; and 2) CMD, defined according to $\text{FFR} \geq 0.8$ and $\text{IMR} \geq 25$ U (10).

METHODS

STUDY PATIENTS. We recruited 60 patients with stable angina and suspected CAD referred for outpatient diagnostic coronary angiography in a tertiary-referral hospital between February 2013 and December 2016. The 60 patients underwent CMR, followed within 7 days by invasive coronary angiography and physiology assessments. Healthy volunteers ($n = 30$) were also recruited to determine normal ranges and interscan and intrascan variability of stress T1 mapping.

Exclusion criteria were unstable angina, New York Heart Association functional class IV heart failure, previous coronary artery bypass graft or valvular replacements, any valvular disease more than trivial in severity, and contraindications to magnetic resonance. The Oxford A Regional Ethics Committee, United Kingdom (Ref: 13/SC/0376), approved the study protocol. All participants provided written informed consent.

CARDIAC MAGNETIC RESONANCE. Patients underwent CMR at 2 commonly used clinical field-strengths: 1.5-T ($n = 30$; Magnetom Avanto; Siemens Healthcare GmbH, Erlangen, Germany) or 3-T ($n = 30$; Magnetom Trio, A Tim System; Siemens Healthcare GmbH) using established techniques as previously published (4). These included cine, adenosine stress and rest perfusion, and late gadolinium enhancement (LGE) imaging (4,11).

Adenosine stress and rest T1 mapping was performed before administration of any gadolinium-based contrast agents (GBCA), as previously

Institute for Health Research Oxford Biomedical Research Centre at The Oxford University Hospitals NHS Foundation Trust. Drs. Wijesurendra, Neubauer, Channon, Piechnik, and Ferreira acknowledge support from the British Heart Foundation Centre of Research Excellence (RE/08/004). Dr. Greiser is an employee of Siemens Healthcare GmbH. Dr. Piechnik has patent authorship rights for U.S. patent 9285446 B2 (systems and methods for Shortened Look Locker Inversion Recovery [Sh-MOLLI] cardiac gated mapping of T1), granted March 15, 2016; all rights transferred to Siemens Medical. All other authors have reported that they have no relationships relevant to the contents of this paper to disclose. Drs. Kharbada and Ferreira contributed equally to this work and are joint senior authors.

Manuscript received August 14, 2017; revised manuscript received November 20, 2017, accepted November 22, 2017.

FIGURE 1 Myocardial T1 at Rest and During Adenosine Stress at 1.5-T



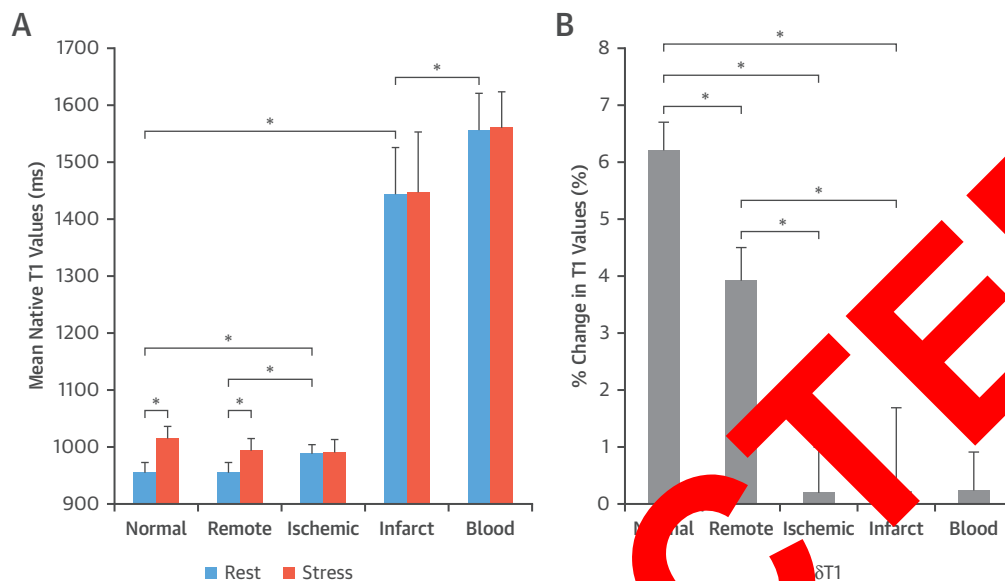

(A) T1 values at rest in normal and remote tissue were similar and significantly lower than in ischemic and infarcted regions. Infarct T1 was the highest of all myocardial tissue but lower than the reference left ventricular blood pool. During adenosine stress, normal and remote myocardial T1 increased significantly from baseline, whereas T1 in ischemic and infarcted regions was relatively unchanged. (B) Relative T1 reactivity ($\delta T1$) in the patient's remote myocardium was significantly blunted compared with normal and was completely abolished in ischemic and infarcted regions. All data indicate mean \pm 1 SD. * $p < 0.05$. Adapted with permission from Liu et al. (4).

described (4,11). Briefly, native T1 maps were acquired first at rest by using the established heart-rate-independent Shortened Modified Look-Locker Inversion recovery T1 mapping technique (6) in short-axis slice positions (basal, mid-ventricular, and apical) (4). Adenosine stress was given (140 to 210 μ g/min, 3 to 6 min, intravenously) before stress T1 maps were acquired in 3 short-axis slices matched to the resting T1 maps. Stress first-pass perfusion imaging was performed immediately after matching slice positions to T1 maps, with an intravenous bolus of GBCA (0.05 mmol/kg; Dotarem; Guerbet, Villepinte, France) followed by a saline flush (15 ml at 6 ml/s). Matching rest perfusion images were acquired >15 min after stress perfusion and adenosine discontinuation. LGE imaging was performed in matching slice positions to cine and perfusion images 8 to 10 min after a top-up bolus of gadolinium (0.1 mmol/kg) (12).

Healthy control subjects underwent CMR at 1.5-T ($n = 20$) or 3-T ($n = 10$) using the same protocol as patients. To assess the interscan variability of stress myocardial T1 responses, 10 healthy volunteers who had CMR at 1.5-T had a repeat CMR >2 years later (mean: 3 ± 1 years) using the same protocol on the same scanner. To assess the intrascan variability

of stress T1, in the repeat CMR scan, all 10 healthy volunteers underwent adenosine stress twice with a 15-min recovery period (Online Appendix).

All subjects (patients and control subjects) exhibited a significant hemodynamic response to adenosine stress (>10 beats/min increase in heart rate and ≥ 1 adenosine-related symptom [e.g., chest tightness]) (13). Furthermore, 60% of subjects also had a significant (>10 mm Hg) drop in systolic blood pressure.

INVASIVE CORONARY PHYSIOLOGY MEASUREMENTS. FFR and IMR were measured as previously described (2,3,10) by expert operators blinded to the research CMR results (Online Appendix). Significant epicardial coronary flow obstruction was defined by FFR <0.8 (3). Coronary microvascular dysfunction was defined by FFR ≥ 0.8 and IMR ≥ 25 U, where U denotes units or millimeter of mercury seconds (10,14).

DATA ANALYSIS. T1 maps were analyzed as previously described (15,16), by an experienced observer (A.L.) blinded to clinical information, invasive coronary data, and other CMR images. In brief, endocardial and epicardial borders were manually placed using dedicated in-house software MC-ROI (SKP in IDL, version 6.1, Exelis Visual Information Solutions, Boulder, Colorado), with care to avoid partial volume

contaminations from surrounding tissues. CMR scans of healthy volunteers were analyzed in random order on a per-subject basis. For CMR scans of patients, T1 maps were segmented according to the American Heart Association's 16-segment model (17), which generated a total of 1,920 myocardial segments (960 at rest and 960 during stress). To ensure maximal accuracy, only segments varying from good to excellent image quality were included, as previously described (15) (Online Appendix). Eight percent of myocardial segments were rejected in this quality control process, consistent with previous studies (15,16), yielding 1,766 segments for final analysis. Separate analysis was also performed with inclusion of the rejected segments to assess the effect of this quality control process on final results.

The mean segmental myocardial $\Delta T1$ values were defined as: $[(\text{stress T1} - \text{rest T1}) / \text{rest T1} \times 100]$, and were allocated to each coronary territory according to the American Heart Association's 16-segment model, accounting for coronary artery dominance, as previously described (4,12,16,17). The segmental $\Delta T1$ values were averaged to derive the mean $\Delta T1$ for each coronary artery territory (17), which were then compared against the FFR and IMR, on a per-vessel basis.

Myocardial perfusion images were assessed by using the 3 available techniques: visually (J.M.W. and A.L.), semi-quantitatively using myocardial perfusion reserve index (J.M.L.), and qualitative indication of myocardial blood flow (J.M.L.). To derive the myocardial perfusion reserve (J.M.L. and A.L.), as previously described (18,19), blinded to clinical information, T1 maps, and invasive coronary data (Online Appendix). Similar to T1 maps, myocardial perfusion images also underwent stringent quality control to ensure image accuracy of the data used for analysis; 7% of segments were rejected due to image artifacts (20), yielding 1,788 segments for final analysis. Left ventricular ejection fraction and LGE were analyzed as previously described (J.M.L.) (4), blinded to clinical information, other CMR images, and invasive coronary data.

STATISTICAL ANALYSIS. Normally distributed data were expressed as mean \pm SD. Paired samples were assessed by using the paired Student's *t*-test, and unpaired samples were assessed by using the unpaired Student's *t*-test. The diagnostic performance of CMR stress $\Delta T1$ for detecting epicardial CAD and microvascular dysfunction was assessed by using receiver-operating characteristic (ROC) curves, reporting sensitivity, specificity, accuracy, positive predictive values, and negative predictive values with 95% confidence intervals (CIs) where appropriate. The area under the ROC curve (AUC) was reported with \pm 1 SE (21). Pairwise comparisons of ROC curves were

performed as previously described by DeLong et al. Categorical data were compared by using the Fisher exact test. Interscan and intrascan variability in healthy control subjects was assessed by using the Bland-Altman method, reporting error with 1 SD. The effect size for distinguishing between significantly obstructive (FFR < 0.8) and nonobstructive (FFR ≥ 0.8) coronary arteries was estimated by using Cohen's *d* (22). Because patients with 2- to 3-vessel CAD contributed >1 FFR and IMR value per-patient to the analysis, the intraclass correlation coefficient was calculated to determine the design effect and need to adjust for clustering, as previously described (23). The intraclass correlation coefficient was low for FFR (0.006; 95% CI: -0.15 to 0.22) and IMR (0.02; 95% CI: -0.15 to 0.20), demonstrating that the intracoronary measurements were not significantly correlated within individual patients. Each FFR and IMR value was treated independently for per-vessel analysis of the relationships with CMR parameters. To further account for clustering, $p < 0.01$ (0.05 / 3, two-tailed) was considered statistically significant (MedCalc version 12.7.8, MedCalc Software, Ostend, Belgium).

RESULTS

SUBJECT CHARACTERISTICS. Subject characteristics are summarized in Tables 1 and 2. During coronary angiography, 40% of patients had single-vessel angiographic disease ($\geq 50\%$ stenosis according to visual assessment), 22% of patients had 2-vessel disease, 8% had 3-vessel disease, and 30% had no significant angiographic disease ($< 50\%$ stenosis by visual assessment). FFR and IMR were assessed in 138 coronary arteries; the remaining 42 coronary arteries could not be assessed due to chronic total occlusions ($n = 14$) or operator discretion ($n = 28$ [angiographically nonobstructive vessels that were too tortuous, with slow flow, or were angiographically complex]).

MYOCARDIAL STRESS T1: NORMAL VALUES AND REPRODUCIBILITY. Healthy control subjects had normal resting T1, with normal T1 reactivity ($\Delta T1$): $6.2 \pm 0.4\%$ (1.5-T) and $6.2 \pm 1.3\%$ (3-T) (Tables 3 and 4); T1 reactivity ($\Delta T1$) was not significantly different between 1.5-T and 3-T. These findings are consistent with previously reported values (4,24). Stress T1 mapping was highly reproducible, with low interscan ($0.18 \pm 0.36\%$) and intrascan ($0.05 \pm 0.36\%$) errors (Bland-Altman plots, Online Figure 1).

STRESS T1 OF INFARCTED MYOCARDIUM. In patients, myocardial infarct scars ($> 25\%$ transmural extent on LGE images) were present downstream of 9% (13 of 138) of coronary arteries (FFR: 0.8 ± 0.2). Infarcted segments had significantly elevated resting

T1 values, with abolished stress myocardial T1 reactivity ($\Delta T1$: $0.7 \pm 0.7\%$) (Tables 3 and 4), similar to previous reports (4,25). The remaining 91% (125 of 138) of coronary arteries had no downstream myocardial infarction.

MYOCARDIAL STRESS T1 CLEARLY DISTINGUISHED BETWEEN OBSTRUCTIVE AND NONOBSTRUCTIVE CORONARY TERRITORIES. Of the 125 viable coronary artery territories, 41 were downstream of obstructive (FFR <0.8) epicardial CAD, and 84 were downstream of nonobstructive (FFR ≥0.8) coronary arteries (3). On gadolinium first-pass perfusion CMR, myocardium downstream of obstructive CAD had significantly lower myocardial perfusion reserve compared with downstream of nonobstructive vessels (myocardial perfusion reserve: 1.4 ± 0.4 vs. 2.3 ± 0.6 ; $p < 0.001$) (23). On gadolinium-free CMR stress T1 mapping, myocardium downstream of obstructive CAD had significantly lower $\Delta T1$ compared with downstream of nonobstructive vessels ($\Delta T1$: $0.7 \pm 0.7\%$ vs. $4.1 \pm 1.3\%$, respectively; $p < 0.001$), independent of magnetic field-strengths between 1.5- and 3-T. Tables 3 and 4 present breakdowns of CMR stress T1 and first-pass perfusion values according to FFR, IMR, and magnet field strength. There was a moderate correlation between percent stenosis severity and stress myocardial $\Delta T1$ ($\rho = -0.46$; $p < 0.001$) (Online Figure 3).

The effect size for distinguishing between myocardium downstream of obstructive (FFR <0.8) CAD and nonobstructive (FFR ≥0.8) coronary arteries using CMR stress T1 mapping (Cohen's d 3.3) was almost twice as large as for stress perfusion CMR (Cohen's d 1.7). Figure 4 presents representative native T1 maps of a patient with CAD.

CMR STRESS $\Delta T1$ HAD EXCELLENT DIAGNOSTIC PERFORMANCE. A $\Delta T1$ cutoff of 1.5% clearly distinguished between myocardium downstream of obstructive (FFR <0.8) and nonobstructive (FFR ≥0.8) coronary arteries (Figure 3). The blunted myocardial $\Delta T1$ threshold of 1.5% showed excellent diagnostic performance for detecting functionally obstructive (FFR <0.8) epicardial CAD on ROC analysis (AUC: 0.97 ± 0.02 ; $p < 0.001$) (Figure 4), with a sensitivity of 93% (95% CI: 80% to 99%), specificity of 95% (95% CI: 88% to 99%), accuracy of 95% (95% CI: 85% to 99%), positive predictive value of 91% (95% CI: 77% to 97%), and negative predictive value of 96% (95% CI: 90% to 99%). After re-analysis with inclusion of rejected T1 map segments due to artifacts, the AUC remained the same: 0.97 ± 0.02 ($p < 0.001$).

CMR stress $\Delta T1$ (AUC: 0.97 ± 0.02 ; $p < 0.001$) significantly outperformed stress gadolinium-based perfusion by visual (AUC: 0.85 ± 0.04 ; $p < 0.001$),

TABLE 1 Subject Characteristics

	Patients (n = 60)	Control Subjects (n = 30)	p Value
Age, yrs	66 ± 10	51 ± 15	0.07
Male	42 (70)	21 (70)	0.91
Risk factors			
Hypertension	29 (48)	0 (0)	-
Diabetes mellitus	16 (27)	0 (0)	-
Hypercholesterolemia	21 (35)	0 (0)	-
Family history of ischemic heart disease	21 (35)	0 (0)	-
Ex-smoker	15 (25)	0 (0)	-
Medication			
Aspirin	40 (83)	0 (0)	-
ACE inhibitors/ARBs	14 (23)	0 (0)	-
Beta-blocker	9 (15)	0 (0)	-
Calcium-channel blocker	25 (42)	0 (0)	-
Clopidogrel	12 (20)	0 (0)	-
Nicorandil	8 (13)	0 (0)	-
Nitrate	4 (7)	0 (0)	-
Statin	46 (77)	0 (0)	-
Coronary angiography			
1-vessel CAD ≥50% stenosis	24 (40)	-	-
2-vessel CAD	13 (22)	-	-
3-vessel CAD	5 (8)	-	-
1-vessel NOCAD (no stenosis)	18 (30)	-	-
Stress T1 and FFR and IMR measurements			
No. of territories of 180 available	138 (77)	-	-
Vessels with downstream myocardial infarction	13 (9)	-	-
Vessels with no downstream myocardial infarction	125 (91)	-	-
FFR <0.8 and IMR ≥25 U	25 (20)	-	-
FFR <0.8 and IMR <25 U	16 (13)	-	-
FFR ≥0.8 and IMR ≥25 U	35 (28)	-	-
FFR ≥0.8 and IMR <25 U	49 (39)	-	-

Values are mean ± SD or n (%).

ACE = angiotensin-converting enzyme; ARB = angiotensin receptor blocker; CAD = coronary artery disease; FFR = fractional flow reserve; IMR = index of microcirculatory resistance; NOCAD = nonobstructive coronary artery disease.

TABLE 2 Cardiac Magnetic Resonance Data in Patients and Control Subjects

	Patients (n = 60)	Control Subjects (n = 30)	p Value
Age, yrs	66 ± 10	51 ± 15	0.07
Male	42 (70)	21 (70)	0.91
Cardiac magnetic resonance data			
Resting heart rate, beats/min	66 ± 9	66 ± 14	0.70
Stress heart rate, beats/min	91 ± 12	96 ± 13	0.51
Resting systolic blood pressure, mm Hg	142 ± 21	134 ± 16	0.13
Stress systolic blood pressure, mm Hg	131 ± 18	128 ± 18	0.45
Left ventricular ejection fraction, %	62 ± 11	66 ± 5	0.11
Late gadolinium enhancement	13	-	-
25%-50% transmural extent	5	-	-
>50% transmural extent	8	-	-

Values are mean ± SD, n (%), or n.

TABLE 3 Myocardial T1 Values in Healthy Control Subjects and Patients With CAD at 1.5-T

	Control Subjects (n = 20)		Patients With CAD (n = 30)			p Value
	Normal Myocardium	Obstructive CAD (FFR <0.8)	CMD (FFR ≥0.8, IMR ≥25 U)	No Significant CAD (FFR ≥0.8, IMR <25 U)	Myocardial Infarction	
No. of vessels and patients	–	23 vessels in 18/30 patients	18 vessels in 13/30 patients	22 vessels in 15/30 patients	6 vessels in 6 patients	–
Resting T1, ms	957 ± 22	977 ± 16*	945 ± 21†	947 ± 18†	1,024 ± 28*‡§	<0.001
Stress T1, ms	1,015 ± 23	985 ± 16*	972 ± 21*	995 ± 18*‡	1,028 ± 28*‡§	<0.001
ΔT1, %	6.2 ± 0.4	0.8 ± 0.8*	2.9 ± 0.8*†	5.1 ± 0.7†‡	0.9 ± 0.7*‡§	<0.001
Resting MBF	1.1 ± 0.2	1.1 ± 0.3	1.0 ± 0.2	1.1 ± 0.2	1.2 ± 0.3	0.54
Stress MBF	3.0 ± 0.5	1.6 ± 0.5*	1.6 ± 0.6*	2.4 ± 0.5*†‡	1.0 ± 0.4*‡§	<0.001
MPR	2.8 ± 0.5	1.5 ± 0.6*	1.6 ± 0.6*	2.0 ± 0.6*†‡	1.0 ± 0.2*†‡§	<0.001
MPRI	2.0 ± 0.3	1.3 ± 0.5*	1.3 ± 0.5*	1.4 ± 0.4*†‡	1.0 ± 0.2*†‡§	<0.001

Values are mean ± SD. ΔT1 is (stress T1 – resting T1) ÷ resting T1 × 100. All T1 and ΔT1 values are mean ± 1 SD. All statistical analyses were performed by using an analysis of variance with Bonferroni post hoc corrections. *p < 0.01 compared with normal control subjects. †p < 0.01 compared with ischemic myocardium downstream obstructive CAD (FFR <0.8). ‡p < 0.01 compared with CMD (FFR ≥0.8; IMR ≥25 U). §p < 0.01 compared with no significant CAD (FFR ≥0.8; IMR <25 U).
CMD = coronary microvascular dysfunction; MBF = myocardial blood flow; MPR = myocardial perfusion reserve (stress MBF ÷ rest MBF); MPRI = myocardial perfusion reserve index; other abbreviations as in Table 1.

semi-quantitative (AUC: 0.87 ± 0.04; p < 0.001), and quantitative (AUC: 0.91 ± 0.03; p < 0.001) analyses for detecting obstructive (FFR <0.8) epicardial CAD (all p < 0.01) (Figure 4). The diagnostic performance of gadolinium-based perfusion imaging was similar among the 3 methods of analysis (all p > 0.8). Re-analysis with inclusion of selected pericardial segments (7%) did not significantly alter the diagnostic performance of visual (AUC: 0.85 ± 0.04; p < 0.001), semi-quantitative (AUC: 0.86 ± 0.04; p < 0.001), and quantitative (AUC: 0.90 ± 0.03; p < 0.001) analyses for detecting obstructive epicardial CAD (all p > 0.8).

CMR STRESS ΔT1 CAN DETECT CAD. Downstream of obstructive (FFR <0.8) CAD, myocardium with IMR ≥25 U (10) had similar stress ΔT1 compared with myocardium with IMR <25 U (0.8 ± 0.6% vs. 0.7 ± 0.6%; p = 0.97), suggesting that the reduced coronary

vasodilatory reserve in this setting is predominantly driven by epicardial coronary flow limitation.

In contrast, downstream of nonobstructive (FFR ≥0.8) coronary arteries, myocardium with IMR ≥25 U demonstrated an impaired ΔT1 compared with myocardium with IMR <25 U (3.0 ± 0.9% vs. 5.0 ± 0.9%; p < 0.001). Importantly, this impaired myocardial ΔT1 of CMD (FFR ≥0.8 and IMR ≥25 U) was still significantly higher than the abolished myocardial ΔT1 downstream of obstructive epicardial CAD (3.0 ± 0.9% vs. 0.7 ± 0.7%; p < 0.001), which enabled distinction between these 2 pathological entities.

Downstream of nonobstructive (FFR ≥0.8) coronary arteries with IMR <25 U, the myocardial ΔT1 was similar to normal control subjects (5.0 ± 0.9% vs. 6.2 ± 0.8%; p = 0.17), suggesting the absence of significant epicardial or microvascular CAD. Characteristic

TABLE 4 Myocardial T1 Values in Healthy Control Subjects and Patients With CAD at 3-T

	Control Subjects (n = 10)		Patients With CAD (n = 30)			p Value
	Normal Myocardium	Obstructive CAD (FFR <0.8)	CMD (FFR ≥0.8, IMR ≥25 U)	No Significant CAD (FFR ≥0.8, IMR <25 U)	Myocardial Infarction	
No. of vessels and patients	–	18 vessels in 16/30 patients	17 vessels in 11/30 patients	27 vessels in 18/30 patients	7 vessels in 7/30 patients	–
Resting T1, ms	1,196 ± 23	1,239 ± 30*	1,206 ± 30†	1,205 ± 27†	1,312 ± 37*†‡§	<0.001
Stress T1, ms	1,263 ± 32	1,247 ± 32*	1,243 ± 31*	1,265 ± 29†‡	1,319 ± 40*†‡§	<0.001
ΔT1, %	6.2 ± 1.3	0.7 ± 0.5*	3.1 ± 1.1*†	5.0 ± 1.0†‡	0.5 ± 0.3*†§	<0.001
Resting MBF	1.1 ± 0.2	1.1 ± 0.4	1.0 ± 0.2	1.0 ± 0.3	1.1 ± 0.3	0.61
Stress MBF	3.0 ± 0.3	1.5 ± 0.5*	1.8 ± 0.7*	2.6 ± 0.7*†‡	1.1 ± 0.4*†‡§	<0.001
MPR	2.8 ± 0.4	1.4 ± 0.5*	1.8 ± 0.7*	2.6 ± 0.7*†‡	1.0 ± 0.3*†‡§	<0.001
MPRI	2.0 ± 0.3	1.2 ± 0.3*	1.2 ± 0.2*	1.8 ± 0.5*†‡	1.0 ± 0.3*†‡§	<0.001

Values are mean ± SD. ΔT1 is (stress T1 – resting T1) ÷ resting T1 × 100. All T1 and ΔT1 values are mean ± 1 SD. All statistical analyses were performed by using an analysis of variance with Bonferroni post hoc corrections. *p < 0.01 compared with normal control subjects. †p < 0.01 compared with ischemic myocardium downstream of obstructive CAD (FFR <0.8). ‡p < 0.01 compared with CMD (FFR ≥0.8; IMR ≥25 U). §p < 0.01 compared with no significant CAD (FFR ≥0.8; IMR <25 U).
Abbreviations as in Tables 1 and 3.

FIGURE 2 Noninvasive Assessment of Myocardial Ischemia Using Gadolinium-Free CMR Stress T1 Mapping



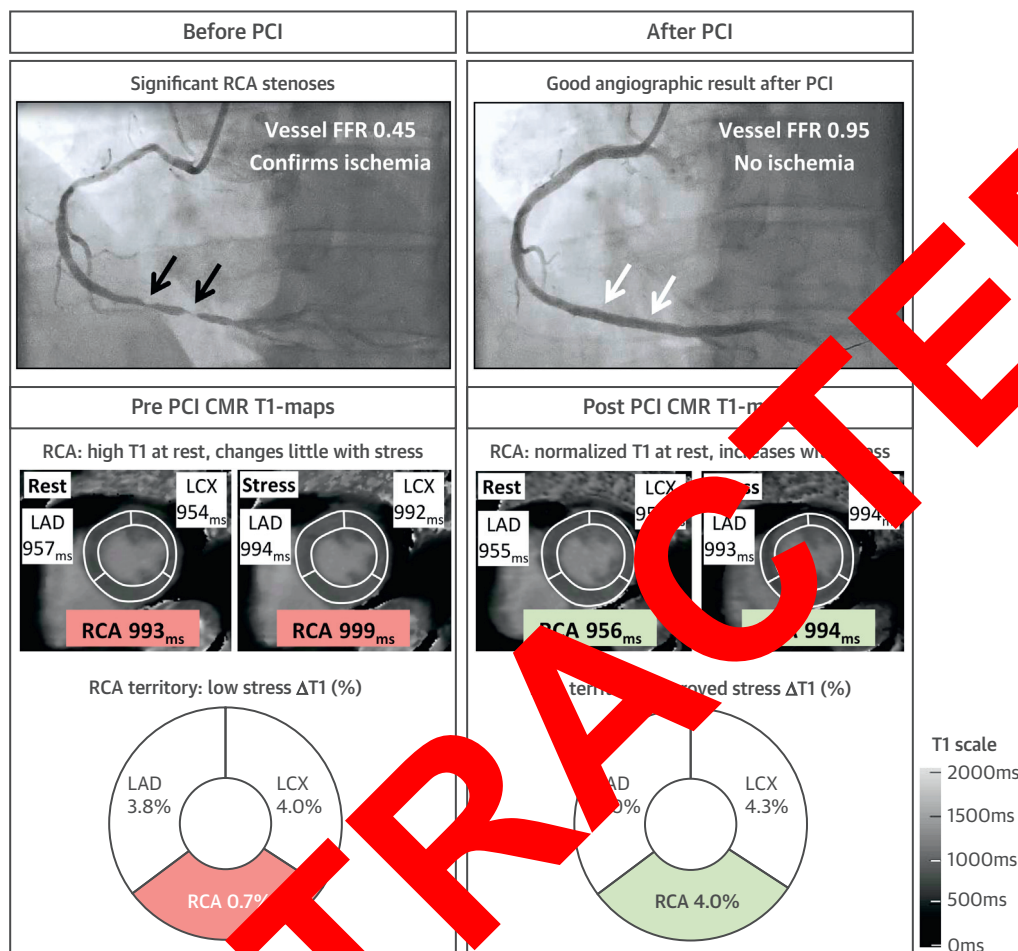

A 69-year-old male patient presented with angina for 6 months. On angiography, he had 2 significant right coronary artery (RCA) stenoses (black arrows), with a combined vessel fractional flow reserve (FFR) of 0.45, indicating coronary ischemia. The 1.5-T cardiac magnetic resonance (CMR) before angiography showed an elevated resting T1 and reduced stress T1 response in the RCA territory ($T1_{rest}$ 993 ms to $T1_{stress}$ 999 ms; $\Delta T1 = 0.7\%$). Percutaneous coronary intervention (PCI) relieved the stenoses with good angiographic result (white arrows) and normalized vessel FFR to 0.95. This finding was accompanied by significant improvements in the rest and stress T1 responses ($T1_{rest}$ 956 ms to $T1_{stress}$ 994 ms; $\Delta T1 = 4.0\%$).

pattern. Rest and stress T1 values are shown in Tables 3 and 4.

Downstream of nonobstructive (FFR ≥ 0.8) coronary arteries, a $\Delta T1$ threshold of 4.0% accurately detected coronary microvascular dysfunction (IMR ≥ 25 U) on ROC analysis (AUC: 0.95 ± 0.03 ; $p < 0.001$), with a sensitivity of 94% (95% CI: 81% to 99%), specificity of 94% (95% CI: 83% to 99%), accuracy of 94% (95% CI: 80% to 99%), positive predictive value of 92% (95% CI: 77% to 98%), and negative predictive value of 96% (95% CI: 86% to 100%). Furthermore, this $\Delta T1$ threshold of 4.0% had similarly high diagnostic performance for detecting CMD in patients with all 3 nonobstructive vessels

(18 patients, 50% male; AUC: 0.94 ± 0.03 ; $p < 0.001$) compared with patients who also have significant 1 or 2 obstructive epicardial CAD (30 patients, 70% male; AUC: 0.96 ± 0.03 ; $p < 0.001$). The diagnostic performance of stress T1 mapping and perfusion CMR to distinguish between obstructive epicardial CAD (FFR < 0.8) and CMD (FFR ≥ 0.8 and IMR ≥ 25 U) are shown in Online Figure 3.

DISCUSSION

This study is the first to report the excellent diagnostic performance of CMR stress T1 mapping for detecting obstructive epicardial CAD, as defined by



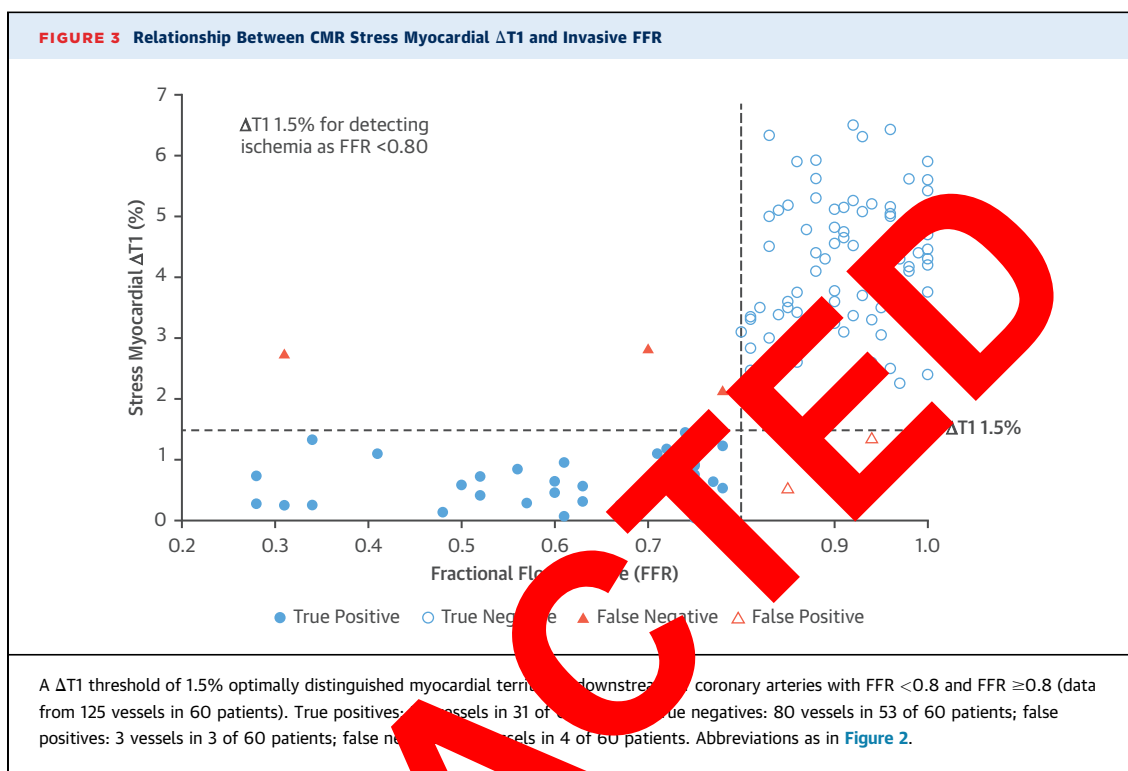

the clinical invasive reference standard (FFR <0.8) method. Stress T1 mapping significantly outperformed the current FFR standard for detecting obstructive CAD with stress gadolinium-based first-pass perfusion imaging, whether using visual, semi-quantitative, or quantitative analysis. Furthermore, stress T1 mapping accurately detected coronary microvascular dysfunction defined invasively by a high IMR value (≥ 25 U) downstream of non-obstructive (FFR \geq 0.8) coronary arteries. This new non-invasive CMR biomarker offers the unique potential to detect and differentiate between epicardial obstructive CAD and coronary microvascular dysfunction (Central Illustration), with excellent interscan and intrascan reproducibility.

CMR STRESS T1 MAPPING: ACCURATE ASSESSMENT OF OBSTRUCTIVE EPICARDIAL CAD. CMR is well established in clinical guidelines as a multiparametric imaging modality for assessing patients with angina (1). In this study, CMR stress T1 mapping significantly outperformed stress perfusion imaging for detecting obstructive epicardial CAD. This finding indicates that the assessment of myocardial blood volume by stress T1 mapping may be a superior surrogate of ischemia than the assessment of myocardial blood flow by perfusion imaging. Myocardial blood volume is a sensitive marker of vasodilatory reserve

downstream of obstructive CAD (8,9,26-28). Studies using contrast-enhanced echocardiography and CMR to estimate myocardial blood volume have shown that it is also related to alterations in myocardial oxygen consumption downstream of obstructive CAD (26,29,30). Furthermore, blood-oxygen-level-dependent imaging was recently used to assess myocardial oxygenation as a more direct marker of ischemia (31,32). In addition to myocardial blood volume changes, the stress Shortened Modified Look-Locker Inversion recovery-T1 responses are likely to be enhanced by sensitivity to the underlying blood-oxygen-level-dependent effect (5) and possible arterial spin labeling effects (33). Therefore, stress T1 mapping reflects a wide range of effects related to vascular reactivity, with high diagnostic value for detecting significant CAD.

Downstream of obstructive CAD, significant microcirculatory vasodilation occurs, which maintains adequate myocardial perfusion with little change in resting myocardial blood flow (34). However, this compensatory vasodilation downstream of significant CAD causes an expansion of the myocardial intravascular space and an increase in myocardial blood volume (8,9,30). Hence, although myocardial blood flow at rest, as assessed quantitatively according to perfusion CMR, was similar downstream of obstructive and nonobstructive coronary arteries,

there was a significant observed difference in resting myocardial T1. These likely different mechanisms for ischemia detection between CMR stress T1 mapping and stress perfusion could contribute to the differences in diagnostic performances in this study.

As a novel diagnostic method, the stress myocardial ΔT_1 values are characterized by tight reference ranges, with extremely low interscan and intrascan variability. Consequently, stress T1 mapping commanded a higher effect size than stress perfusion for differentiating between obstructive and nonobstructive CAD, despite an apparently modest range of change between 0% and approximately 6%. The results of this study set the stage for testing the wider diagnostic value of stress T1 mapping in a larger, multicenter study comprising an unselected patient population.

CMR STRESS T1 MAPPING: ISCHEMIA TESTING WITHOUT CONTRAST AGENTS. Another advantage of CMR stress T1 mapping over stress perfusion imaging is the complete avoidance of GBCA administration. This approach circumvents any potential safety concerns regarding GBCA-related nephrogenic systemic fibrosis in patients with advanced renal failure (35), GBCA accumulation in the brain with repeat CMR scans (36), or allergic reactions to GBCA (37). Stress T1 mapping can potentially open the door for patients with advanced renal failure to benefit from accurate CMR-based ischemia assessment. This topic is an area of active research.

CMR STRESS T1 MAPPING: ACCURATE ASSESSMENT OF CMD. More than one-half of patients with angina have nonobstructive coronary arteries on invasive angiography (38). Although these patients with “microvascular angina” are often reassured as having no significant CAD and treated empirically with antianginal medication, they experience reduced quality of life and adverse long-term prognosis (39). Therefore, a noninvasive test that accurately detect CMD can improve clinical risk stratification and guide targeted treatment in patients with microvascular angina.

Stress T1 mapping may represent a breakthrough in this respect due to the ability to noninvasively diagnose and differentiate between epicardial CAD and CMD. Myocardial territories downstream of obstructive epicardial (FFR <0.8) CAD had elevated resting T1, which augmented minimally with adenosine stress, leading to a near-zero stress T1 response. In contrast, myocardial territories downstream of non-obstructive coronary arteries had normal resting T1, and the presence of CMD (FFR ≥0.8 and IMR ≥25 U) is associated with a blunted and detectable stress T1 response compared with normal. Importantly, this blunted stress T1 reactivity in myocardium with CMD

FIGURE 4 Diagnostic Performance of CMR Stress T1 Mapping (ΔT_1) and Gadolinium Contrast-Enhanced Stress Perfusion for Detecting Obstructive CAD



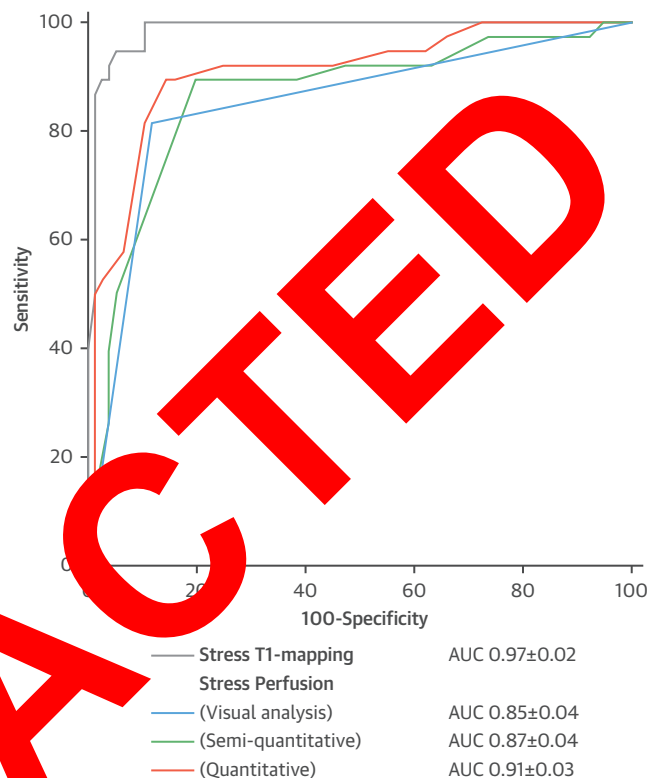

True positive: myocardial segments downstream of obstructive coronary arteries (FFR <0.8); true negative: myocardial segments downstream of nonobstructive coronary arteries (FFR ≥0.8). Area under the curve (AUC), all $p < 0.001$. Stress T1 mapping (AUC: 0.97 ± 0.02 ; $p < 0.001$) had significantly higher diagnostic performance than stress perfusion CMR by visual (AUC: 0.85 ± 0.04 ; $p < 0.001$), semi-quantitative (AUC: 0.87 ± 0.04 ; $p < 0.001$) and quantitative (AUC: 0.91 ± 0.03 ; $p < 0.001$) analyses for detecting obstructive FFR <0.8 epicardial coronary artery disease (CAD) (all comparisons $p < 0.01$). The different methods of perfusion CMR analysis did not differ significantly in diagnostic performance for detecting significant CAD (all $p > 0.22$). Data are based on 125 coronary artery territories in 60 patients. AUC = area under the receiver-operating characteristic curve; other abbreviations as in Figure 2.

was less severe compared with myocardium downstream of obstructive epicardial CAD, which allows noninvasive differentiation between these 2 pathological conditions (Table 3). The distinctive diagnostic thresholds for obstructive epicardial CAD ($\Delta T_1 < 1.5\%$), CMD ($\Delta T_1 1.5\%$ to 4.0%), and normal ($\Delta T_1 > 4.0\%$) (Central Illustration) deserves further validation in a larger study with an unselected patient population.

STUDY LIMITATIONS AND FUTURE DIRECTIONS. This study examined the diagnostic performance of CMR stress T1 mapping for the detection of ischemia in native coronary arteries. The utility of stress T1 mapping for the detection of ischemia in more

CENTRAL ILLUSTRATION CMR Stress T1 Mapping for the Assessment of Epicardial and Microvascular CAD

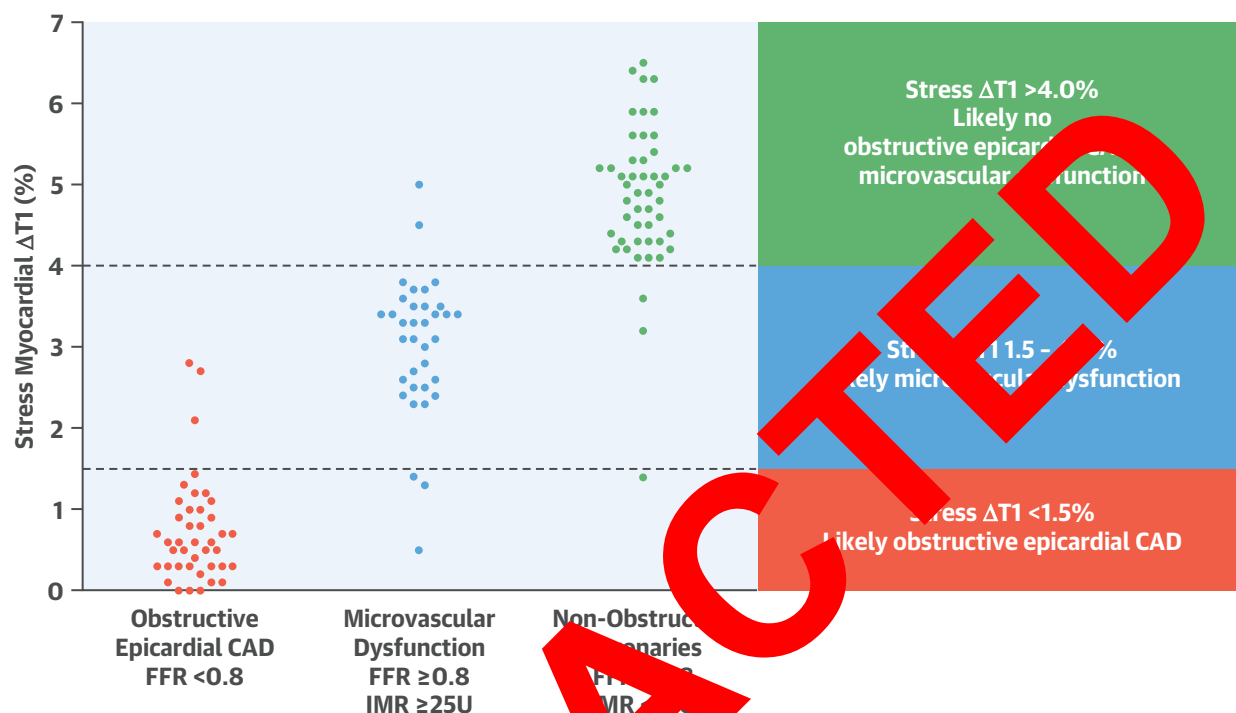

Liu, A. et al. *J Am Coll Cardiol.* 2018;71(9):957–68.

Assessment of epicardial coronary artery disease (CAD) and microvascular dysfunction using gadolinium-free cardiac magnetic resonance (CMR) stress T1-mapping ($\Delta T1$). Each dot represents a noninfarcted coronary artery territory, total territories in 60 patients. Obstructive epicardial CAD: 41 vessels in 34 of 60 patients; microvascular dysfunction: 35 vessels in 27 of 60 patients; non-obstructive coronaries: 49 vessels in 33 of 60 patients. Significant obstructive epicardial CAD was defined as fractional flow reserve (FFR) < 0.8. Microvascular dysfunction was defined as FFR \geq 0.8 and index of microcirculatory resistance (IMR) \geq 25 U.

complex CAD, such as chronic total occlusion and after coronary artery bypass grafting, requires further investigation. A proportion of T1 map and stress perfusion segments (7% to 8%) was rejected in a stringent quality control process to ensure maximal accuracy in this validation study. Reassuringly, rejection of these segments did not significantly affect the diagnostic performance of either method for detecting obstructive CAD. In this study, which focused on the detection of ischemia, the infarct scars were assessed by using LGE imaging. Although viable ischemic myocardium and infarcted myocardium both showed a near-zero stress T1 response, infarcted myocardium had significantly higher resting T1, which allowed differentiation from noninfarcted tissue without the need for LGE (4). This outcome requires further validation to develop a completely gadolinium-free protocol for assessing patients with CAD. Finally, this study paves the way for a larger multicenter study to determine the wider diagnostic value of stress T1 mapping in an all-comers

population to guide clinical decision-making and predict long-term prognosis.

CONCLUSIONS

CMR stress T1 mapping accurately detected and differentiated between obstructive epicardial CAD and CMD, without contrast agents or radiation.

ACKNOWLEDGMENTS The authors thank Prof. Sarah Darby for her statistical advice on the study design and Ms. Natalie Brechin for her assistance with patient recruitment.

ADDRESS FOR CORRESPONDENCE: Dr. Vanessa M. Ferreira, Oxford Centre for Clinical Magnetic Resonance Research, Division of Cardiovascular Medicine, Radcliffe Department of Medicine, University of Oxford John Radcliffe Hospital, Oxford OX3 9DU, United Kingdom. E-mail: vanessa.ferreira@cardiov.ox.ac.uk.

PERSPECTIVES

COMPETENCY IN PATIENT CARE AND

PROCEDURAL SKILLS: In patients with angina, adenosine stress T1 mapping CMR can accurately distinguish obstructive epicardial CAD from CMD without exposure to radiation or gadolinium-based contrast.

TRANSLATIONAL OUTLOOK: Further research is required to clarify the clinical utility and prognostic value of this test in unselected patient populations.

REFERENCES

- Fihn SD, Blankenship JC, Alexander KP, et al. 2014 ACC/AHA/AATS/PCNA/SCAI/STS focused update of the guideline for the diagnosis and management of patients with stable ischemic heart disease: a report of the American College of Cardiology/American Heart Association Task Force on Practice Guidelines, and the American Association for Thoracic Surgery, Preventive Cardiovascular Nurses Association, Society for Cardiovascular Angiography and Interventions, and Society of Thoracic Surgeons. *J Am Coll Cardiol* 2014;64:1929-49.
- Lee JM, Jung JH, Hwang D, et al. Coronary flow reserve and microcirculatory resistance in patients with intermediate coronary stenosis. *J Am Coll Cardiol* 2016;67:1158-69.
- De Bruyne B, Fearon WF, Pijls NH, et al. Fractional flow reserve-guided PCI for stable coronary artery disease. *N Engl J Med* 2014;371:1208-17.
- Liu A, Wijesurendra RS, Francis JM, et al. Adenosine stress and rest T1 mapping can differentiate between ischemic, infarcted, remote, and normal myocardium without the need for gadolinium contrast agents. *J Am Coll Cardiol Img* 2016;9:27-36.
- Piechnik SK, Neubauer S, Ferreira VM. State-of-the-art review: stress T1 mapping in clinical conditions, pitfalls and emerging clinical applications. *IMAGMA* 2017 Sep 15 [E-pub ahead of print].
- Piechnik SK, Dall'Armellina E, Shalunov A, et al. Shortened adenosine stress T1 mapping for clinical myocardial mapping at 1.5-T with breath-hold. *J Cardiovasc Magn Reson* 2010;12:69.
- Liu JM, Liu A, et al. Measurement of myocardial native T1 in cardiovascular diseases and norm in 1291 subjects. *J Cardiovasc Magnetic Resonance* 2017;19:74.
- Le DE, Jayaweera AR, Wei K, Coggins MP, Lindner JR, Kaul S. Changes in myocardial blood volume over a wide range of coronary driving pressures: role of capillaries beyond the autoregulatory range. *Heart* 2004;90:199-205.
- Lindner JR, Skyba DM, Goodman NC, Jayaweera AR, Kaul S. Changes in myocardial blood volume with graded coronary stenosis. *Am J Physiol* 1997;272:H567-75.
- Lee BK, Lim HS, Fearon WF, et al. Invasive evaluation of patients with angina in the absence of obstructive coronary artery disease. *Circulation* 2015;131:1054-60.
- Liu A, Wijesurendra RS, Ariga R, et al. Splenic T1-mapping: a novel quantitative method for assessing adenosine stress adequacy for cardiac vascular magnetic resonance. *J Cardiovasc Magnetic Resonance* 2017;19:1.
- Ferreira VM, Marcelino M, Piechnik SK, et al. Pheochromocytoma is characterized by diffuse myocardial fibrosis and myocardial dysfunction. *J Am Coll Cardiol* 2016;57:1048-54.
- Kramer CM, Barkhausen J, Bluemel M, Nagel E. Society for Cardiovascular Magnetic Resonance Best Practices Task Force: Standardized Protocols for Standardized cardiovascular magnetic resonance (CMR) protocols: a 2015 update. *J Cardiovasc Magn Reson* 2013;15:91.
- Fearon WF, Balsam LB, Farouque HM, et al. Novel index for assessing the coronary microcirculation. *Circulation* 2003;107:3129-32.
- Ferreira VM, Piechnik SK, Dall'Armellina E, et al. Non-contrast T1-mapping detects acute myocardial edema with high diagnostic accuracy: a comparison to T2-weighted cardiovascular magnetic resonance. *J Cardiovasc Magnetic Resonance* 2012;14:42.
- Ferreira VM, Piechnik SK, Dall'Armellina E, et al. T1 mapping for the diagnosis of acute myocarditis using CMR: comparison to T2-weighted and late gadolinium enhanced imaging. *J Am Coll Cardiol Img* 2013;6:1048-58.
- Cerqueira MD, Weissman NJ, Dilsizian V, et al. Standardized myocardial segmentation and nomenclature for tomographic imaging of the heart. A statement for healthcare professionals from the Cardiac Imaging Committee of the Council on Clinical Cardiology of the American Heart Association. *Circulation* 2002;105:539-42.
- Cheng AS, Pegg TJ, Karamitsos TD, et al. Cardiovascular magnetic resonance perfusion imaging at 3-Tesla for the detection of coronary artery disease: a comparison with 1.5-Tesla. *J Am Coll Cardiol* 2007;49:2440-9.
- Jerosch-Herold M, Swingen C, Seethamraju RT. Myocardial blood flow quantification with MRI by motion-independent deconvolution. *Med Phys* 2002;29:886-97.
- Farrar RF, Gatehouse PD, Durrant JN, et al. First-order cardiovascular magnetic resonance artifacts. *J Clin Invest Magn Reson* 2013;15:41.
- DeLong ER, DeLong DM, Clarke-Pearson DL. Comparing the areas under two or more correlated receiver operating characteristic curves: a nonparametric approach. *Biometrics* 1988;44:837-45.
- Cohen J. *Statistical Power Analysis for the Behavioral Sciences* (2nd Edition). Hillsdale, NJ: Lawrence Erlbaum Associates, 1988.
- Lockie T, Ishida M, Perera D, et al. High-resolution magnetic resonance myocardial perfusion imaging at 3.0-Tesla to detect hemodynamically significant coronary stenoses as determined by fractional flow reserve. *J Am Coll Cardiol* 2011;57:70-5.
- Mahmod M, Piechnik SK, Levelt E, et al. Adenosine stress native T1 mapping in severe aortic stenosis: evidence for a role of the intravascular compartment on myocardial T1 values. *J Cardiovasc Magnetic Resonance* 2014;16:92.
- Kuijpers D, Prakken NH, Vliegenthart R, et al. Caffeine intake inverts the effect of adenosine on myocardial perfusion during stress as measured by T1 mapping. *Int J Cardiovasc Imaging* 2016;32:1545-53.
- McCommis KS, Goldstein TA, Abendschein DR, et al. Roles of myocardial blood volume and flow in coronary artery disease: an experimental MRI study at rest and during hyperemia. *Eur Radiol* 2010;20:2005-12.
- McCommis KS, Goldstein TA, Zhang H, Misselwitz B, Gropler RJ, Zheng J. Quantification of myocardial blood volume during dipyridamole and dobutamine stress: a perfusion CMR study. *J Cardiovasc Magnetic Resonance* 2007;9:785-92.
- Moir S, Haluska BA, Jenkins C, McNab D, Marwick TH. Myocardial blood volume and perfusion reserve responses to combined dipyridamole and exercise stress: a quantitative approach to contrast stress echocardiography. *J Am Soc Echocardiogr* 2005;18:1187-93.
- Firschke C, Andrassy P, Linka AZ, Busch R, Martinoff S. Adenosine myocardial contrast echo in intermediate severity coronary stenoses: a prospective two-center study. *Int J Cardiovasc Imaging* 2007;23:311-21.

30. McCommis KS, Zhang H, Goldstein TA, et al. Myocardial blood volume is associated with myocardial oxygen consumption: an experimental study with cardiac magnetic resonance in a canine model. *J Am Coll Cardiol Img* 2009;2:1313–20.
31. Arnold JR, Karamitsos TD, Bhamra-Ariza P, et al. Myocardial oxygenation in coronary artery disease: insights from blood oxygen level-dependent magnetic resonance imaging at 3 Tesla. *J Am Coll Cardiol* 2012;59:1954–64.
32. Friedrich MG, Karamitsos TD. Oxygenation-sensitive cardiovascular magnetic resonance. *J Cardiovasc Magnetic Resonance* 2013;15:43.
33. Wacker CM, Fidler F, Dueren C, et al. Quantitative assessment of myocardial perfusion with a spin-labeling technique: preliminary results in patients with coronary artery disease. *J Magn Reson Imaging* 2003;18:555–60.
34. Salerno M, Beller GA. Noninvasive assessment of myocardial perfusion. *Circ Cardiovasc Imaging* 2009;2:412–24.
35. Bennett CL, Qureshi ZP, Sartor AO, et al. Gadolinium-induced nephrogenic systemic fibrosis: the rise and fall of an iatrogenic disease. *Clinical Kidney J* 2012;5:82–8.
36. McDonald RJ, McDonald JS, Kallmes DF, et al. Intracranial gadolinium deposition after contrast-enhanced MR imaging. *Radiology* 2015;275:772–82.
37. Bruder O, Wagner A, Lombardi M, et al. European Cardiovascular Magnetic Resonance (EuroCMR) registry—multinational results from 15 centers in 15 countries. *J Cardiovasc Magnetic Resonance* 2013;15:9.
38. Patel MR, Peterson ED, Dai D, et al. Low diagnostic yield of elective coronary angiography. *N Engl J Med* 2010;362:886–95.
39. Jespersen L, Hvelplund A, Abildstrom SZ, et al. Stable angina pectoris with no obstructive coronary artery disease is associated with increased risks of major adverse cardiovascular events. *Eur Heart J* 2012;33:734–44.

KEY WORDS adenosine stress, cardiac magnetic resonance, coronary artery disease, myocardial ischemia, T1 mapping.

APPENDIX For an expanded Methods section and supplemental figures, please see the online version of this manuscript.

RETRACTED