



OPEN ACCESS

ORIGINAL ARTICLE

Diagnostic value of exome and whole genome sequencing in craniosynostosis

Kerry A Miller,¹ Stephen R F Twigg,¹ Simon J McGowan,² Julie M Phipps,^{1,3} Aimée L Fenwick,¹ David Johnson,⁴ Steven A Wall,⁴ Peter Noons,⁵ Katie E M Rees,⁶ Elizabeth A Tidey,⁶ Judith Craft,⁷ John Taylor,⁷ Jenny C Taylor,^{8,9} Jacqueline A C Goos,¹⁰ Sigrid M A Swagemakers,¹¹ Irene M J Mathijssen,¹⁰ Peter J van der Spek,¹¹ Helen Lord,⁷ Tracy Lester,⁷ Noina Abid,¹² Deirdre Cilliers,^{3,4} Jane A Hurst,⁶ Jenny E V Morton,¹³ Elizabeth Sweeney,¹⁴ Astrid Weber,¹⁴ Louise C Wilson,⁶ Andrew O M Wilkie^{1,3,4}

► Additional material is published online only. To view please visit the journal online (<http://dx.doi.org/10.1136/jmedgenet-2016-104215>).

For numbered affiliations see end of article.

Correspondence to

Professor Andrew O M Wilkie, Weatherall Institute of Molecular Medicine, University of Oxford, John Radcliffe Hospital, Oxford OX3 9DS, UK; andrew.wilkie@imm.ox.ac.uk

Received 24 August 2016
Revised 26 September 2016
Accepted 19 October 2016
Published Online First
24 November 2016

ABSTRACT

Background Craniosynostosis, the premature fusion of one or more cranial sutures, occurs in ~1 in 2250 births, either in isolation or as part of a syndrome. Mutations in at least 57 genes have been associated with craniosynostosis, but only a minority of these are included in routine laboratory genetic testing.

Methods We used exome or whole genome sequencing to seek a genetic cause in a cohort of 40 subjects with craniosynostosis, selected by clinical or molecular geneticists as being high-priority cases, and in whom prior clinically driven genetic testing had been negative.

Results We identified likely associated mutations in 15 patients (37.5%), involving 14 different genes. All genes were mutated in single families, except for *IL11RA* (two families). We classified the other positive diagnoses as follows: commonly mutated craniosynostosis genes with atypical presentation (*EFNB1*, *TWIST1*); other core craniosynostosis genes (*CDC45*, *MSX2*, *ZIC1*); genes for which mutations are only rarely associated with craniosynostosis (*FBN1*, *HUWE1*, *KRAS*, *STAT3*); and known disease genes for which a causal relationship with craniosynostosis is currently unknown (*AHDC1*, *NTRK2*). In two further families, likely novel disease genes are currently undergoing functional validation. In 5 of the 15 positive cases, the (previously unanticipated) molecular diagnosis had immediate, actionable consequences for either genetic or medical management (mutations in *EFNB1*, *FBN1*, *KRAS*, *NTRK2*, *STAT3*).

Conclusions This substantial genetic heterogeneity, and the multiple actionable mutations identified, emphasises the benefits of exome/whole genome sequencing to identify causal mutations in craniosynostosis cases for which routine clinical testing has yielded negative results.

INTRODUCTION

Accurate molecular classification is critical for the clinical management, counselling and prognosis of individuals with suspected monogenic diseases, particularly where early diagnosis and intervention would substantially influence decision-making by the clinician or family. Traditional phenotypically guided genetic testing may fail to identify rarer

causes of disease as many conditions have a highly variable clinical presentation. The use of next-generation sequencing (NGS) technologies to interrogate the exome sequence (ES) or whole genome sequence (WGS) may circumvent some of these difficulties since these approaches are agnostic to the underlying genetic cause.^{1–3}

Craniosynostosis, a condition that affects ~1 in 2250 births,^{4–5} is defined as the premature fusion of one or more of the normally patent cranial sutures, a consequence of disruption in the coordinated patterning, proliferation and differentiation of these tissues.⁶ It has a highly heterogeneous and complex aetiology with contributions from monogenic, chromosomal, polygenic and environmental factors all playing a role.^{7–8} Craniosynostosis most commonly occurs in isolation, but a minority of cases are associated with additional clinical features as part of a syndrome, probably reflecting the co-option of pleiotropic signalling pathways to pattern and maintain the suture; association with >100 human syndromes has been reported.⁹ An underlying genetic cause can be identified in ~24% of cases, with mutations in just six genes (in decreasing order of frequency: *FGFR2*, *FGFR3*, *TWIST1*, *TCF12*, *ERF* and *EFNB1*) together accounting for over three-quarters of monogenic diagnoses.^{10–19} At least 52 other genes have been identified as recurrently mutated in craniosynostosis,^{8–20} but these rarer targets do not tend to be included in molecular testing panels unless indicated by specific clinical features. Craniosynostosis may also present as a low-frequency association with intellectual disability syndromes, possibly related to disturbed maintenance of suture patency.⁸

To evaluate the utility of ES and WGS in this context, we used these technologies to search for a molecular diagnosis in 40 patients with craniosynostosis who had previously been evaluated using existing routine molecular testing, without a diagnosis being made. Cases were identified as being of high priority for further investigation either by craniofacial clinical geneticists or by laboratory scientists specialising in craniofacial molecular diagnostics. From this cohort, we identified an



CrossMark

To cite: Miller KA, Twigg SRF, McGowan SJ, et al. *J Med Genet* 2017;**54**:260–268.

underlying molecular lesion in 15 (37.5%) families. We document several cases where the mutation identified either did not obviously fit with the original clinical diagnosis or where identification of the causal mutation would have proved difficult using traditional methods of molecular testing. We highlight five families for which diagnosis has immediately impacted on clinical management or counselling. This work illustrates the molecular diversity of causes of craniosynostosis and the added value that can be gained by a comprehensive diagnostic approach in difficult cases.

SUBJECTS AND METHODS

Ethics statement and prior clinical investigation

Written, informed consent for genetic research and publication of clinical photographs was obtained by the referring clinicians and their research teams. DNA was extracted from whole blood. Genetic testing by a clinically accredited laboratory was guided by the judgement of the referring clinician and diagnostic laboratory but usually included dideoxy sequencing of *TWIST1*, *TCF12* and *ERF* (entire gene), *FGFR2* and *FGFR3* (regions enriched for craniosynostosis-associated mutations) and multiplex-ligation-dependent probe amplification of *TWIST1* to exclude heterozygous deletions.^{7 17 18} Since chromosomal abnormalities account for 13–15% of genetic diagnoses in craniosynostosis,^{10 17} a karyotype or array comparative genomic hybridisation was undertaken in the majority of cases.

Cohort description

Subjects with craniosynostosis, who had previously been investigated by molecular genetic testing with normal findings, were identified either by four clinical geneticists with specialist expertise in craniosynostosis (n=36) or by clinical laboratory scientists working in a specialist genetic diagnostic service (n=20) for further investigation. Clinical geneticists were asked to prioritise cases thought most likely to have a genetic diagnosis (based on presence of syndromic features, multiple sutures affected, consanguinity or positive family history, and lack of any obvious environmental predisposition), particularly where there were active issues with genetic counselling. Twelve of the cases initially identified by clinical geneticists were excluded either because further targeted genetic testing identified a

monogenic cause (one case each with mutations in *ERF*,¹⁸ *FGFR2*¹¹ and *FLNA*,²¹ and two with *IL11RA* mutations),²² where enrolment into the Deciphering Developmental Disorders study³ was considered more appropriate (n=5) or where samples were not available for analysis (n=2). The remaining cases (n=24), together with parental samples (where available), were enrolled into the craniofacial research study following informed consent. Sequencing comprised 12 singletons, 1 parent–child duo, 10 parent–child trios and 1 trio comprising three affected individuals. Similar criteria were used by clinical laboratory scientists to prioritise 20 cases for ES; however, clinical information tended to be more limited and availability of sufficient stored DNA sample was often a decisive factor for case inclusion. For the laboratory samples, consent for research investigation was sought secondarily to enable the entire exome to be interrogated; two cases were excluded because consent was not obtained. In 16 of the remaining 18 laboratory diagnostic cases, ES was performed on the proband only; in one instance, the exome of an affected sibling was already available, and in another the family trio subsequently had WGS. Two duplicate families (29 and 34) identified by both clinicians and laboratory scientists are listed under the latter category in [table 1](#), which summarises the patterns of cranial suture involvement and syndromic features of the final total of 40 patients/families analysed, with further details in online supplementary table S1. In general, cases referred by clinical geneticists exhibited higher proportions of multisuture involvement and syndromic features ([table 1](#)). The significance of differences between two groups was calculated using Fisher's exact test.

Exome and whole genome sequencing

Exome capture of DNA from patients was carried out using the TruSeq v2 (Illumina), SureSelect Human All Exon Kit v4/v5 (Agilent) or SeqCap EZ Human Exome Library v2.0 (NimbleGen) following the manufacturer's instructions. We generated a library for each sample using DNA extracted from whole blood; usually we employed 3 µg DNA, except for SureSelect v5 processed samples from families 8, 16 and 17 only, for which we used 200 ng DNA. ES was performed on an Illumina HiSeq 2000 or 4000, with 75 or 100 bp paired-end reads. WGS was performed on 5 µg DNA extracted from blood

Table 1 Cranial suture involvement in patients recruited for exome sequence/whole genome sequence

| | Non-syndromic | | Syndromic | | Combined | |
|-------------------------|---------------|-------------------|-----------|-------------------|----------|-------------------|
| | Total | Mutation positive | Total | Mutation positive | Total | Mutation positive |
| Clinical genetic cases | | | | | | |
| Metopic | 0 | 0 | 2 | 2 | 2 | 2 |
| Sagittal | 0 | 0 | 0 | 0 | 0 | 0 |
| Unicoronal | 0 | 0 | 1 | 0 | 1 | 0 |
| Bicoronal | 2 | 0 | 2 | 2 | 4 | 2 |
| Multisuture | 3 | 1 | 12 | 5* | 15 | 6 |
| Total | 5 | 1 | 17 | 9 | 22 | 10 |
| Molecular genetic cases | | | | | | |
| Metopic | 0 | 0 | 0 | 0 | 0 | 0 |
| Sagittal | 0 | 0 | 2 | 0 | 2 | 0 |
| Unicoronal | 5 | 1 | 1 | 1 | 6 | 2 |
| Bicoronal | 2 | 0 | 2 | 1* | 4 | 1 |
| Multisuture | 1 | 0 | 5 | 2 | 6 | 2 |
| Total | 8 | 1 | 10 | 4 | 18 | 5 |

*Includes likely novel disease gene, still undergoing validation.

Developmental defects

by Complete Genomics (a BGI Company) and analysed as previously described.²³

Bioinformatic analysis

ES reads were mapped to the GRCh38 reference genome with Bowtie 2²⁴ and removal of artefacts (unmapped sequences, duplicate PCR products and likely pseudogene sequences) using custom Perl scripts.¹⁸ Variants were called using SAMtools v1.1²⁵ and Platypus v0.5.2.²⁶ Sequence reads from WGS were mapped to the GRCh37 reference genome and analysed as previously described.²³ The pathogenicity of each variant was given a custom deleterious score based on a six-point scale,²⁷ calculated using output from ANNOVAR.²⁸ Variants predicted to affect splicing were assigned a deleterious score based on MaxEntScan score differences,²⁹ and the relationship of variants present in known disease-causing genes analysed for pathogenicity using ClinVar.³⁰ Variants with minor allele frequency (MAF) >1% in dbSNP or ExAC were removed, and remaining variants examined manually by visualisation in GBrowse (hg37/hg38).³¹

In families comprising parent–child trios with a sporadic affected individual, we evaluated variants based on all likely modes of inheritance; de novo mutation, recessive (homozygous and compound heterozygous) and X-linked hemizygous variants (in males). For cases in which the parents were known to be related, the proband was usually sequenced as a singleton and the data interrogated for homozygous changes. For all samples, data were analysed for variants in 57 genes recurrently mutated in craniosynostosis⁸ and 1313 genes curated as being mutated in developmental disorders.³

Variant validation

Confirmation of variants was carried out by dideoxy sequencing or restriction digest of genomic PCR amplification products. Primer sequences and conditions are detailed in online supplementary table S2. Amplification products were sequenced using the BigDye Terminator v3.1 cycle sequencer system (Applied Biosystems) and visualised using BioEdit Sequence Alignment Editor (Ibis Biosciences) and Mutation Surveyor Software (SoftGenetics).

Where a previously undescribed de novo variant was identified in a singleton sample (ie, *HUWE1*), correct sample relationships of the trio were checked by demonstrating consistent inheritance of nine microsatellite loci (*D1S2826*, *D3S1311*, *D5S2027*, *D6S1610*, *D9S158*, *D10S548*, *D13S1265*, *D14S280* and *D18S474*), labelled with 6-FAM fluorescent tags.

RESULTS

Overview of molecular findings

We used either ES (n=37) or WGS (n=3) to seek a causative mutation in the two patient cohorts. In the cases from clinical geneticists (n=22), interpretation was often assisted by sequencing samples from unaffected parents or affected first-degree relatives; 23 additional samples were sequenced in this group (see online supplementary table S1). For most cases from the diagnostic laboratory, samples from relatives were either unavailable or not consented for analysis of ES/WGS (as described above) and, with two exceptions (total of three additional samples sequenced), these cases were analysed as singletons.

Mutations considered to be clinically significant (for the diagnosis of craniosynostosis and/or another genetic disorder) were identified in 15 of the 40 patients (37.5%), including two cases associated with putative novel disease genes that are still undergoing validation (table 2). Significantly more positive diagnoses

were found in syndromic (13/27) than non-syndromic (2/13) patients (one-tailed p=0.046). The number of mutations identified in patients recruited via clinical geneticists (including the two duplicate ascertainties) was higher (11/24; 46%) compared with those recruited via the diagnostic laboratory (5/18; 28%), likely a consequence of more rigorous clinical selection and inclusion of sequencing data from a greater number of additional family members in these cases; however, the difference was not significant (one-tailed p=0.19). A positive diagnosis was obtained in a higher proportion of families in which multiple individuals were sequenced (6/14; 43%) than when singletons were sequenced (9/26; 35%), but this difference was also not significant. When the case solution rate was analysed in terms of total samples sequenced, sequencing of multiple individuals in a family appeared less cost-effective (six solved using a total of 40 ES/WGS; an efficiency of 0.43 per exome/genome sequenced compared with singleton sequencing).

Table 2 summarises the 13 cases or families with mutation in a validated disease gene. Seven of the mutations identified (in *AHDC1*, *EFNB1*, *FBN1*, *IL11RA*, *KRAS*, *MSX2*, *STAT3*) were previously reported; in two instances (*CDC45* and *HUWE1*), the patients contributed to the first reported disease gene identification;^{2,32} and in four cases, the mutations are newly identified and help to extend the genotype–phenotype spectrum (mutations in *IL11RA*, *NTRK2*, *TWIST1*, *ZIC1*). The associated phenotypes are summarised in table 2, and complete details are provided in online supplementary table S1. Aside from the importance of a molecular diagnosis to end the diagnostic odyssey and to enable precise genetic counselling (with appropriate estimation of recurrence risk and testing of at-risk family members), in five families the diagnosis had unexpected, actionable consequences for immediate clinical management. Details of these latter cases are provided as brief case reports to illustrate the range of diagnostic and management issues encountered; more complete descriptions are provided as online supplementary case reports.

Case reports

Family 11: *FBN1* mutation

This boy (II-3 in figure 1A) was initially diagnosed with Shprintzen-Goldberg syndrome based on the combination of sagittal synostosis, blue sclerae, micrognathia, ligamentous laxity, bilateral recurrent inguinal herniae, tall stature and mildly abnormal aortic contour on echocardiography. However, sequencing of *SKI*, in addition to *TGFBR1* and *TGFBR2*, did not reveal any mutations.⁴⁰

ES was performed on the proband only. Concomitantly, the referring clinician reported that the patient, now aged 8 years, had presented with subluxed lenses; together with the aortic findings, this suggested possible Marfan syndrome (MFS). Scrutiny of the ES data revealed two rare heterozygous variants in the *FBN1* (Fibrillin 1) gene, c.2615A>G (p.Lys872Arg) and c.8226+5G>A. Dideoxy-sequencing of parental samples showed that whereas the p.Lys872Arg substitution had been inherited from the unaffected father (not shown), the c.8226+5G>A variant had arisen de novo (figure 1A). The c.8226+5G>A variant, which was reconfirmed in a diagnostic laboratory, has been identified previously in a patient with a progeroid variant of MFS;³⁵ a different mutation of the same splice site (c.8226+1G>A) was shown to cause skipping of the upstream exon, introducing a frameshift and premature stop codon.⁴¹

Confirmation of the molecular diagnosis of MFS has triggered a programme of lifelong monitoring owing to the association with progressive aortic dilatation; aged 10 years, mild aortic

Table 2 Summary details of patients with a positive genetic diagnosis

| Family | Sex | GENE | Mutation | Inheritance | Ref | CRS | Clinical features† |
|--------|-----|--------|---------------------|-------------------------------------|-------|-------|--|
| 3 | F | CDC45 | c.[226A>C];[469C>T] | Compound heterozygous | 32 | BC | Short stature, thin eyebrows, anteriorly placed anus |
| 4 | M | IL11RA | c.[886C>T];[886C>T] | Homozygous | 22 | P | Exorbitism, intellectual disability, atopy. ?Crouzon syndrome |
| 7 | F | Novel‡ | p.[R296W];[R296W] | Homozygous | | P | Mid-face hypoplasia, corneal ulceration, scoliosis, severe respiratory tract infections/bronchiectasis, mild-moderate developmental delay |
| 9 | M | IL11RA | c.[98dupC];[98dupC] | Homozygous | – | S, BC | Crouzonoid facies, mild developmental delay, dental anomalies, patent ductus arteriosus, atrial septal defect, umbilical hernia |
| 10 | M | MSX2 | c.443C>T | Heterozygous (from affected mother) | 33 34 | BC | Mild learning difficulties, short, broad thumbs, 5th finger clinodactyly, thick hair, squint and hydrocoele |
| 11 | M | FBN1 | c.8226+5G>A | De novo | 35 | S, M | Exorbitism, ligamentous laxity, recurrent inguinal herniae, tall stature; lens subluxation and mild aortic dilatation aged 8 years |
| 14 | M | HUWE1 | c.328C>T | De novo | 2 | M | Facial dysmorphism, dental anomalies, pectus excavatum, scoliosis, long palms, Chiari malformation, moderate-severe intellectual disability |
| 16 | M | ZIC1 | c.1101C>A | Suspected de novo§ | – | S, BL | Microcephaly, asymmetric ventriculomegaly, possible abnormalities on MRI brain imaging |
| 18 | M | TMIST1 | c.350A>T | De novo | – | M | Hypertelorism, wide anterior fontanelle, upper eyelid colobomas, pseudoproptosis, dysplastic cupped ears, syndactyly of fingers, bilateral talipes, bilateral undescended testes, imperforate anus, hypertrichosis |
| 21 | F | KRAS | c.40G>A | De novo | 36 | P | Exorbitism, cloverleaf skull |
| 23 | F+M | Novel¶ | p.V14I | Compound heterozygous | | BC | Bilateral superior vena cava, dilated cardiomyopathy, rudimentary right thumb, duplex kidney, anterior anus, bilateral inguinal herniae, growth deficiency |
| 24 | F | AHDC1 | c.2373_2374delTG | De novo | 37 | BC, M | Moderate developmental delay, hoarse cry |
| 25 | F | EFNB1 | c.325C>T | Paternal | 38 | RC | Hypertelorism |
| 29 | M | STAT3 | c.1915C>T | De novo | 39 | P | Crouzonoid appearance, mild global developmental delay; necrotising pneumonia and bronchopleural fistula aged 3 years |
| 37 | F | NTRK2 | c.1330G>T | Suspected de novo§ | – | LC | Facial asymmetry, progressive onset of aggressive outbursts, ritualised behaviours and language delay, hyperphagic obesity, streak ovaries |

†See online supplementary table S1 for detailed information.

‡Gene identity confirmed by functional testing (manuscript submitted).

§Father's sample not available for analysis.

¶Gene identity supported by similar case found on GeneMatcher; functional testing ongoing.

CRS, sutures fused in craniosynostosis; BC, bicoronal; BL, left lambdoid; LC, left coronal; LL, left lambdoid; M, metopic; P, pansynostosis; RC, right coronal; RL, right lambdoid; S, sagittal.

Developmental defects

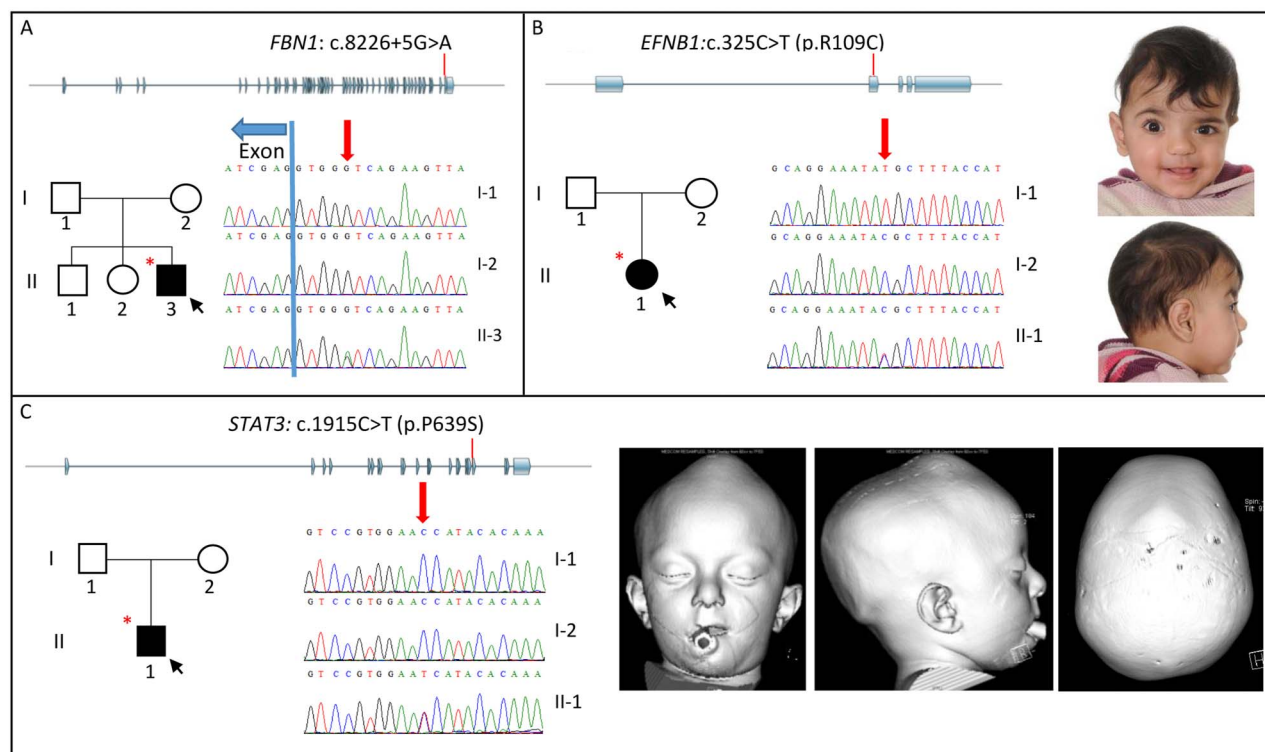

Figure 1 Family pedigrees, clinical photographs/3D-CT scans and sequencing traces of families with mutations identified in *FBN1* (A), *EFNB1* (B) and *STAT3* (C). Each panel shows the location of the mutation (red line) within the gene structure (exons in blue), family pedigree (affected individuals are in black, black arrow depicts the proband and individuals selected for exome sequence/whole genome sequence are indicated with a red asterisk), sequence traces of indicated individuals (red arrow indicates position of mutation) and clinical photographs (B) and 3D-CT scans (C) of affected individuals. Note facial asymmetry associated with right unicoronal synostosis in patient with *EFNB1* mutation (B); there is moderate hypertelorism, but the grooving of the nasal tip usually observed in craniofrontonasal syndrome is absent. In the patient with the *STAT3* mutation (C), images with soft tissue windows (left and centre) show exorbitism, mid-face hypoplasia and vertex bulge; image with bone windows (right) shows fusion of all sutures of the skull vault.

root dilatation was observed (Z score=3.02). Of note, craniosynostosis is an extremely rare but previously recognised association of MFS.^{42 43}

Family 21: *KRAS* mutation

This girl presented neonatally with a cloverleaf skull appearance. 3D-CT revealed synostosis of multiple cranial sutures. There were no additional syndromic features and cardiac examination was normal. Raised intracranial pressure (ICP) was documented, requiring a posterior vault expansion with springs, performed at the age of 3 months, and insertion of a right parietooccipital ventriculoperitoneal shunt.

WGS of the parent-child trio identified a heterozygous de novo mutation (c.40G>A encoding p.V14I) in *KRAS*, which has been reported previously in patients with Noonan syndrome.³⁶ In the light of the exome results, an echocardiogram was performed, which was normal at almost 3 years of age, but she will continue cardiac surveillance. A coagulation screen has been normal but recommendations have been made to repeat it prior to any future surgery. Craniosynostosis is a rare but previously recognised complication of Noonan syndrome, being particularly associated with *KRAS* mutations.⁴⁴

Family 25: *EFNB1* mutation

The female proband (II-1 in [figure 1B](#)), the first-born child to healthy parents with no relevant family history, was noted to have facial asymmetry at birth. Physical examination showed hypertelorism and ridging over the right coronal suture. A 3D-CT scan confirmed right coronal synostosis. She underwent

a fronto-orbital advancement and remodelling (FOAR) procedure aged 15 months.

ES identified a heterozygous mutation (c.325C>T; p.Arg109Cys) in the X-linked *EFNB1* (ephrin-B1) gene, previously reported in a patient with craniofrontonasal syndrome (CFNS).³⁸ Dideoxy sequencing of the parents showed that the clinically unaffected father (I-1) was hemizygous for the same variant ([figure 1B](#)). CFNS presents a paradoxical pattern of severity for an X-linked disorder, with heterozygous females more severely affected than hemizygous males, who can be non-penetrant.⁴⁵ The result predicts that 100% of female children of the father would be expected to exhibit CFNS and/or craniosynostosis, and the couple have elected to enrol in a programme of preimplantation genetic diagnosis (PGD), selecting only male embryos for uterine transfer.

Family 29: *STAT3* mutation

This boy (II-1 in [figure 1C](#)) presented to the craniofacial unit at 2 years of age with mild mid-facial hypoplasia, a short nose with a convex ridge, exorbitism and mild global development delay; 3D-CT scan demonstrated fusion of all of the cranial sutures with convexity of the closed anterior fontanelle, prominent ventricles and crowded basal cisterns. At the age of 2 years 2 months, ophthalmological assessment showed bilateral papilloedema and invasive monitoring demonstrated significantly raised ICP. He underwent a posterior vault expansion with insertion of springs at the age of 28 months.

ES of the proband was performed. This identified a heterozygous c.1915C>T (p.Pro639Ser) mutation in the SH2 domain

encoded by *STAT3* (signal transducer and activator of transcription 3), which was previously reported in a case of hyper-IgE/ Jobs syndrome.⁴⁰ Dideoxy-sequencing of the parents showed that the mutation had arisen *de novo* (figure 1C).

Upon feedback of this finding, it transpired that the proband had more recently presented at the age of 3 years 3 months with an upper respiratory tract infection, progressing to severe necrotising pneumonia with a pulmonary abscess and pneumatocele. He developed a pneumothorax and bronchopleural fistula; following two unsuccessful attempts at surgical resection, he required a right lower lobe segmentectomy. A large secundum atrial septal defect required patch closure at 5 years of age. Further immunological assessment demonstrated a markedly elevated total IgE of 3091 kU/L (normal range 0–52). He commenced prophylactic azithromycin and itraconazole and is awaiting a suitably matched donor for stem cell transplantation. Bone mineral density assessment was normal, but he takes multi-vitamin supplements including vitamin D and is under enhanced dental and skeletal surveillance.

Family 37: *NTRK2* mutation

The female proband presented with an asymmetric face at 12 months of age and left coronal synostosis was diagnosed on 3D-CT scan; there were no syndromic features. She underwent a FOAR procedure aged 17 months. On clinical follow-up at the age of 2 years 8 months, she was noted to have episodes of temper tantrums and was exhibiting speech and language delay. By the age of 6 years, she required a school statement indicating moderate learning difficulties. ES identified a heterozygous non-sense mutation (c.1330G>T; p.Gly444*) in *NTRK2*, encoding neurotrophic tyrosine receptor kinase, type 2, with a predicted loss of the entire intracellular tyrosine kinase domain. The proband's mother did not carry the mutation and the father was not available for analysis. Dominant mutations of *NTRK2* have been described in association with hyperphagic obesity associated with developmental delay (OBHD), and functional studies have pointed to haploinsufficiency as the likely pathogenic mechanism of disease associated with a previously identified p.Tyr722Cys substitution.^{46 47}

The discovery of the *NTRK2* mutation prompted a further endocrinology assessment at the age of 7 years 6 months. Her height was 135.2 cm (+2.04 SD), weight 46.2 kg (+3.19 SD) and body mass index 25.3 kg/m² (+3.1 SD), consistent with a diagnosis of OBHD. She was noted to have a long-standing history of hyperphagia. The oral glucose tolerance test was normal; streak ovaries and uterus were evident on ultrasound scan. Management implications have included referral to a clinical psychologist and dietitian to address her eating behaviours, and regular monitoring for secondary complications including cardiovascular disease and diabetes.

DISCUSSION

We present, to our knowledge, the first investigation of the added value provided by ES or WGS in molecular genetic diagnosis of craniosynostosis, applied to two cohorts of patients (total of 40) identified as high-priority cases by clinical or laboratory geneticists following negative results from routine molecular genetic testing. We identified 13 mutations in 12 confirmed disease genes that we considered to be pathogenic. Seven of the particular DNA sequence changes found were previously reported, whereas an additional six are currently unique to the patients described here. The newly identified variants were considered pathogenic using evidence from population MAF data, predictive computational data and studies of aberrant function

(either performed ourselves or published in the literature), according to guidelines from the Association for Clinical Genetic Science.⁴⁸ In addition, we identified at least two likely novel disease-associated genes; further studies to corroborate these findings are ongoing, so details are not presented here. Including these latter cases, our overall success rate in identifying pathogenic mutations was 15/40 (37.5%), which is towards the upper end of the range usually quoted in ES/WGS analysis of other diseases with a major genetic component.^{1–3} We used a mixed strategy of sequencing both singletons and multiple family members; the latter strategy was associated with a higher success rate per family, but the former with a 2.3-fold higher success rate per sample sequenced. Although trio sequencing is the favoured design in many other ES/WGS studies because complete bioinformatic analysis of the data is more straightforward,^{1–3} singleton sequencing appears more cost-effective in a diagnostic setting.

Craniosynostosis comprises a very diverse group of disorders and its causes are correspondingly heterogeneous, with intra-uterine fetal head constraint, reduced transduction of stretch forces from the growing brain owing to poor intrinsic growth, and polygenic background all likely to play substantial roles, in addition to monogenic causes.⁸ Since a major motivation of this work was to use NGS to identify novel disease genes in craniosynostosis, we selected cases suspected to have a genetic cause, based on positive family history, presence of additional syndromic features or multiple suture fusions, and for which clinically guided genetic testing had been normal. Although this strategy was successful, with at least four newly recognised disease genes for craniosynostosis being identified as part of this study (*CDC45*³² and *HUWE1*,² and two awaiting further corroboration), the major finding presented here is that NGS is very valuable for diagnosis of a long 'tail' of rare genetic associations with craniosynostosis. All of these positive diagnoses have made a critical difference to genetic counselling, with some having broader management implications.

To understand why a genetic diagnosis in craniosynostosis may elude standard molecular diagnostic testing, we categorised each additional diagnosis in terms of the molecular genetic framework recently presented by Twigg and Wilkie.⁸ These authors identified 57 genes as recurrently mutated in craniosynostosis, of which they categorised 20 as 'core genes' (craniosynostosis present in >50% of patients with specific categories of mutation in that gene), while mutations in the remaining 37 genes were associated with craniosynostosis in only a minority of cases. The core genes could be further subdivided into six with mutations each accounting for >0.5% of all craniosynostosis and 14 more rarely mutated genes. Figure 2 summarises how the 13 identified mutations are classified according to this framework. While, not surprisingly, the number of mutations identified, as a proportion of total genes in the category, rose progressively as the pathogenic hierarchy was ascended, there were multiple genes in each category. This includes two genes (*NTRK2*, *AHDC1*), for which we are unaware of any previous association with craniosynostosis; it is unclear whether the co-occurrence of the mutation and sentinel phenotype is causally linked (potentially through the adverse effect of the mutation on brain development)⁸ or simply coincidental.

In the cases found to have mutations in the 'core' genes, the question arises why these were not identified by testing within the routine diagnostic service. In the patients with *EFNB1* and *TWIST1* mutations, the diagnosis was missed because analysis of the relevant gene had not been requested by the clinician; either because of an unusually mild presentation (*EFNB1*, figure 1B) or a

Developmental defects

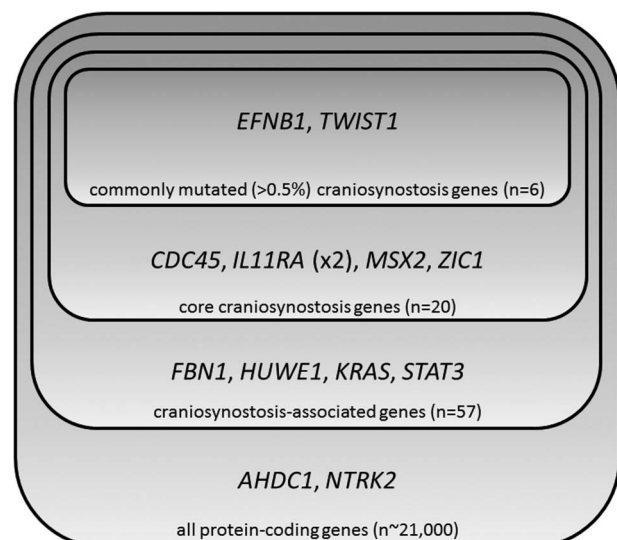

Figure 2 Identified mutations and their association within the classification of craniosynostosis-associated genes proposed by Twigg and Wilkie.⁸

severe, atypical presentation (*TWIST1*). Of the other core genes, homozygous mutations in *IL11RA*, first described in 2011,²² are increasingly recognised, especially in consanguineous families from the Indian subcontinent, and clinical diagnostic testing has now been introduced in the UK (http://ukgtn.nhs.uk/uploads/tx_ukgtn/CRSDA_IL11RA_GD_Sept_14.pdf). Although a specific heterozygous mutation of *MSX2* encoding Pro148His was the first molecular lesion to be described in craniosynostosis in 1993,⁴⁹ only two further families (both segregating p.Pro148Leu) have subsequently been reported worldwide,^{33 34} and the family described here (also with p.Pro148Leu) is the first known in the UK. Finally, the *CDC45* patient contributed to the recent identification of mutations in this gene,³² and the patient with the *ZIC1* mutation extends the currently described genotype–phenotype correlation,⁵⁰ being the first with a mutation in exon 2 and also the first with involvement of the sagittal suture instead of the originally described presentation with bilateral coronal synostosis.

As in any branch of genetic medicine, achieving a precise molecular diagnosis has immediate implications for genetic counselling, both in terms of recurrence risk and for targeted preventive measures. The common craniosynostosis syndromes all show dominant patterns of inheritance, so that when parents are clinically unaffected, empiric recurrence risks are low (around 5%).^{7 51} Our cohort illustrates two scenarios where providing the standard genetic advice would substantially underestimate recurrence risks. In family 25 (*EFNB1* mutation), the clinically unaffected father was shown to be hemizygous for the mutation originally identified in his daughter, indicating that the risk of CFNS in future female children is 100%. In family 3 (*CDC45* mutation), the autosomal-recessive inheritance of this disorder raises the recurrence risk for children of the unaffected parents to 25%. Both findings have affected reproductive decision-making; one family is seeking PIGD, whereas in the other, the option not to have further children is being considered.

In addition to the genetic implications, in several cases (mutations in the *FBN1*, *KRAS*, *NTRK2* and *STAT3* genes), the molecular diagnosis has had immediate implications for clinical management, as described in the case reports, so genetic diagnosis was additionally important. Mutations in each of these genes are only infrequently associated with craniosynostosis; indeed,

the presence of the craniosynostosis may have delayed correct diagnosis by laying a confusing trail. As a result of the molecular diagnosis, appropriate, potentially life-saving monitoring has been instigated. The high apparent rate of rare actionable mutations identified in complex craniosynostosis without an obvious diagnosis may reflect developmental pleiotropy of signalling in the cranial sutures, with multiple pathways, co-opted from more ancient uses in embryogenesis, implicated at different stages of suture development.⁸

In summary, our findings illustrate the considerable added value provided by ES/WGS to the precise diagnosis of patients with craniosynostosis suspected to have a genetic cause, but where routine testing has failed to elucidate this. As technologies improve, a strategic question in molecular diagnostics is whether it is preferable to extend panel tests to more genes or whether to opt directly for ES/WGS. Aside from the most common disease-associated mutations, for which targeted testing currently remains cost-effective, we propose, based on the distribution of mutations identified (figure 2), together with the substantial burden of actionable findings (case reports), a low threshold for implementing ES/WGS. An additional benefit of this strategy is that it may identify new disease loci,^{2 32} enabling improved diagnostic and management strategies in the future.

GENE ACCESSION NUMBERS

AHDC1 (NM_001029882), *CDC45* (NM_003504), *EFNB1* (NM_004429), *FBN1* (NM_000138), *HUWE1* (NM_031407), *IL11RA* (NM_001142784), *KRAS* (NM_033360), *MSX2* (NM_002449), *NTRK2* (NM_001007097), *TWIST1* (NM_000474), *STAT3* (NM_139276), *ZIC1* (NM_003412).

WEB RESOURCES

MaxEntScan (http://genes.mit.edu/burgelab/maxent/Xmaxentscan_scoreseq.html)
 NNSPLICE/BDGP (http://www.fruitfly.org/seq_tools/splice.html)
 dbSNP (<http://www.ncbi.nlm.nih.gov/SNP/>)
 ExAC (<http://exac.broadinstitute.org/>)
 GeneMatcher (<https://genematcher.org/>)
 ClinVAR (<http://www.ncbi.nlm.nih.gov/clinvar/>)
 LOVD (<http://databases.lovd.nl/shared/genes/ZIC1>)

Author affiliations

- ¹Clinical Genetics Group, Weatherall Institute of Molecular Medicine, University of Oxford, Oxford, UK
- ²Computational Biology Research Group, Weatherall Institute of Molecular Medicine, University of Oxford, Oxford, UK
- ³Department of Clinical Genetics, Oxford University Hospitals NHS Foundation Trust, Oxford, UK
- ⁴Craniofacial Unit, Oxford University Hospitals NHS Foundation Trust, Oxford, UK
- ⁵Department of Craniofacial Surgery, Birmingham Children's Hospital NHS Foundation Trust, Birmingham, UK
- ⁶North East Thames Regional Genetics Service, Great Ormond Street Hospital for Children NHS Foundation Trust, London, UK
- ⁷Oxford Medical Genetics Laboratories, Oxford University Hospitals NHS Foundation Trust, Oxford, UK
- ⁸Oxford Biomedical Research Centre, National Institute for Health Research, Oxford, UK
- ⁹Wellcome Trust Centre for Human Genetics, University of Oxford, Oxford, UK
- ¹⁰Department of Plastic and Reconstructive Surgery and Hand Surgery, Erasmus Medical Centre, University Medical Centre Rotterdam, Rotterdam, The Netherlands
- ¹¹Department of Bioinformatics, Erasmus Medical Centre, University Medical Centre Rotterdam, Rotterdam, The Netherlands
- ¹²Department of Paediatric Endocrinology, The Royal Belfast Hospital for Sick Children, Belfast, UK
- ¹³Clinical Genetics Unit, Birmingham Women's Hospital NHS Foundation Trust, Birmingham, UK
- ¹⁴Department of Clinical Genetics, Liverpool Women's NHS Foundation Trust, Liverpool, UK

Acknowledgements The authors are very grateful to all the families for their participation in this study. The authors thank Ed Blair, Claire Bull, Helen Cox, Gillian Roberts, Vivienne Sutton and Denise Williams for patient referral and recruitments, Sue Butler, John Frankland and Tim Rostron for help with cell culture and DNA sequencing, staff at the High-Throughput Genomics facility at the Wellcome Trust Centre for Human Genetics (Oxford) for Illumina sequencing, and Nils Koelling for assistance with bioinformatics.

Contributors KAM, SRFT, JMP, ALF, DJ, SAW, PN, KEMR, EAT, JC, JT, JCT, JACG, IMJM, HL, TL, NA, DC, JAH, JEV, ES, AW, LCW and AOMW contributed to patient recruitment, genetic or functional work. SJM, SMAS and PJS performed bioinformatics analyses. KAM and AOMW wrote the manuscript, with clinical input from NA, JAH, JEV, AW and LCW.

Funding Core facilities were supported by the WIMM Strategic Alliance (G0902418 and MC_UU_12025). This work was supported by National Institute for Health Research (NIHR) Oxford Biomedical Research Centre Programme (JCT and AOMW), the Department of Health, UK, Quality, Improvement, Development and Initiative Scheme (QIDIS) (AOMW) and the Wellcome Trust (Project Grant 093329 to AOMW and SRFT, and Senior Investigator Award 102731 to AOMW).

Disclaimer The views expressed in this publication are those of the authors and not necessarily those of the NHS, the NIHR or the Department of Health.

Competing interests None declared.

Patient consent Obtained.

Ethics approval London—Riverside Research Ethics Committee (reference 09/H0706/20).

Provenance and peer review Not commissioned; externally peer reviewed.

Data sharing statement ES data for samples where we obtained the appropriate consent are available from the ENA under accession number PRJEB17650. Previously unreported mutations, where we have obtained the relevant consent (ie, *ZIC1*), have been uploaded to the appropriate LOVD 3.0 shared installation locus specific database (Variant ID #0000127941).

Open Access This is an Open Access article distributed in accordance with the terms of the Creative Commons Attribution (CC BY 4.0) license, which permits others to distribute, remix, adapt and build upon this work, for commercial use, provided the original work is properly cited. See: <http://creativecommons.org/licenses/by/4.0/>

REFERENCES

- 1 Gilissen C, Hehir-Kwa JY, Thung DT, van de Vorst M, van Bon BW, Willemsen MH, Kwint M, Janssen IM, Hoischen A, Schenck A, Leach R, Klein R, Tearle R, Bo T, Pfundt R, Yntema HG, de Vries BB, Kleefstra T, Brunner HG, Vissers LE, Veltman JA. Genome sequencing identifies major causes of severe intellectual disability. *Nature* 2014;511:344–7.
- 2 Taylor JC, Martin HC, Lise S, Broxholme J, Cazier JB, Rimmer A, Kanapin A, Lunter G, Fiddy S, Allan C, Aricescu AR, Attar M, Babbs C, Becq J, Beeson D, Bento C, Bignell P, Blair E, Buckle VJ, Bull K, Cais O, Cario H, Chapel H, Copley RR, Cornall R, Craft J, Dahan K, Davenport EE, Dendrou C, Devuyt O, Fenwick AL, Flint J, Fugger L, Gilbert RD, Goriely A, Green A, Greger IH, Grocock R, Gruszczyk AV, Hastings R, Hatton E, Higgs D, Hill A, Holmes C, Howard M, Hughes L, Humburg P, Johnson D, Karpe F, Kingsbury Z, Kini U, Knight JC, Krohn J, Lambie S, Langman C, Lonie L, Luck J, McCarthy D, McGowan SJ, McMullin MF, Miller KA, Murray L, Nemeth AH, Nesbit MA, Nutt D, Ormondroyd E, Oturai AB, Pagnamenta A, Patel SY, Percy M, Petousi N, Piazza P, Piret SE, Polanco-Echeverry G, Popitsch N, Powrie F, Pugh C, Quek L, Robbins PA, Robson K, Russo A, Sahgal N, van Schouwenburg PA, Schuh A, Silverman E, Simmons A, Sorensen PS, Sweeney E, Taylor J, Thakker RV, Tomlinson I, Trebes A, Twigg SRF, Uhlig HH, Vyas P, Vyse T, Wall SA, Watkins H, Whyte MP, Witty L, Wright B, Yau C, Buck D, Humphray S, Ratcliffe PJ, Bell JL, Wilkie AOM, Bentley D, Donnelly P, McVean G. Factors influencing success of clinical genome sequencing across a broad spectrum of disorders. *Nat Genet* 2015;47:717–26.
- 3 Fitzgerald TW GS, Jones WD, van Kogelenberg M, King DA, McRae J, Morley KI, Parthiban V, Al-Turki S, Ambridge K, Barrett DM, Bayzina T, Clayton S, Coomber EL, Gribble S, Jones P, Krishnappa N, Mason LE, Middleton A, Miller R, Prigmore E, Rajan D, Sifrim A, Tivey AR, Ahmed M, Akawi N, Andrews R, Anjum U, Archer H, Armstrong R, Balasubramanian M, Banerjee R, Baralle D, Batstone P, Baty D, Bennett C, Berg J, Bernhard B, Bewan AP, Blair E, Blyth M, Bohanna D, Bourdon L, Bourn D, Brady A, Bragin E, Brewer C, Brueton L, Brunstrom K, Bumpstead SJ, Bunyan DJ, Burn J, Burton J, Canham N, Castle B, Chandler K, Clasper S, Clayton-Smith J, Cole T, Collins A, Collinson MN, Connell F, Cooper N, Cox H, Cresswell L, Cross G, Crow Y, D'Alessandro M, Dabir T, Davidson R, Davies S, Dean J, Deshpande C, Devlin G, Dixit A, Dominiczak A, Donnelly C, Donnelly D, Douglas A, Duncan A, Eason J, Edkins S, Ellard S, Ellis P, Elmslie F, Evans K, Everest S, Fendick T, Fisher R, Flinter F, Foulds N, Fryer A, Fu B, Gardiner C, Gaunt L, Ghali N, Gibbons R, Gomes Pereira SL, Goodship J, Goudie D, Gray E, Greene P, Greenhalgh L, Harrison L, Hawkins R, Hellens S, Henderson A, Hobson E, Holden S, Holder S, Hollingsworth G, Homfray T, Humphreys M, Hurst J, Ingram S, Irving M, Jarvis J, Jenkins L, Johnson D, Jones D, Jones E, Josifova D, Joss S, Kaemba B, Kazembe S, Kerr B, Kini U, Kinning E, Kirby G, Kirk C, Kivuva E, Kraus A, Kumar D, Lachlan K, Lam W, Lampe A, Langman C, Lees M, Lim D, Lowther G, Lynch SA, Magee A, Maher E, Mansour S, Marks K, Martin K, Maye U, McCann E, McConnell V, McEntagart M, McGowan R, McKay K, McKee S, McMullan DJ, McNerlan S, Mehta S, Metcalfe K, Miles E, Mohammed S, Montgomery T, Moore D, Morgan S, Morris A, Morton JEV, Mugalaasi H, Murday V, Nevitt L, Newbury-Ecob R, Norman A, O'Shea R, Ogilvie C, Park S, Parker MJ, Patel C, Paterson J, Payne S, Phipps J, Pilz DT, Porteous D, Pratt N, Prescott K, Price S, Pridham A, Procter A, Purnell H, Ragge N, Rankin J, Raymond L, Rice D, Robert L, Roberts E, Roberts G, Roberts J, Roberts P, Ross A, Rosser E, Sagar A, Samant S, Sandford R, Sarkar A, Schweiger S, Scott C, Scott R, Selby A, Seller A, Sequeira C, Shannon N, Sharif S, Shaw-Smith C, Shearing E, Shears D, Simonin I, Simpkin D, Singdon R, Skitt Z, Smith A, Smith B, Smith K, Smithson S, Sneddon L, Splitt M, Squires M, Stewart F, Stewart H, Suri M, Sutton V, Swaminathan GJ, Sweeney E, Tatton-Brown K, Taylor C, Taylor R, Tein M, Temple IK, Thomson J, Tolmie J, Torokwa A, Treacy B, Turner C, Turnpenny P, Tysoe C, Vandersteegen A, Vasudevan P, Vogt J, Wakeling E, Walker D, Waters J, Weber A, Wellesley D, Whiteford M, Widaa S, Wilcox S, Williams D, Williams N, Woods G, Wragg C, Wright M, Yang F, Yau M, Carter NP, Parker M, Firth HV, FitzPatrick DR, Wright CF, Barrett JC, Hurles ME. Large-scale discovery of novel genetic causes of developmental disorders. *Nature* 2015;519:223–8.
- 4 Boulet SL, Rasmussen SA, Honein MA. A population-based study of craniosynostosis in metropolitan Atlanta, 1989–2003. *Am J Med Genet A* 2008;146A:984–91.
- 5 Lajeunie E, Le Merrer M, Bonaiti-Pellie C, Marchac D, Renier D. Genetic study of nonsyndromic coronal craniosynostosis. *Am J Med Genet* 1995;55:500–4.
- 6 Morriss-Kay GM, Wilkie AOM. Growth of the normal skull vault and its alteration in craniosynostosis: insights from human genetics and experimental studies. *J Anat* 2005;207:637–53.
- 7 Johnson D, Wilkie AOM. Craniosynostosis. *Eur J Hum Genet* 2011;19:369–76.
- 8 Twigg SRF, Wilkie AOM. A genetic-pathophysiological framework for craniosynostosis. *Am J Hum Genet* 2015;97:359–77.
- 9 Cohen MM, MacLean RE. *Craniosynostosis: diagnosis, evaluation, and management*. 2nd edn. USA: Oxford University Press, 2000.
- 10 Wilkie AOM, Byren JC, Hurst JA, Jayamohan J, Johnson D, Knight SJ, Lester T, Richards PG, Twigg SRF, Wall SA. Prevalence and complications of single-gene and chromosomal disorders in craniosynostosis. *Pediatr* 2010;126:e391–400.
- 11 Reardon W, Winter RM, Rutland P, Pulley LJ, Jones BM, Malcolm S. Mutations in the fibroblast growth factor receptor 2 gene cause Crouzon syndrome. *Nat Genet* 1994;8:98–103.
- 12 Jabs EW, Li X, Scott AF, Meyers G, Chen W, Eccles M, Mao JI, Charnas LR, Jackson CE, Jaye M. Jackson-Weiss and Crouzon syndromes are allelic with mutations in fibroblast growth factor receptor 2. *Nat Genet* 1994;8:275–9.
- 13 Wilkie AOM, Slaney SF, Oldridge M, Poole MD, Ashworth GJ, Hockley AD, Hayward RD, David DJ, Pulley LJ, Rutland P, Malcolm S, Winter RM, Reardon W. Apert syndrome results from localized mutations of FGFR2 and is allelic with Crouzon syndrome. *Nat Genet* 1995;9:165–72.
- 14 Bellus GA, Gaudenz K, Zackai EH, Clarke LA, Szabo J, Francomano CA, Muenke M. Identical mutations in three different fibroblast growth factor receptor genes in autosomal dominant craniosynostosis syndromes. *Nat Genet* 1996;14:174–6.
- 15 el Ghouzzi V, Le Merrer M, Perrin-Schmitt F, Lajeunie E, Benit P, Renier D, Bourgeois P, Bolcato-Bellemin AL, Munnich A, Bonaventure J. Mutations of the TWIST gene in the Saethre-Chotzen syndrome. *Nat Genet* 1997;15:42–6.
- 16 Howard TD, Paznekas WA, Green ED, Chiang LC, Ma N, Ortiz de Luna RI, Garcia Delgado C, Gonzalez-Ramos M, Kline AD, Jabs EW. Mutations in TWIST, a basic helix-loop-helix transcription factor, in Saethre-Chotzen syndrome. *Nat Genet* 1997;15:36–41.
- 17 Sharma VP, Fenwick AL, Brockop MS, McGowan SJ, Goos JAC, Hoogbeem AJ, Brady AF, Jeelani NO, Lynch SA, Mulliken JB, Murray DJ, Phipps JM, Sweeney E, Tomkins SE, Wilson LC, Bennett S, Cornall RJ, Broxholme J, Kanapin A, Whole-Genome Sequences C, Johnson D, Wall SA, van der Spek PJ, Mathijssen IMJ, Maxson RE, Twigg SRF, Wilkie AOM. Mutations in TCF12, encoding a basic helix-loop-helix partner of TWIST1, are a frequent cause of coronal craniosynostosis. *Nat Genet* 2013;45:304–7.
- 18 Twigg SRF, Vorgia E, McGowan SJ, Peraki I, Fenwick AL, Sharma VP, Allegra M, Zaragoulakis A, Sadighi Akha E, Knight SJ, Lord H, Lester T, Izatt L, Lampe AK, Mohammed SN, Stewart FJ, Verloes A, Wilson LC, Healy C, Sharpe PT, Hammond P, Hughes J, Taylor S, Johnson D, Wall SA, Mavrothalassitis G, Wilkie AOM. Reduced dosage of ERF causes complex craniosynostosis in humans and mice and links ERK1/2 signaling to regulation of osteogenesis. *Nat Genet* 2013;45:308–13.
- 19 Twigg SRF, Kan R, Babbs C, Bochkukova EG, Robertson SP, Wall SA, Morriss-Kay GM, Wilkie AOM. Mutations of ephrin-B1 (EFNB1), a marker of tissue boundary formation, cause craniofrontonasal syndrome. *Proc Natl Acad Sci USA* 2004;101:8652–7.
- 20 Twigg SRF, Hufnagel RB, Miller KA, Zhou Y, McGowan SJ, Taylor J, Craft J, Taylor JC, Santoro SL, Huang T, Hopkin RJ, Brady AF, Clayton-Smith J, Clericuzio CL, Grange DK, Groesser L, Hafner C, Horn D, Temple IK, Dobyns WB, Curry CJ, Jones

Developmental defects

- MC, Wilkie AOM. A recurrent mosaic mutation in SMO, encoding the Hedgehog signal transducer smoothened, is the major cause of Curry-Jones syndrome. *Am J Hum Genet* 2016;98:1256–65.
- 21 Fennell N, Foulds N, Johnson DS, Wilson LC, Wyatt M, Robertson SP, Johnson D, Wall SA, Wilkie AOM. Association of mutations in FLNA with craniosynostosis. *Eur J Hum Genet* 2015;23:1684–8.
- 22 Nieminen P, Morgan NV, Fenwick AL, Parmanen S, Veistinen L, Mikkola ML, van der Spek PJ, Giraud A, Judd L, Arte S, Brueton LA, Wall SA, Mathijssen IMJ, Maher ER, Wilkie AOM, Kreiborg S, Thesleff I. Inactivation of IL11 signaling causes craniosynostosis, delayed tooth eruption, and supernumerary teeth. *Am J Hum Genet* 2011;89:67–81.
- 23 Drmanac R, Sparks AB, Callow MJ, Halpern AL, Burns NL, Kermani BG, Carnevali P, Nazarenko I, Nilsen GB, Yeung G, Dahl F, Fernandez A, Staker B, Pant KP, Baccash J, Borcherting AP, Brownley A, Cedeno R, Chen L, Chernikoff D, Cheung A, Chirita R, Curson B, Ebert JC, Hacker CR, Hartlage R, Hauser B, Huang S, Jiang Y, Karpinchyk V, Koenig M, Kong C, Landers T, Le C, Liu J, McBride CE, Morensoni M, Morey RE, Mutch K, Perazich H, Perry K, Peters BA, Peterson J, Pethiyagoda CL, Pothuraju K, Richter C, Rosenbaum AM, Roy S, Shafra J, Sharanovich U, Shannon KW, Sheppy CG, Sun M, Thakuria JV, Tran A, Vu D, Zaranek AW, Wu X, Drmanac S, Oliphant AR, Banyai WC, Martin B, Ballinger DG, Church GM, Reid CA. Human genome sequencing using unchained base reads on self-assembling DNA nanoarrays. *Science* 2010;327:78–81.
- 24 Langmead B, Salzberg SL. Fast gapped-read alignment with Bowtie 2. *Nat Methods* 2012;9:357–9.
- 25 Li H, Handsaker B, Wysoker A, Fennell T, Ruan J, Homer N, Marth G, Abecasis G, Durbin R. The Sequence Alignment/Map format and SAMtools. *Bioinformatics* 2009;25:2078–9.
- 26 Rimmer A, Phan H, Mathieson IMJ, Iqbal Z, Twigg SRF, Wilkie AOM, McVean G, Lunter G. Integrating mapping-, assembly- and haplotype-based approaches for calling variants in clinical sequencing applications. *Nat Genet* 2014;46:912–18.
- 27 Fu W, O'Connor TD, Jun G, Kang HM, Abecasis G, Leal SM, Gabriel S, Rieder MJ, Altshuler D, Shendure J, Nickerson DA, Bamshad MJ, Akey JM. Analysis of 6,515 exomes reveals the recent origin of most human protein-coding variants. *Nature* 2013;493:216–20.
- 28 Wang K, Li M, Hakonarson H. ANNOVAR: functional annotation of genetic variants from high-throughput sequencing data. *Nuc Acid Res* 2010;38:e164.
- 29 Yeo G, Burge CB. Maximum entropy modeling of short sequence motifs with applications to RNA splicing signals. *J Comput Biol* 2004;11:377–94.
- 30 Landrum MJ, Lee JM, Riley GR, Jang W, Rubinstein WS, Church DM, Maglott DR. ClinVar: public archive of relationships among sequence variation and human phenotype. *Nuc Acid Res* 2014;42:D980–5.
- 31 Stein LD, Mungall C, Shu S, Caudy M, Mangone M, Day A, Nickerson E, Stajich JE, Harris TW, Arva A, Lewis S. The generic genome browser: a building block for a model organism system database. *Genome Res* 2002;12:1599–610.
- 32 Fenwick AL, Kliszczak M, Cooper F, Murray J, Sanchez-Pulido L, Twigg SRF, Goriely A, McGowan SJ, Miller KA, Taylor IB, Logan C, Bozdogan S, Danda S, Dixon J, Elsayed SM, Elsbek E, Gardham A, Hoffer MJ, Koopmans M, McDonald-McGinn DM, Santen GW, Savarirayan R, de Silva D, Vanakker O, Wall SA, Wilson LC, Yuregir OO, Zackai EH, Ponting CP, Jackson AP, Wilkie AOM, Niedzwiedz W, Bicknell LS. Mutations in CDC45, encoding an essential component of the pre-initiation complex, cause Meier-Gorlin syndrome and craniosynostosis. *Am J Hum Genet* 2016;99:125–38.
- 33 Florisson JM, Verkerk AJ, Huigh D, Hoogeboom AJ, Swagemakers SMA, Kremer A, Heijnsman D, Lequin MH, Mathijssen IMJ, van der Spek PJ. Boston type craniosynostosis: report of a second mutation in MSX2. *Am J Med Genet A* 2013;161A:2626–33.
- 34 Janssen A, Hosen MJ, Jeannin P, Coucke PJ, De Paepe A, Vanakker OM. Second family with the Boston-type craniosynostosis syndrome: novel mutation and expansion of the clinical spectrum. *Am J Med Genet A* 2013;161A:2352–7.
- 35 Kempers M, Saleminck S, Spruijt L, Marcelis C, Loeys B. Unusual presentations of thoracic aortic aneurysm in children [abstract]. In: *The Fourth Cardiff Cardiovascular Genetics Symposium "Current trends in diagnosis and therapies"* 2013; Cardiff, UK.
- 36 Schubert S, Zenker M, Rowe SL, Boll S, Klein C, Bollag G, van der Burgt I, Musante L, Kalscheuer V, Wehner LE, Nguyen H, West B, Zhang KY, Sistermans E, Rauch A, Niemeyer CM, Shannon K, Kratz CP. Germline KRAS mutations cause Noonan syndrome. *Nat Genet* 2006;38:331–6.
- 37 Xia F, Bainbridge MN, Tan TY, Wangler MF, Scheuerle AE, Zackai EH, Harr MH, Sutton VR, Nalam RL, Zhu W, Nash M, Ryan MM, Yapito-Lee J, Hunter JV, Deardorff MA, Penney SJ, Beaudet AL, Plon SE, Boerwinkle EA, Lupski JR, Eng CM, Muzny DM, Yang Y, Gibbs RA. De novo truncating mutations in AHD1 in individuals with syndromic expressive language delay, hypotonia, and sleep apnea. *Am J Hum Genet* 2014;94:784–9.
- 38 Wallis D, Lachawan F, Jain M, Der Kaloustian VM, Steiner CE, Moeschler JB, Losken HW, Kaitila I, Cantrell S, Proud VK, Carey JC, Day DW, Lev D, Teebi AS, Robinson LK, Hoyne HE, Al-Torki N, Siegel-Bartelt J, Mulliken JB, Robin NH, Saavedra D, Zackai EH, Muenke M. Additional EFNB1 mutations in craniofrontonasal syndrome. *Am J Med Genet A* 2008;146A:2008–12.
- 39 Woellner C, Gertz EM, Schaffer AA, Lagos M, Perro M, Glocker EO, Pietrogrande MC, Cossu F, Franco JL, Matamoros N, Pietrucha B, Heropolitanska-Pliszka E, Yeganeh M, Moin M, Espanol T, Ehl S, Gennery AR, Abinun M, Breborowicz A, Niehues T, Kilic SS, Junker A, Turvey SE, Plebani A, Sanchez B, Garty BZ, Pignata C, Cancrini C, Litzman J, Sanal O, Baumann U, Bacchetta R, Hsu AP, Davis JN, Hammarstrom L, Davies EG, Eren E, Arkwright PD, Moilanen JS, Viemann D, Khan S, Marodi L, Cant AJ, Freeman AF, Puck JM, Holland SM, Grimbacher B. Mutations in STAT3 and diagnostic guidelines for hyper-IgE syndrome. *J Allergy Clin Immunol* 2010;125:424–32.e8.
- 40 Schepers D, Doyle AJ, Oswald G, Sparks E, Myers L, Willems PJ, Mansour S, Simpson MA, Frysira H, Maat-Kievit A, Van Minkelen R, Hoogeboom JM, Mortier GR, Titheradge H, Brueton L, Starr L, Stark Z, Ockeloen C, Lourenco CM, Blair E, Hobson E, Hurst J, Maystadt I, Destree A, Girisha KM, Miller M, Dietz HC, Loeys B, Van Laer L. The SMAD-binding domain of SKI: a hotspot for de novo mutations causing Shprintzen-Goldberg syndrome. *Eur J Hum Genet* 2015;23:224–8.
- 41 Jacquinet A, Verloes A, Callewaert B, Coremans C, Coucke P, de Paepe A, Kornak U, Lebrun F, Lomet J, Pierard GE, Robinson PN, Symoens S, Van Maldergem L, Debray FG. Neonatal progeroid variant of Marfan syndrome with congenital lipodystrophy results from mutations at the 3' end of FBN1 gene. *Eur J Med Genet* 2014;57:230–4.
- 42 Kosaki K, Takahashi D, Uda T, Kosaki R, Matsumoto M, Ibe S, Isobe T, Tanaka Y, Takahashi T. Molecular pathology of Shprintzen-Goldberg syndrome. *Am J Med Genet* 2006;140A:104–8.
- 43 Sood S, Eldadah ZA, Krause WL, McIntosh I, Dietz HC. Mutation in fibrillin-1 and the Marfanoid-craniosynostosis (Shprintzen-Goldberg) syndrome. *Nat Genet* 1996;12:209–11.
- 44 Addissie YA, Kotecha U, Hart RA, Martinez AF, Kruszka P, Muenke M. Craniosynostosis and Noonan syndrome with KRAS mutations: Expanding the phenotype with a case report and review of the literature. *Am J Med Genet A* 2015;167A:2657–63.
- 45 Ozyilmaz B, Gezdirci A, Ozen M, Kalenderer O. Report of a family with craniofrontonasal syndrome. *Clin Dysmorphol* 2015;24:79–83.
- 46 Yeo GS, Connie Hung CC, Rochford J, Keogh J, Gray J, Sivaramakrishnan S, O'Rahilly S, Farooqi IS. A de novo mutation affecting human TrkB associated with severe obesity and developmental delay. *Nat Neurosci* 2004;7:1187–9.
- 47 Gray J, Yeo G, Hung C, Keogh J, Clayton P, Banerjee K, McAulay A, O'Rahilly S, Farooqi IS. Functional characterization of human NTRK2 mutations identified in patients with severe early-onset obesity. *Int J Obes* 2007;31:359–64.
- 48 Wallis Y, Payne S, McNulty C, Bodmer D, Sistermans E, Robertson K, Moore D, Abbs S, Deans Z, Devereau A. Practice guidelines for the evaluation of pathogenicity and the reporting of sequence variants in clinical molecular genetics. In: *Association for clinical genetic science*, 2013. http://www.acgs.uk.com/media/774853/evaluation_and_reporting_of_sequence_variants_bpgs_june_2013_-_finalpdf.pdf (accessed 15 Jul 2016).
- 49 Jabs EW, Muller U, Li X, Ma L, Luo W, Haworth IS, Klisak I, Sparkes R, Warman ML, Mulliken JB, Snead ML, Maxson R. A mutation in the homeodomain of the human MSX2 gene in a family affected with autosomal dominant craniosynostosis. *Cell* 1993;75:443–50.
- 50 Twigg SRF, Forecki J, Goos JAC, Richardson IC, Hoogeboom AJ, van den Ouweland AM, Swagemakers SMA, Lequin MH, Van Antwerp D, McGowan SJ, Westbury I, Miller KA, Wall SA, van der Spek PJ, Mathijssen IMJ, Pauws E, Merzdorf CS, Wilkie AOM. Gain-of-function mutations in ZIC1 are associated with coronal craniosynostosis and learning disability. *Am J Hum Genet* 2015;97:378–88.
- 51 Greenwood J, Flodman P, Osann K, Boyadjiev SA, Kimonis V. Familial incidence and associated symptoms in a population of individuals with nonsyndromic craniosynostosis. *Genet Med* 2014;16:302–10.



Diagnostic value of exome and whole genome sequencing in craniosynostosis

Kerry A Miller, Stephen R F Twigg, Simon J McGowan, Julie M Phipps, Aimée L Fenwick, David Johnson, Steven A Wall, Peter Noons, Katie E M Rees, Elizabeth A Tidey, Judith Craft, John Taylor, Jenny C Taylor, Jacqueline A C Goos, Sigrid M A Swagemakers, Irene M J Mathijssen, Peter J van der Spek, Helen Lord, Tracy Lester, Noina Abid, Deirdre Cilliers, Jane A Hurst, Jenny E V Morton, Elizabeth Sweeney, Astrid Weber, Louise C Wilson and Andrew O M Wilkie

J Med Genet 2017 54: 260-268 originally published online November 24, 2016

doi: 10.1136/jmedgenet-2016-104215

Updated information and services can be found at:
<http://jmg.bmj.com/content/54/4/260>

These include:

References

This article cites 48 articles, 7 of which you can access for free at:
<http://jmg.bmj.com/content/54/4/260#BIBL>

Open Access

This is an Open Access article distributed in accordance with the terms of the Creative Commons Attribution (CC BY 4.0) license, which permits others to distribute, remix, adapt and build upon this work, for commercial use, provided the original work is properly cited. See:
<http://creativecommons.org/licenses/by/4.0/>

Email alerting service

Receive free email alerts when new articles cite this article. Sign up in the box at the top right corner of the online article.

Topic Collections

Articles on similar topics can be found in the following collections

[Open access](#) (183)
[Calcium and bone](#) (307)
[Molecular genetics](#) (1254)

Notes

To request permissions go to:
<http://group.bmj.com/group/rights-licensing/permissions>

To order reprints go to:
<http://journals.bmj.com/cgi/reprintform>

To subscribe to BMJ go to:
<http://group.bmj.com/subscribe/>