

CASE REPORT

Limb salvage talectomy for 3C Gustilo–Anderson fracture

Hasan Raza Mohammad^{1,2,*} and Anand Pillai¹¹Department of Orthopaedics, University Hospital South Manchester, Manchester, UK, and ²University of Manchester, Manchester, UK

*Correspondence address. Department of Orthopaedics, University Hospital South Manchester, Southmoor Road, Manchester, M23 9LT, UK.
Tel: 07841873244; Fax: 01612916132; E-mail: hasanmohammad@doctors.org.uk

Abstract

Foot fractures vary in severity with complex midfoot fractures having poor morbidity rates and high amputation rates. Complex midfoot fractures are rarely reported since they are uncommon and only treated in specialist centres. Given the important role of the midfoot in foot function, reconstruction is preferable. Soft tissue management on the dorsal aspect of the foot poses further challenges to reconstructive surgeons. We report a case of a 55-year-old woman who sustained an open 3C Gustilo–Anderson fracture that was initially treated with open reduction internal fixation and free flap. She subsequently developed flap and internal fixation failure with osteomyelitis of the talus. We report a good outcome using primary limb shortening with a talectomy, tibio-calcaneal arthrodesis using external fixation and a combination of vancomycin-loaded calcium sulphate and intravenous antibiotics in our patient.

INTRODUCTION

We report a case of a patient who presented with a complex open 3C Gustilo–Anderson fracture who subsequently developed flap failure, failed internal fixation complicated with osteomyelitis of the talus.

Foot fractures are relatively common contributing to 12.3% of all fractures [1]. They vary in severity from minor metatarsal/phalangeal fractures to complicated midfoot and hindfoot injuries. Open fractures are poorly reported since they are rare and usually treated in specialist trauma centres. Reported amputation rates in open midfoot fractures are 30% highlighting their severity, coexisting soft tissue compromise, infection and difficulty covering midfoot injuries with flaps [1]. With the midfoot playing a key role in foot function, reconstruction rather than amputation is preferable. Soft tissue defects of the foot pose further challenges given the specially adapted architecture to facilitate tendon gliding.

CASE REPORT

A 55-year-old woman presented with an open 3C Gustilo–Anderson fracture. Her medical history included rheumatoid arthritis, osteoarthritis, ischaemic heart disease, diabetes mellitus and asthma. Soft tissues were closed using a free flap from the left thigh and a flap from the right lower limb. Bony injury was treated with open reduction internal fixation with screw fixation of the first and third metatarsals into the talus with restoration of the medial and middle columns achieved using cannulated screws. Additional stability was achieved by plate fixation of the medial and lateral columns (Fig. 1). The treatment was deemed successful, and the patient was discharged.

Four months since the initial presentation, she was readmitted due to foot dorsal flap edge failure for which vacuum-assisted closure was unsuccessful (Fig. 2). The patient's C-reactive protein was 63 mg/l with normal white cells. An angiogram revealed complete occlusion of the anterior tibialis and dorsalis pedis arteries.

Received: March 5, 2016. Revised: April 14, 2016. Accepted: April 18, 2016

Published by Oxford University Press and JSCR Publishing Ltd. All rights reserved. © The Author 2016.

This is an Open Access article distributed under the terms of the Creative Commons Attribution Non-Commercial License (<http://creativecommons.org/licenses/by-nc/4.0/>), which permits non-commercial re-use, distribution, and reproduction in any medium, provided the original work is properly cited. For commercial re-use, please contact journals.permissions@oup.com

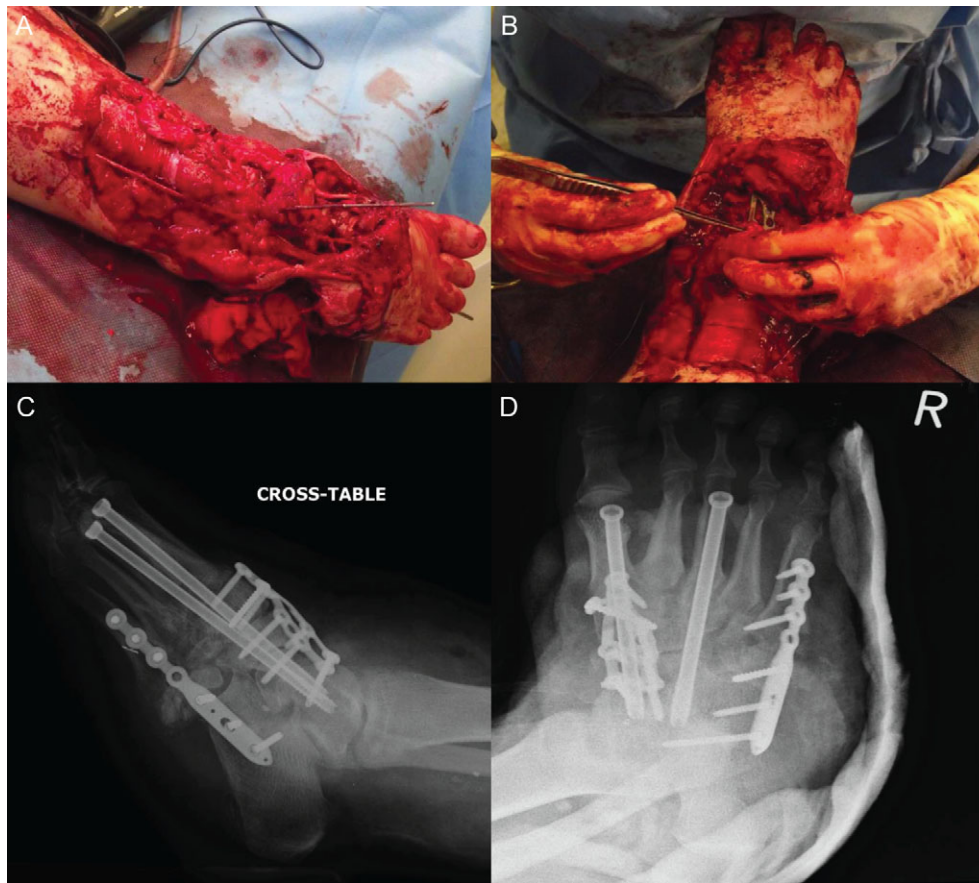

Figure 1: Open 3C Gustilo-Anderson injury. (A and B) Theatre images of open 3C Gustilo-Anderson fracture. (C and D) Radiographs illustrating open reduction internal fixation (ORIF) (screw fixation of the first and third metatarsals into the talus). The ORIF using cannulated screws allowed restoration of the medial and middle columns of the foot. Plate fixation of the medial and lateral column was conducted to achieve additional stability.

Wound debridement demonstrated pus at screw insertion sites with navicular and talar involvement. The patient had inadequate soft tissue coverage, bony osteomyelitis and necrotic bone. Primary limb shortening with a talectomy was conducted to reduce the soft tissue deficit and remove infected and necrotic bone, tibiocalcaneal arthrodesis for joint stability using external fixation, and dead space was treated with calcium sulphate mixed with vancomycin and systemic intravenous and oral antibiotics for osteomyelitis postoperatively (Figs 3 and 4). The wound was closed after the external fixator was applied. Wound swabs and bone samples revealed *Enterococcus faecalis* and *E. raffinosus* and diphtheroids. The patient was treated with intravenous teicoplanin and meropenem with oral stepdown to linezolid and ciprofloxacin.

Eight months since the initial presentation, the patient was taken to the theatre where a large defect in the anterior dorsum of the foot, and the external fixator was adjusted in the foot to allow for exploration and debridement. Secondary reconstruction was performed. The abductor hallucis was identified and the tendon divided distally and mobilized and rotated to fill in the soft tissue medial defect. Calcium sulphate with vancomycin and gentamycin was inserted into the bony defect, and external fixation frame was adjusted back to its original position. The wound was closed using the abductor hallucis and skin graft from the right lateral leg. Postoperatively the patient was put on

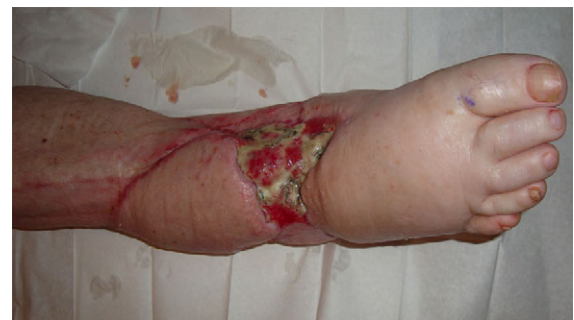

Figure 2: Flap failure on dorsal aspect of foot when patient presented after failed vacuum-assisted closure treatment.

intravenous teicoplanin and meropenem with oral stepdown to linezolid and ciprofloxacin. On discharge once the infection was controlled the patient's CRP was 6.0, white cell count 7.9 and neutrophils 4.0.

After having the external fixation for 8 months in total, it was removed when fusion was deemed adequate on computed tomography imaging (Fig. 5). She was instructed to weight bear while in a plaster of paris cast for 14 days and then a moon boot for 14 days. Two months after this, the patient was mobilizing without issues and was doing well. At 12 months, the patient stated that she is able to mobilize with any mild residual pain controlled with analgesia.

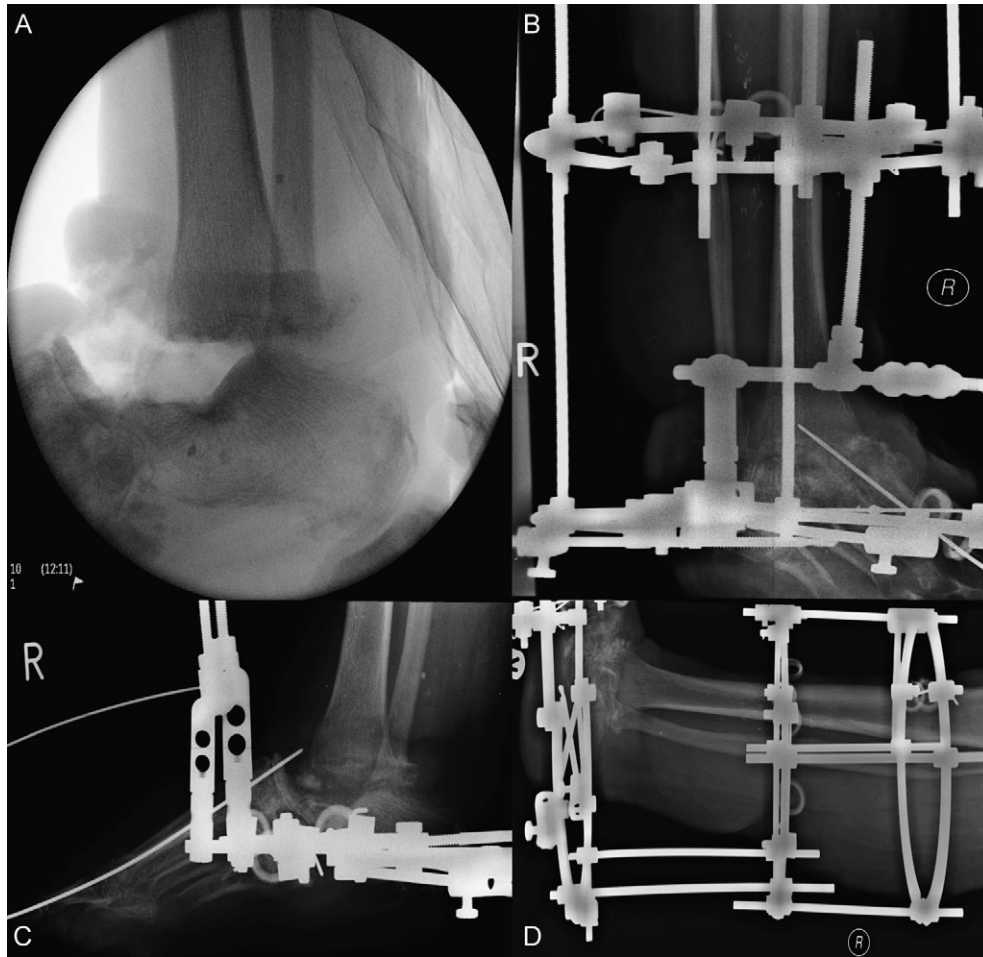

Figure 3: Surgical images of talectomy and external fixation used for tibiocalcaneal arthrodesis. (A) Anterior posterior intraoperative radiograph illustrating talectomy. (B–D) Radiographs showing external fixation in situ.

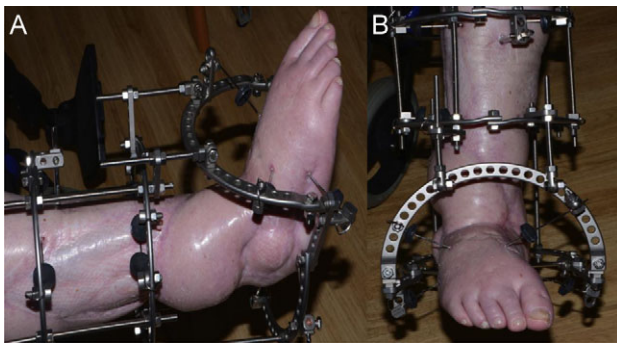

Figure 4: External fixation used to facilitate tibiocalcaneal arthrodesis post talectomy. (A) Lateral view (B) Anterior posterior view.

DISCUSSION

Midfoot injuries with talar infections can often lead to below-knee amputation with the main goals of treatment being to successfully treat the infection and maintain a functional foot. In adults, usually a talectomy is required to eradicate the infection [2, 3]. Talectomy is usually performed with tibiocalcaneal arthrodesis to achieve joint stability [4].

Few reports of the isolated use of external fixation in complex foot injuries exist [5]. Most work focuses predominantly on internal fixation techniques or a combination of internal and

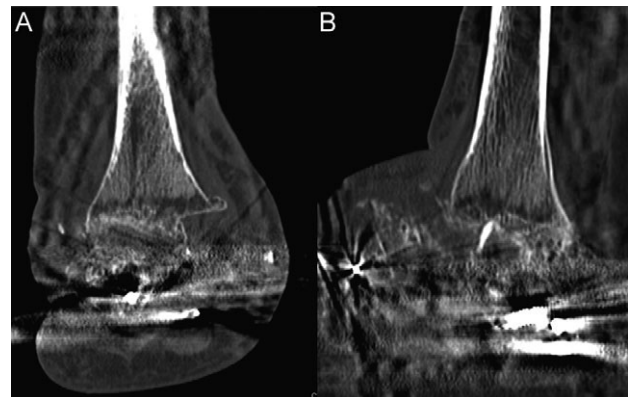

Figure 5: Computed tomography scans illustrating tibiocalcaneal fusion 1 year postoperatively. (A) Anterior-posterior view; (B) Lateral view.

external fixation. Most reports of arthrodesis following talectomy are for patients with Charcot deformities rather than traumatic injuries with osteomyelitis [5]. To successfully treat patients with infected midfoot injuries, biomechanical stability and eradication of the infection is essential.

Calcium sulphate with antibiotics was used intraoperatively in the fusion site with some evidence supporting its use in deep foot infections [6]. Following this, a long course of

intravenous antibiotics was used according to the sensitivities of the microorganisms growing in the region.

Biomechanical multiplanar stability was achieved using case external fixation. External fixation facilitates soft tissue healing, allows earlier weight bearing, closer monitoring of surgical incision sites and postoperative adjustments [5].

There are mixed reports whether external fixation suffices independently in facilitating tibiocalcaneal arthrodesis. Fabian and colleagues [7] concluded that tibiocalcaneal fusion in seven Charcot joint patients using external fixation alone was unlikely to lead to fusion but the fibrous healing was sufficient. Agarwala's group and Dennison's group report full fusion in all of their patients undergoing arthrodesis using external fixation [8, 9].

Our results are in concordance with work of Agarwala and Dennison et al. in that external fixation is sufficient in achieving tibiocalcaneal arthrodesis. There is a need for randomized controlled trials to investigate the most appropriate fixation technique for tibiocalcaneal arthrodesis.

In conclusion, we report a good outcome treating an open 3C Gustilo-Anderson fracture complicated by osteomyelitis, necrosis and inadequate soft tissue coverage. Our management involved a single-staged talectomy to remove the infected bone and tackle the inadequate soft tissue coverage, external fixation for tibiocalcaneal arthrodesis to achieve joint stability and a combination of bone graft antibiotics and a course of intravenous and oral antibiotics postoperatively to deal with the underlying osteomyelitis.

CONFLICT OF INTEREST STATEMENT

None declared.

REFERENCES

1. Court-Brown C, Honeyman C, Bugler K, McQueen M. The spectrum of open fractures of the foot in adults. *Foot Ankle Int* 2013;**34**:323.
2. Mirzayan R, Early SD, Matthys GA, Thordarson DB. Single-stage talectomy and tibiocalcaneal arthrodesis as a salvage of severe, rigid equinovarus deformity. *Foot Ankle Int* 2001;**22**:209–13.
3. Thompson TC. Astraglectomy and the treatment of calcaneovalgus. *J Bone Joint Surg Am* 1939;**21**:627–47.
4. Blair HC. Comminuted fractures and fracture dislocations of the body of the astragalus: operative treatment. *Am J Surg* 1943;**59**:37–43.
5. Kolker D, Wilson MG. Tibiocalcaneal arthrodesis after total talectomy for treatment of osteomyelitis of the talus. *Foot Ank Int* 2004;**25**:861–65.
6. Morley R, Lopez F, Webb F. Calcium sulphate as a drug delivery system in a deep diabetic foot infection. *Foot (Edinb)* 2015:1–5.
7. Fabrin J, Larsen K, Holstein PE. Arthrodesis with external fixation in the unstable or misaligned Charcot ankle in patients with diabetes mellitus. *Int Journal Low Extrem Wounds* 2007;**6**:102–7.
8. Agarwala A, Perry C. The use of dynamic external fixation to obtain tibiocalcaneal fusion after Boyd's amputation. *Am J Orthop* 1998;**27**:213–5.
9. Dennison M, Pool R, Simonis R, Singh B. Tibiocalcaneal fusion for avascular necrosis of the talus. *J Bone Joint Surg Br* 2001;**83**:199–203.