



## Short Report

# Remission of Inflammatory Bowel Disease in Glucose-6-Phosphatase 3 Deficiency by Allogeneic Haematopoietic Stem Cell Transplantation

Chrissy Bolton,<sup>a,\*</sup> Nicola Burch,<sup>b,\*</sup> James Morgan,<sup>b</sup> Beth Harrison,<sup>b</sup> Sumeet Pandey,<sup>a</sup> Alistair T. Pagnamenta,<sup>c,d</sup> Oxford IBD cohort investigators,<sup>¶</sup> Jenny C. Taylor,<sup>c,d</sup> John M. Taylor,<sup>d,e</sup> Judith C. W. Marsh,<sup>f</sup> Victoria Potter,<sup>f</sup> Simon Travis,<sup>a,d</sup> Holm H. Uhlig<sup>a,d,g</sup>

<sup>a</sup>Translational Gastroenterology Unit, NIHR Oxford Biomedical Research Centre, Nuffield Department of Experimental Medicine, University of Oxford, John Radcliffe Hospital, Oxford, UK <sup>b</sup>University Hospitals Coventry and Warwickshire NHS Trust, Coventry, UK <sup>c</sup>Wellcome Centre for Human Genetics, University of Oxford, Oxford, UK <sup>d</sup>Oxford NIHR Biomedical Research Centre, Oxford, UK <sup>e</sup>Oxford Medical Genetics Laboratories, Oxford University Hospitals NHS Foundation Trust, Oxford, UK <sup>f</sup>Department of Haematological Medicine, King's College Hospital/King's College London, London, UK <sup>g</sup>Department of Paediatrics, University of Oxford, John Radcliffe Hospital, Oxford, UK

Corresponding author: Holm H. Uhlig, Translational Gastroenterology Unit, NIHR Oxford Biomedical Research Centre, Nuffield Department of Experimental Medicine and Department of Paediatrics, John Radcliffe Hospital, University of Oxford, Oxford, UK. Tel.: 0044 1865 8 57963; E-mail: [holm.uhlig@ndm.ox.ac.uk](mailto:holm.uhlig@ndm.ox.ac.uk)

\*Joint co-authorship.

<sup>¶</sup>See acknowledgments.

## Abstract

Mendelian disorders in glucose-6-phosphate metabolism can present with inflammatory bowel disease [IBD]. Using whole genome sequencing we identified a homozygous variant in the glucose-6-phosphatase *G6PC3* gene [c.911dupC; p.Q305fs\*82] in an adult patient with congenital neutropenia, lymphopenia and childhood-onset, therapy-refractory Crohn's disease. Because *G6PC3* is expressed in several haematopoietic and non-haematopoietic cells it was unclear whether allogeneic stem cell transplantation [HSCT] would benefit this patient with intestinal inflammation. We show that HSCT resolves *G6PC3*-associated immunodeficiency and the Crohn's disease phenotype. It illustrates how even in adulthood, next-generation sequencing can have a significant impact on clinical practice and healthcare utilization in patients with immunodeficiency and monogenic IBD.

**Key Words:** Exome sequencing; inflammatory bowel disease; genomics; immunodeficiency

## 1. Introduction

Inflammatory bowel disease [IBD] is a chronic inflammatory condition triggered and perpetuated by a breakdown in mucosal

homeostasis.<sup>1</sup> For most patients with IBD, many genetic variants contribute a small risk of developing the disease, in line with a complex polygenic disorder.<sup>2</sup> However in some patients, a single gene has

a dominant impact on the risk of IBD.<sup>1,3</sup> These ‘monogenic’ forms of IBD are often severe and therapy-refractory, with uncommon extra-intestinal manifestations and immunodeficiency.<sup>4,5</sup> One immunodeficiency group is characterized by congenital neutropenia with persistent neutrophil counts under  $0.5 \times 10^9/L$ , leaving patients vulnerable to recurrent or fatal infection.<sup>6,7</sup> Among the 24 identified genes causing congenital neutropenia,<sup>7</sup> WAS, *SLC37A4* and *G6PC3* have been particularly associated with monogenic IBD.<sup>5</sup>

Therapeutic options for patients with congenital neutropenia include granulocyte-colony stimulating factor [G-CSF] to increase neutrophil counts and antimicrobials to manage infection.<sup>8</sup> Whilst these treatments are standard of care to prevent neutropenia and infection, they often do not resolve intestinal inflammation.<sup>9–14</sup>

Allogeneic haematopoietic stem cell transplant [HSCT] is increasingly being used to treat patients with congenital neutropenia and other immune-mediated disorders of monogenic IBD.<sup>15</sup>

However, each condition needs to be evaluated, as the intestinal response to allogeneic HSCT is very variable amongst different causes of monogenic IBD. HSCT cures interleukin-10 (IL10) signalling defects causing IBD.<sup>4</sup> In contrast, it does not improve intestinal inflammation in *TTC7A* deficiency,<sup>16</sup> a disease manifesting with IBD, intestinal atresia and immunodeficiency. Similarly, in NEMO-deficient patients caused by defects in *IKBKG*, HSCT resolves the immunodeficiency but does not cure intestinal inflammation.<sup>17</sup> The indication, concept and prognosis of allogeneic HSCT differs from the autologous HSCT trialled in classical IBD.<sup>18,19</sup>

As *G6PC3* is expressed in the cells of multiple organs and tissues, including non-haematopoietic cells such as epithelial cells and fibroblasts,<sup>20</sup> the outcome of HSCT on intestinal inflammation requires confirmation. We present a patient with congenital neutropenia resulting from bi-allelic variants in the catalytic subunit-3 of glucose-6-phosphatase [*G6PC3*] whose markers of systemic inflammation and symptoms of therapy-resistant Crohn’s disease resolved with HSCT.

## 2. Case Presentation

From 14 months of age the male patient developed recurrent infections. He was diagnosed with congenital neutropenia and treated with G-CSF.

At 10 years of age the patient began losing weight, dropping to the 3<sup>rd</sup> centile on growth charts. By age 13 years, he had developed abdominal pain, diarrhoea and mouth ulcers [Figure 1A]. On colonoscopy he was found to have patchy colonic and terminal ileal inflammation with stricture formation, leading to a diagnosis of Crohn’s disease. Given his immunodeficiency, the intestinal inflammation was managed conservatively with an elemental diet, nasogastric feeding and steroids, which was initially successful.

At 16 years of age, the patient developed intestinal obstruction secondary to a fibrotic stricture and inflammatory mass in his transverse colon [Figure 1B, C]. He required parenteral nutrition and underwent strictureplasties and an extended right-hemicolectomy with ileocaecal resection at 17 years of age. Histological reports confirmed inflammation with lymphocytic infiltration consistent with Crohn’s disease [Figure 1D].

One year post-operatively pain and diarrhoeal symptoms returned, with recurrent neutropenic sepsis. Gastrointestinal inflammation did not resolve with adalimumab (anti-tumour necrosis factor [anti-TNF]) or vedolizumab [alpha-4-beta-7 integrin antagonist] despite dose escalation, adequate therapeutic levels and a lack of anti-biologic antibody detection. Colonoscopy showed a fibrotic stricture

at the ileo-colonic anastomosis. The patient was steroid-, antibiotic- and G-CSF-dependent. Unfortunately, his condition deteriorated, resulting in 25 admissions and >130 blood tests over 2 years for neutropenic sepsis and abdominal pain [Figure 1E–G]. Eventually he was being admitted every 2–3 weeks, with C-reactive protein [CRP] raised over a long period. As a neutrophil-derived protein, faecal calprotectin was not reliable as a marker of intestinal inflammation in this patient with repeat episodes of neutropenia. Peak faecal calprotectin values of 276 mg/kg stool corresponded to intestinal inflammation during times of normal or increased neutrophil counts, whereas normal levels of faecal calprotectin were noted during times of neutropenia [false negative test]. Immunophenotyping revealed a progressive lymphopenia, in particular T cell lymphopenia [ $0.49 \times 10^9/L$ ] with low levels of CD8 cells [ $0.15 \times 10^9/L$ ], NK cells [ $0.02 \times 10^9/L$ ] and high IgG [16.6 g/L].

At 18 years of age, he consented to genomic sequencing. This analysis revealed a rare homozygous c.911dupC; p.Q305fs\*82 alteration in *G6PC3* [NM\_138387.3] within a >5-Mb region of homozygosity [Figure 2]. The parents of this patient are both heterozygous carriers of c.911dupC, without known consanguinity. The same c.911dupC indel/frameshift variant has been described previously in a patient with congenital neutropenia and an atrial septal defect.<sup>21</sup>

With severe pain, neutropenic sepsis and frequent hospitalization, conventional treatment strategies were exhausted and allogeneic HSCT was undertaken. Aged 20 years, in the absence of a matched sibling or matched unrelated donor, he underwent haploidentical HSCT from his father. A reduced intensity conditioning regimen of fludarabine 30 mg/m<sup>2</sup> daily was used from day –6 to –2, cyclophosphamide [CY] 14.5 mg/kg on days –6 and –5, and total body irradiation of 2 Gy on day –1. Post-graft immunosuppression involved high-dose CY 50 mg/kg on days +3 and +4, mycophenolate mofetil [day +5 to +35] and tacrolimus from day +7 continuing for 12 months.<sup>22</sup> Neutrophil and platelet engraftment occurred on days +15 and +17, respectively. At 3 months there was full donor myeloid chimerism [CD15 99%] and mild mixed T-cell chimerism [CD3 92%] with subsequent full donor T-cell chimerism. His post-transplant course was uneventful apart from grade II graft-versus-host disease of the skin that did not require systemic treatment.

Almost immediately the patient’s pain and gastrointestinal symptoms dramatically improved. He weaned off opiate analgesia, his neutropenia and lymphopenia resolved and he has not been hospitalized again in 2.5 years of follow-up. His body mass index increased from a range of 12.5–17.10 pre-transplant to 19.9 and 23.6 in the first and second year, respectively, post-transplant. His CRP reduced from a yearly median of 76 mg/L [interquartile range 17–148 mg/L] pre-transplant to 7 mg/L [6–24 mg/L] post-transplant [Figure 1E]. Intestinal obstructive symptoms resolved and artificial nutrition could be stopped, with no further treatment needed for IBD. Because his clinical symptoms had so markedly improved, the patient did not consent to any further imaging or colonoscopies.

## 3. Discussion

We describe the first case of HSCT-mediated clinical remission of Crohn’s disease in a patient with a pathogenic *G6PC3* gene variant. The patient exhibited congenital neutropenia, lymphopenia, NK cell loss and IBD, which responded to allogeneic HSCT at the age of 20 years.

*G6PC3* is required for glucose homeostasis of cells, where it catalyses the hydrolysis of glucose-6-phosphate [G6P] to glucose

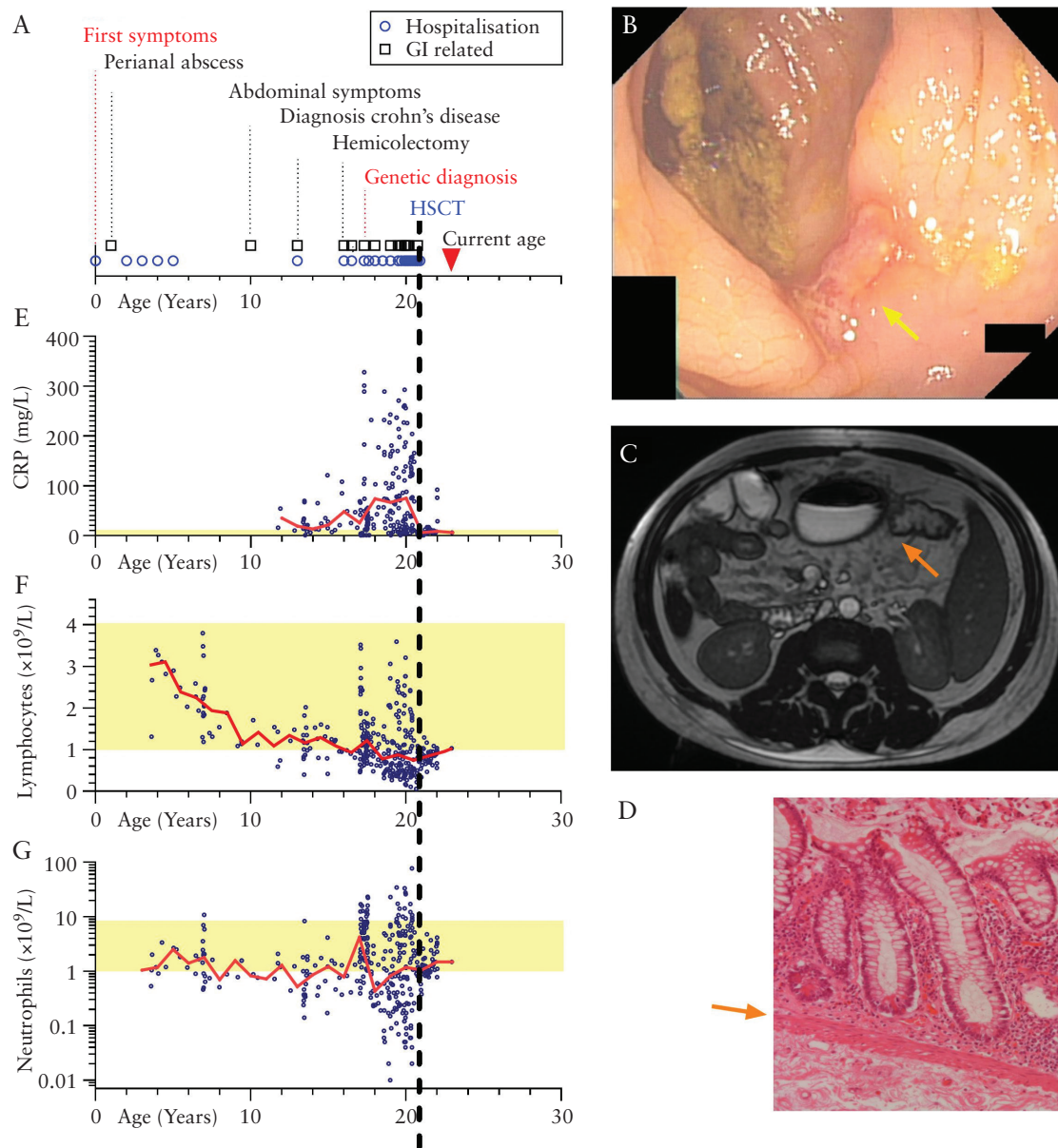

**Figure 1.** Phenotypic characteristics of a G6PC3-deficient patient with IBD. [A] Clinical course of the patient [symptoms, hospitalization, operations]. [B] Colonoscopy imaging of an impassable stricture at the anastomosis of the neo-terminal ileum illustrating deep ulceration [yellow arrow]. [C] Correlated cross-sectional axial magnetic resonance imaging scan showing colonic dilatation proximal to the stricture encountered in B [orange arrow]. [D] Haematoxylin and eosin staining of colonic biopsy showing inflammatory infiltrate. The muscularis mucosae is indicated [orange arrow]. [E–G] Biochemical results over time of CRP [mg/L, E], total lymphocyte count [F] and neutrophil counts [G] per  $10^9/L$ . The normal range [yellow band] and yearly median result [red line] are indicated. The timing of HSCT is illustrated by the dashed black line.

within the endoplasmic reticulum [ER].<sup>23</sup> Although *G6PC3* is expressed ubiquitously,<sup>20</sup> neutropenia is a consistent finding in patients with *G6PC3* deficiency.<sup>24</sup> The related syndrome glycogen storage disorder-1b [GSD-1b] also manifests neutropenia and enterocolitis<sup>24</sup> and is caused by defects affecting the *G6PC3*-coupled glucose-6-phosphate transporter. In both disorders, defective *G6P* metabolism causes an increased propensity towards cellular apoptosis.<sup>25</sup> Granulocytes rely on anaerobic glycolysis for energy generation and are unable to utilize compensatory gluconeogenesis.<sup>24,26</sup> With limited activity of glucose-dependent pathways, NADPH, lactate and ATP substrates are reduced.<sup>23</sup> The effects on energy generation, increased ER stress and impaired superoxide production may contribute to myeloid cell dysfunction.<sup>14,23,27</sup>

IBD-like colitis has been described in at least 8% of patients with *G6PC3* deficiency.<sup>14,24</sup> Patients present with Crohn's-like inflammation, frequent stricture formation and severe oral aphthous ulceration.<sup>12–14,24</sup> Myeloid cells are particularly dependent on *G6PC3*, lacking compensatory alternative phosphatases [Supplementary Figures 1–3]. Hence, colitis in *G6PC3* deficiency is attributed to haematopoietic cell defects, rather than intestinal epithelial or other non-haematopoietic cell defects. Defective antimicrobial activity by the innate immune system is one mechanism proposed to underlie colitis in *G6PC3*-deficient patients. This impairment may arise from the altered survival and function of myeloid-lineage cells seen in *G6PC3* deficiency.<sup>24,27</sup> Neutrophils deficient in *G6PC3* show increased rates of apoptosis and early arrest of maturation.<sup>23,24,27</sup>

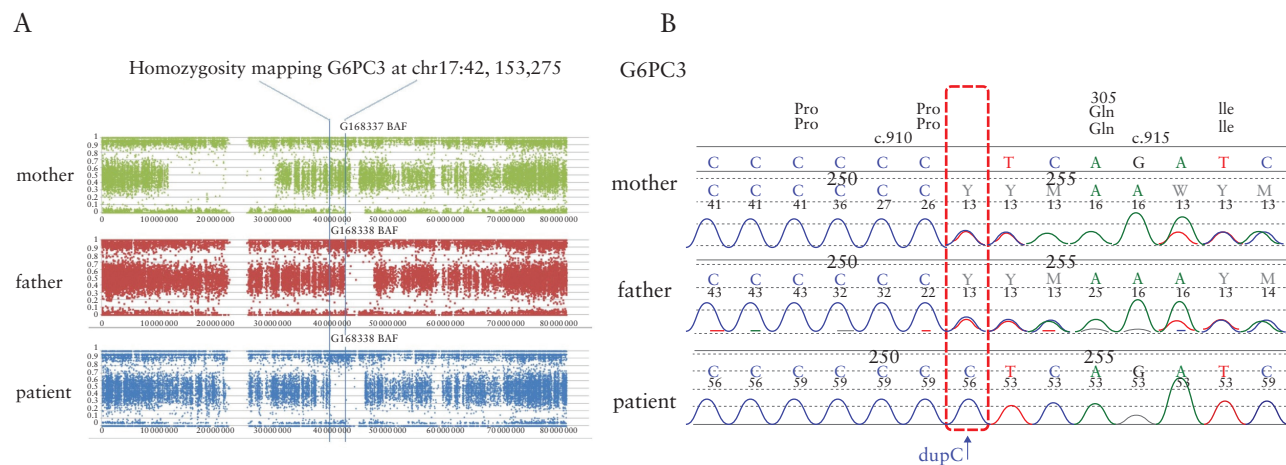

**Figure 2.** Genetic analysis. [A] Allelic ratios shown for the patient and his parents across chromosome 17. The fraction of reads supporting the non-reference base vs the total number of reads at that locus is plotted for 106 316 variants along chromosome 17. This set of variants was chosen because they were high confidence [i.e. annotated with PASS flag by variant caller, single-nucleotide variant not indels, only one non-reference allele and present in single nucleotide polymorphism database] and had coverage between 15 and 100x in all three subjects. The *G6PC3* variant lies in a >5-Mb region of autozygosity in the proband, the distal portion of which is also shared autozygotically in the unaffected father. [B] Sanger sequencing of the patient with homozygous *G6PC3* c.911dupC in comparison to his parents.

*G6PC3*-deficient myeloid cells demonstrate diminished respiratory burst, impaired superoxide production, chemotaxis and phagocytosis,<sup>23,24</sup> which may also contribute to the defective antimicrobial immune response.

Autoinflammation occurring through activation of the inflammasome has also been proposed as a driver of IBD,<sup>14</sup> with *G6PC3*-deficient neutrophils producing significantly increased levels of pro-inflammatory cytokines in response to lipopolysaccharide.<sup>14</sup> As rates of apoptosis in *G6PC3*-deficient neutrophils are consistently enhanced upon TNF- $\alpha$  stimulation,<sup>27</sup> pro-inflammatory states may perpetuate neutropenia. In addition, our case and a number of colitic *G6PC3*-deficient patients exhibited lymphopenia with low levels of recent thymic-emigrant T lymphocytes [CD4+CD31+CD45RA+ T cells].<sup>12</sup> Our patient exhibited 12.1% of CD4+CD31+CD45RA+ T cells [normal range 19.2–60%].

G-CSF is often effective in normalizing neutrophil counts,<sup>27</sup> although in some patients, G-CSF therapy may be unable to control intestinal inflammation or correct neutropenia.<sup>13,15,28</sup> In keeping with the metabolic component of the disease in patients with GSD-1b disease, liver transplant has been trialled to improve metabolic homeostasis and hypoglycaemia.<sup>29</sup> Unexpectedly, neutropenia improved in 64% of transplanted patients in one study,<sup>29</sup> but IBD-related outcomes and the genetic status of the patients were not reported.

Two patients with *G6PC3* deficiency have undergone HSCT for refractory neutropenia.<sup>12,15</sup> The presence or outcome of IBD in these patients is not known [F. Fioredda, pers. comm.]. Whilst the curative potential of HSCT for congenital neutropenia patients is an exciting prospect, it is not undertaken lightly given the potential for adverse effects or mortality. In HSCT of 136 patients with congenital neutropenia, the cumulative incidence of acute graft-versus-host disease was 21%, with 17% transplant-related mortality.<sup>15</sup>

HSCT has been associated with better outcomes in congenital neutropenia when administered at a younger age,<sup>15</sup> but the present case illustrates the clinical benefit of a genetic diagnosis and the life-transforming potential of allogeneic transplantation in adulthood. Further studies are required to evaluate the efficacy and safety of HSCT as a treatment for neutropenia and IBD in *G6PC3* deficiency. This patient illustrates the importance of whole genome sequencing,

where curative precision medicine for immunodeficiency and IBD may be offered on the basis of the molecular diagnosis.

## 4. Materials and Methods

### 4.1. Patient

The patient was recruited to the prospective Oxford IBD Cohort. The study was approved by the local ethics committee [Inflammatory Bowel Disease in Oxford: prospective cohort for outcomes, treatment and predictors. Research Ethics Committee Reference: 09/H1204/30].

### 4.2. Genome sequencing

For whole genome sequencing, parent–child trio samples were prepared using an Illumina TruSeq DNA PCR-free library preparation kit and sequenced using an Illumina HiSeq 2500 device [read length 2 × 100]. Reads were mapped to hg19 and variants were called with Isaac v.2.0.17 [Illumina].

Sanger sequencing for genotype validation was performed using standard techniques.

### 4.3. Variant screening

To prioritize rare IBD-associated variants of clinical significance, 59 genes associated with Mendelian forms of IBD were screened.<sup>5,30</sup> We focused on rare deleterious or potentially deleterious variants that had minor allele frequency < 1% and were consistent with the reported inheritance pattern of the given gene [as previously summarized<sup>30</sup>].

We screened VCF files manually using custom scripts and with VariantStudio v2.2 [Illumina]. We investigated functional variants with transcript ablation, stop gained/lost, stop retained, splice donor/acceptor/region, frameshift, inframe insertion/deletion, initiator codon and missense variants with a PolyPhen-2 and SIFT pathogenicity predictions of ‘possibly damaging/deleterious’ [or greater]. A secondary analysis was performed using Ingenuity Variant Analysis [Qiagen].



## Conflict of Interest

None of the authors have a conflict of interest related to this article. HHU received research support or consultancy fees from Eli Lilly, UCB Pharma, Celgene, Boehringer Ingelheim, Pfizer and AbbVie. SPLT has been adviser to, in receipt of educational or research grants from, or invited lecturer for AbbVie, Amgen, Asahi, Biogen, Boehringer Ingelheim, BMS, Cosmo, Elan, Enterome, Ferring, FPRT Bio, Genentech/Roche, Genzyme, Glenmark, GW Pharmaceuticals, Immunocore, Immunometabolism, Janssen, Johnson & Johnson, Lilly, Merck, Novartis, Novo Nordisk, Ocera, Pfizer, Shire, Santarus, SigmoidPharma, Synthon, Takeda, Tillotts, Topivert, Trino Therapeutics with Wellcome Trust, UCB Pharma, Vertex, VHSquared, Vifor, Warner Chilcott and Zeria. JM has received research funding from Novartis and honoraria from Novartis, Alexion and Jazz.

## Acknowledgments

We thank the patient and the family for participation in this study. Satish Keshav, a driving force for establishing the Oxford IBD cohort, tragically died during the preparation of this manuscript and the loss is felt by all who knew him. We acknowledge the contribution of the IBD cohort study and the BRC Gastrointestinal biobank, which is supported by the NIHR Oxford Biomedical Research Centre [11/YH/0020, 16/YH/0247]. We acknowledge support of the BRC [ST, JCT, ATP, HHU], the Wellcome Trust [090532/Z/09/Z; JCT, ATP], and the Leona M. and Harry B. Helmsley Charitable Trust [HHU]. We acknowledge the contribution of the Oxford IBD Cohort Investigators: Carolina Arancibia, Adam Bailey, Ellie Barnes, Beth Bird-Lieberman, Oliver Brain, Barbara Braden, Jane Collier, James East, Alessandra Geremia, Lucy Howarth, Simon Leedham, Rebecca Palmer, Astor Rodrigues, Alison Simmons and Peter Sullivan. We acknowledge the contribution of the OxClinWGS Consortium for genome sequencing, with assistance from Samantha J. L. Knight, Carme Camps, Niko Popitsch, Melissa M. Pentony, Erika M. Kvikstad, Lukas Lange, Mona Hashim, Steve Harris, Mark Tilley, Dimitris Vavoulis, Pamela Kaisaki, Vassilis Ragoussis and Matteo Ferla at the NIHR Oxford Biomedical Research Centre. We acknowledge the assistance from investigators at the Oxford Molecular Diagnostics Centre: Anna H. Schuh, Helene Dreau, Kate E. Ridout, Pauline Robbe, Pavlos Antoniou, Outi Salminen, Maite Cabes, Laura Lopez, Angela Hamblin and Conrad Smith at the Oxford NHS Regional Molecular Genetics Laboratory. This publication presents independent research commissioned by the Health Innovation Challenge Fund [R6-388 / WT 100127], a parallel funding partnership between the Wellcome Trust and the Department of Health. The views expressed in this publication are those of the authors and not necessarily those of the Wellcome Trust or the Department of Health.

## Author Contributions

NB, CB, ST, BM JM, JCWM, VP and HU contributed to data acquisition. CB, SP, ATP, JCT, JMT and HHU performed data analysis. All authors discussed data and contributed to the manuscript, approving final submission.

## Supplementary Data

Supplementary data are available at ECCO-JCC online.

## References

- Uhlig HH, Powrie F. Translating immunology into therapeutic concepts for inflammatory bowel disease. *Annu Rev Immunol* 2018;**36**:755–81.
- de Lange KM, Moutsianas L, Lee JC, et al. Genome-wide association study implicates immune activation of multiple integrin genes in inflammatory bowel disease. *Nat Genet* 2017;**49**:256–61.
- Sullivan KE, Conrad M, Kelsen JR. Very early-onset inflammatory bowel disease: an integrated approach. *Curr Opin Allergy Clin Immunol* 2018;**18**:459–69.
- Glocker EO, Kotlarz D, Boztug K, et al. Inflammatory bowel disease and mutations affecting the interleukin-10 receptor. *N Engl J Med* 2009;**361**:2033–45.
- Uhlig HH, Schwerdt T, Koletzko S, et al.; COLORES in IBD Study Group and NEOPICS. The diagnostic approach to monogenic very early onset inflammatory bowel disease. *Gastroenterology* 2014;**147**:990–1007.e3.
- Kostmann R. Infantile genetic agranulocytosis; agranulocytosis infantilis hereditaria. *Acta Paediatr Suppl* 1956;**45**:1–78.
- Donadieu J, Beaupain B, Fenneteau O, Bellanné-Chantrelot C. Congenital neutropenia in the era of genomics: classification, diagnosis, and natural history. *Br J Haematol* 2017;**179**:557–74.
- Mehta HM, Malandra M, Corey SJ. G-CSF and GM-CSF in neutropenia. *J Immunol* 2015;**195**:1341–9.
- Skokowa J, Dale DC, Touw IP, et al. Severe congenital neutropenias. *Nat Rev Dis Primers* 2017;**8**:17032.
- Yamaguchi T, Ihara K, Matsumoto T, et al. Inflammatory bowel disease-like colitis in glycogen storage disease type 1b. *Inflamm Bowel Dis* 2001;**7**:128–32.
- Davis MK, Rufo PA, Polyak SF, Weinstein DA. Adalimumab for the treatment of Crohn-like colitis and enteritis in glycogen storage disease type 1b. *J Inherit Metab Dis* 2008;**31**[Suppl 3]:505–9.
- Desplantes C, Fremont ML, Beaupain B, et al. Clinical spectrum and long-term follow-up of 14 cases with G6PC3 mutations from the French severe congenital neutropenia registry. *Orphanet J Rare Dis* 2014;**9**:183.
- Bégin P, Patey N, Mueller P, et al. Inflammatory bowel disease and T cell lymphopenia in G6PC3 deficiency. *J Clin Immunol* 2013;**33**:520–5.
- Mistry A, Scambler T, Parry D, et al. Glucose-6-phosphatase catalytic subunit 3 (G6PC3) deficiency associated with autoinflammatory complications. *Front Immunol* 2017;**8**:1485.
- Fiorredda F, Iacobelli S, van Biezen A, et al.; Severe Aplastic Anemia the Inborn Error, and the Pediatric Disease Working Parties of the European Society for Blood and Bone Marrow Transplantation [EBMT] and Stem Cell Transplant for Immunodeficiencies in Europe [SCETIDE]. Stem cell transplantation in severe congenital neutropenia: an analysis from the European society for blood and marrow transplantation. *Blood* 2015;**126**:1885–92; quiz 1970.
- Jardine S, Dhangani N, Muise AM. TTC7A: steward of intestinal health. *Cell Mol Gastroenterol Hepatol* 2019;**7**:555–70.
- Miot C, Imai K, Imai C, et al. Hematopoietic stem cell transplantation in 29 patients hemizygous for hypomorphic IKBKG/NEMO mutations. *Blood* 2017;**130**:1456–67.
- DiNicola CA, Zand A, Hommes DW. Autologous hematopoietic stem cells for refractory Crohn's disease. *Expert Opin Biol Ther* 2017;**17**:555–64.
- Brierley CK, Castilla-Llorente C, Labopin M, et al. autologous haematopoietic stem cell transplantation for Crohn's disease: a retrospective survey of long-term outcomes from the European society for blood and marrow transplantation. *J Crohns Colitis* 2018;**12**:1097.
- Shieh JJ, Pan CJ, Mansfield BC, Chou JY. A glucose-6-phosphate hydrolase, widely expressed outside the liver, can explain age-dependent resolution of hypoglycemia in glycogen storage disease type Ia. *J Biol Chem* 2003;**278**:47098–103.
- Ghemlas I, Li H, Zlateska B, et al. Improving diagnostic precision, care and syndrome definitions using comprehensive next-generation sequencing for the inherited bone marrow failure syndromes. *J Med Genet* 2015;**52**:575–84.
- Clay J, Kulasekararaj AG, Potter V, et al. Nonmyeloablative peripheral blood haploidentical stem cell transplantation for refractory severe aplastic anemia. *Biol Blood Marrow Transplant* 2014;**20**:1711–6.
- Jun HS, Lee YM, Cheung YY, et al. Lack of glucose recycling between endoplasmic reticulum and cytoplasm underlies cellular dysfunction in glucose-6-phosphatase-beta-deficient neutrophils in a congenital neutropenia syndrome. *Blood* 2010;**116**:2783–92.
- Banka S, Newman WG. A clinical and molecular review of ubiquitous glucose-6-phosphatase deficiency caused by G6PC3 mutations. *Orphanet J Rare Dis* 2013;**8**:84.
- Jun HS, Cheung YY, Lee YM, Mansfield BC, Chou JY. Glucose-6-phosphatase-β, implicated in a congenital neutropenia syndrome, is essential for macrophage energy homeostasis and functionality. *Blood* 2012;**119**:4047–55.

26. Stjernholm RL, Burns CP, Hohnadel JH. Carbohydrate metabolism by leukocytes. *Enzyme* 1972;13:7–31.
27. Boztug K, Appaswamy G, Ashikov A, *et al.* A syndrome with congenital neutropenia and mutations in G6PC3. *N Engl J Med* 2009;360:32–43.
28. Kaya Z, Eğritaş O, Albayrak M, *et al.* Resolution of inflammatory colitis with pegfilgrastim treatment in a case of severe congenital neutropenia due to glucose 6 phosphatase catalytic subunit-3 deficiency. *J Pediatr Hematol Oncol* 2014;36:e316–8.
29. Boers SJ, Visser G, Smit PG, Fuchs SA. Liver transplantation in glycogen storage disease type I. *Orphanet J Rare Dis* 2014;9:47.
30. Quaranta M, Wilson R, Gonçalves Serra E, *et al.* Consequences of identifying XIAP deficiency in an adult patient with inflammatory bowel disease. *Gastroenterology* 2018;155:231–4.