

# Overlapping central and peripheral nervous system syndromes in MOG antibody–associated disorders

Simon Rinaldi, PhD, MRCP, Alexander Davies, PhD, Janev Fehmi, MSc, Heidi N. Beadnall, FRACP, PhD, Justine Wang, FRACP, Todd A. Hardy, FRACP, PhD, Michael H. Barnett, FRACP, PhD, Simon A. Broadley, FRACP, PhD, Patrick Waters, PhD, FRCPATH, Stephen W. Reddel, FRACP, PhD, Sarosh R. Irani, DPhil, FRCP, Fabienne Brilot, PhD, Russell C. Dale, MRCP, PhD,\* and Sudarshini Ramanathan, FRACP, PhD,\* the Australian and New Zealand MOG Study Group

## Correspondence

Dr. Ramanathan  
sudarshini.ramanathan@sydney.edu.au

*Neurol Neuroimmunol Neuroinflamm* 2021;8:e924. doi:10.1212/NXI.0000000000000924

## Abstract

### Objective

Antibodies to myelin oligodendrocyte glycoprotein (MOG) are associated with CNS demyelination inclusive of optic neuritis (ON) and transverse myelitis (TM). To examine whether peripheral nervous system (PNS) involvement is associated with MOG antibody–associated disorders (MOGAD), we performed detailed characterization of an Australasian MOGAD cohort.

### Methods

Using a live cell–based assay, we diagnosed 271 adults with MOGAD (2013–2018) and performed detailed clinical and immunologic characterization on those with likely PNS involvement.

### Results

We identified 19 adults with MOGAD and PNS involvement without prior TM. All patients had CNS involvement including ON (bilateral [ $n = 3$ ], unilateral [ $n = 3$ ], and recurrent [ $n = 7$ ]), a cortical lesion ( $n = 1$ ), meningoencephalitis ( $n = 1$ ), and subsequent TM ( $n = 4$ ). Clinical phenotyping and neurophysiology were consistent with acute inflammatory demyelinating polyneuropathy ( $n = 1$ ), myeloradiculitis ( $n = 3$ ), multifocal motor neuropathy ( $n = 1$ ), brachial neuritis ( $n = 2$ ), migrant sensory neuritis ( $n = 3$ ), and paresthesia and/or radicular limb pain ( $n = 10$ ). Onset MRI spine was consistent with myeloradiculitis with nerve root enhancement in 3/19 and normal in 16/19. Immunotherapy resulted in partial/complete PNS symptom resolution in 12/15 (80%) (steroids and/or IV immunoglobulin  $n = 9$ , rituximab  $n = 2$ , and plasmapheresis  $n = 1$ ). We identified serum antibodies targeting neurofascin 155, contactin-associated protein 2, or GM1 in 4/16 patients with MOGAD PNS compared with 0/30 controls ( $p = 0.01$ ). There was no binding to novel cell surface antigens using an in vitro myelinating sensory neuronal coculture model.

### Conclusions

Myeloradiculitis, combined central and peripheral demyelination syndromes, and inflammatory neuropathies may be associated with MOGAD and may be immunotherapy responsive. We identified a subgroup who may have pathology mediated by coexistent autoantibodies.

\*These authors contributed equally to this work.

From the Inflammatory Neuropathy Group (S. Rinaldi, A.D., J.F.), Nuffield Department of Clinical Neurosciences, John Radcliffe Hospital; University of Oxford; Department of Neurology (S. Rinaldi, S.R.I.), Oxford University Hospitals NHS Foundation Trust, UK; Department of Neurology (H.N.B., M.H.B.), Royal Prince Alfred Hospital, Sydney; Brain and Mind Centre (H.N.B., T.A.H., M.H.B., S.W.R., F.B., R.C.D.), University of Sydney; Department of Neurology (J.W.), St George Hospital, Sydney; Department of Neurology (T.A.H., S.W.R., S. Ramanathan), Concord Repatriation General Hospital, Sydney; Menzies Institute of Health Queensland (S.A.B.), Griffith University; Department of Neurology (S.A.B.), Gold Coast University Hospital, Australia; Autoimmune Neurology Group (P.W., S.R.I., S. Ramanathan), Nuffield Department of Clinical Neuroscience, John Radcliffe Hospital; University of Oxford, UK; Brain Autoimmunity and Clinical Neuroimmunology Groups (F.B., R.C.D., S. Ramanathan), Kids Neuroscience Centre, Kids Research at the Children's Hospital at Westmead, Sydney; Faculty of Medicine and Health (F.B., R.C.D., S. Ramanathan), University of Sydney; School of Medical Sciences (F.B.), Discipline of Applied Medical Science, Faculty of Medicine and Health, University of Sydney, Australia; and TY Nelson Department of Paediatric Neurology (R.C.D.), Children's Hospital at Westmead, Sydney, Australia.

Go to [Neurology.org/NN](https://www.neurology.org/NN) for full disclosures. Funding information is provided at the end of the article.

The Article Processing Charge was funded by the authors.

Australian and New Zealand MOG Study Group members are listed in appendix 2 at the end of the article.

This is an open access article distributed under the terms of the Creative Commons Attribution-NonCommercial-NoDerivatives License 4.0 (CC BY-NC-ND), which permits downloading and sharing the work provided it is properly cited. The work cannot be changed in any way or used commercially without permission from the journal.

## Glossary

**AIDP** = acute inflammatory demyelinating polyneuropathy; **AQP4** = aquaporin 4; **BON** = bilateral optic neuritis; **CNTN1** = contactin 1; **CASPR1** = contactin-associated protein-like 1; **CASPR2** = contactin-associated protein-like 2; **CCPD** = combined central and peripheral demyelination; **CIDP** = chronic inflammatory demyelinating polyneuropathy; **HEK293** = human embryonic kidney 293; **IgG** = immunoglobulin G; **iPSC** = induced pluripotent stem cell; **IVIg** = IV immunoglobulin; **LETM** = longitudinally extensive transverse myelitis; **LGI1** = leucine-rich glioma inactivated 1; **MMN** = multifocal motor neuropathy; **MOG** = myelin oligodendrocyte glycoprotein; **MOGAD** = MOG antibody-associated disorder; **NCS** = nerve conduction study; **NF155** = neurofascin 155; **NF186** = neurofascin 186; **OCB** = oligoclonal band; **ON** = optic neuritis; **PMN** = polymorphonuclear cell; **PNS** = peripheral nervous system; **SFN** = single fiber neuropathy; **SSEP** = somatosensory evoked potential; **TM** = transverse myelitis; **UON** = unilateral optic neuritis.

---

Myelin oligodendrocyte glycoprotein (MOG) is a component of myelin expressed in the CNS on the outer lamellae of myelin.<sup>1,2</sup> The refinement of live cell-based assays that preserve the conformational structure of full-length human MOG has enabled the accurate detection of serum and CSF MOG antibodies to diagnose patients with MOG antibody-associated disorders (MOGAD).<sup>3–6</sup> The classic associations of MOGAD include CNS demyelination manifesting as acute disseminated encephalomyelitis in children and optic neuritis (ON) and transverse myelitis (TM) in children and adults in the absence of the typical radiologic white matter changes seen in MS. However, the clinical spectrum is expanding with increasing clinical experience.<sup>7–9</sup>

Herein, we identified 19 patients with symptoms suggestive of peripheral nervous system (PNS) involvement from a large Australasian cohort of adult patients with MOGAD. We describe the clinical associations of these patients and further identify a subgroup that have coexistent surface-targeting autoantibodies with pathogenic potential.

## Methods

### Study design, patients, and control recruitment

From 2013 to 2018, our laboratory was referred 4,820 adult serum samples for testing for MOG antibodies and identified 271 adults as being seropositive using a live cell-based assay as we have previously described.<sup>5,7</sup> We undertook systematic questioning of 62 clinicians from 35 tertiary referral centers within the Australian and New Zealand MOG Study Group regarding these 271 seropositive adult patients to identify those who had prominent sensory and motor symptoms consistent with PNS involvement. Patients presenting with symptoms attributed to PNS involvement who had prior TM, which was either radiologically confirmed or clinically suspected (due to the presence of sphincter dysfunction, a sensory level, Lhermitte phenomenon, spasticity, hyperreflexia, or a positive Babinski response on neurologic examination), were excluded, as preexisting myelitis may confound interpretation of pain and sensory changes.

We identified 19 patients (15 female [79%], median age at onset 34 years, range 9–68 years) from 271 adults with MOGAD who fulfilled our inclusion criteria and undertook detailed clinical characterization from clinical records and review of neurophysiologic, radiologic, and serologic results in collaboration with their treating clinicians. All patients were adults at the time of first detecting MOG antibody seropositivity, but 2/19 patients had clinical onset of demyelination in childhood, with clinical phenotypes consistent with MOGAD. None of these patients fulfilled the revised 2017 McDonald criteria for MS.<sup>10</sup> All patients' clinical notes and correspondence were available for review, and documentation of physical examination findings was used to calculate the Sensory Functions System Score (SFSS) as a component of the Expanded Disability Status Scale to quantify sensory dysfunction before and following therapy.

We additionally selected the following age- and sex-matched control groups (23 female [77%], median age 38, range 20–69 years): patients with MOGAD without any PNS involvement ( $n = 10$ ), other neurologic diseases ( $n = 10$ ), and healthy controls ( $n = 10$ ).

### Standard protocol approvals, registrations, and patient consents

Ethics approval for this study was granted by the Sydney Children's Hospitals Network Human Ethics Committee and affiliated sites (12/SCHN/395, SSA/13/WMEAD/53, SSA/13/CRGH/257, and SSA/13/RPAH/599) and the University of Oxford (14/SC/0280, REC16/YH/0013). Informed consent was obtained from all patients and controls.

### Assays for the detection of serum antibodies implicated in peripheral neuropathies

Antigen-specific live cell-based assays were performed on patient and control sera for the following antigens as previously described<sup>6,11</sup> and as used in the diagnostic laboratory service provided by the Inflammatory Neuropathy and Autoimmune Neurology Groups in Oxford: neurofascin (NF) 155, NF186, contactin 1 (CNTN1), contactin-associated protein-like 1 (CASPR1), CASPR2, and leucine-rich glioma inactivated 1 (LGI1). Samples that were identified as seropositive were titrated to identify end-point dilutions. ELISAs were performed for the detection of ganglioside antibodies

GM1, GQ1b, and sulfatide antibodies, as previously described.<sup>12</sup>

### Detection of human sera immunoglobulin G binding to human induced pluripotent stem cell (iPSC)-derived sensory neuronal cultures myelinated with rat Schwann cells

Myelinating cocultures of human iPSC-derived sensory neurons and rat Schwann cells were generated using a previously published method<sup>13,14</sup> to identify binding to potential cell surface myelin antigens.

### Statistical analysis

Statistics and figures were generated using Prism software version 8.0 (GraphPad Software, La Jolla, CA).

### Data availability

Qualified investigators may request access to anonymized data relevant to this study, pending appropriate institutional review board approvals.

## Results

### Clinical phenotyping

Sixteen of 19 patients in the MOGAD PNS cohort had a relapsing clinical course when taking into account both central and peripheral manifestations of their neurologic disease. Three of 19 had a monophasic presentation with concurrent CNS and PNS involvement, 11/19 had CNS demyelination as the initial presentation, and 5/19 had PNS involvement as the initial presentation. The clinical and immunologic characterization of the MOGAD PNS cohort is summarized in table 1 and detailed in supplementary e-table 1, [links.lww.com/NXI/A352](https://links.lww.com/NXI/A352).

All patients with MOGAD had CNS involvement during their disease course. This included monophasic bilateral ON (BON,  $n = 3$ ), monophasic unilateral ON (UON,  $n = 3$ ), recurrent ON (either BON or UON or a combination of these phenotypes,  $n = 7$ ); a large cortical lesion ( $n = 1$ ), and a meningoencephalitic presentation ( $n = 1$ ). Two patients had longitudinally extensive transverse myelitis (LETM) concurrent with neurophysiologically confirmed PNS involvement. Two patients developed TM some years following the onset of their PNS manifestations. None of the patients had identified cranial neuropathies. These 19 patients had a total of 47 episodes consistent with CNS demyelination (figure 1A). Overall, ON was the most frequent CNS phenotype, making up 39/47 (83%) episodes.

### Serologic and CSF analyses

Serum and/or CSF antibodies targeting aquaporin 4 antibodies were tested in 13/19 patients and were negative. Screening for other autoimmune, infectious, and granulomatous etiologies was performed in the majority of patients (supplementary e-table 1, [links.lww.com/NXI/A352](https://links.lww.com/NXI/A352)). CSF analyses was undertaken in 13/19 patients and revealed a

mononuclear lymphocytic pleocytosis in 4/13, an elevated protein level in 4/13, and intrathecal oligoclonal bands in 3/13. The highest CSF protein levels were present in the 3 patients with LETM + acute inflammatory demyelinating polyneuropathy (AIDP) ( $n = 1$ , 3.95 g/L) and myeloradiculitis ( $n = 2$ —0.68 g/L and 2 g/L). Six of 13 patients had unremarkable CSF analyses.

### Neurophysiologic and radiologic characterization

Neurophysiologic investigations were available in 16/19 patients including nerve conduction studies (NCSs) and EMG alone (7/16), somatosensory evoked potentials (SSEPs) alone (4/16), and both NCS/EMG and evoked potentials (5/16) (table 1, supplementary e-table 1, [links.lww.com/NXI/A352](https://links.lww.com/NXI/A352)). In 7 patients, neurophysiology was consistent with a final diagnosis of AIDP ( $n = 1$ ), multifocal motor neuropathy (MMN,  $n = 1$ ; figure 1B), an axonal sensorimotor neuropathy ( $n = 1$ ), myeloradiculitis ( $n = 2$ ), and brachial neuritis ( $n = 2$ ). In 1 patient with distal limb and radicular pain/paresthesia (patient 15), despite repeated MRI not indicative of TM and no clinical features of myelitis, the lower limb SSEPs 2 years after PNS symptom onset were consistent with a spinal cord lesion with follow-up SSEPs being within normal limits.

MR spinal imaging was available in all patients and was normal at onset of PNS symptoms in 16/19 patients and abnormal in 3/19. Of the 3 with abnormal MRIs, patient 1 had concurrent LETM with diffusely enhancing nerve roots and neurophysiologically confirmed AIDP. Patient 2 had a swollen thoracolumbar spinal cord with involvement of the conus and diffusely enhancing spinal nerve roots (figure 1, C and D). Patient 3 had enhancement of the cauda equina nerve roots only (figure 1E) and no spinal involvement on onset MRI, but developed an asymptomatic C2 lesion on follow-up, which subsequently resolved. In 3 patients (patients 8, 18, and 19), spinal MRI at PNS symptom onset and follow-up was repeatedly negative, except for a single time point (54, 33, and 82 months postonset of PNS symptoms, respectively), which revealed a spinal lesion consistent with short TM that resolved on subsequent imaging.

### Characterization of PNS syndrome

The classification of PNS syndromes in this cohort is summarized in figure 1F. The PNS manifestations of 6/19 patients were diagnosed as AIDP ( $n = 1$ ), myeloradiculitis ( $n = 2$ ), MMN ( $n = 1$ ), and brachial neuritis ( $n = 2$ ). The remaining 13/19 patients had PNS manifestations, which were more difficult to characterize. These included prominent distal limb pain and paresthesia in 5 patients, limb pain and paresthesia in a radicular pattern in 3, a combination of distal pain/paresthesia and radicular involvement in 2, and a possible migrant sensory neuritis (Wartenberg neuritis) in 3 patients. One of the patients with distal lower limb pain/paresthesia had neurophysiology consistent with an axonal sensorimotor neuropathy.

**Table 1** Summary of the clinical and serologic characterization of the MOGAD PNS cohort

Patient age, sex, course, and follow-up	Chronology and clinical characterization of CNS and PNS episodes (time post onset) <sup>a</sup>	MRI spine abnormalities	Neurophysiology	Response of PNS symptoms to immunotherapy (change in SFSS) <sup>b</sup>	PNS antibodies
<b>Patient 1, 9 yo F</b> Monophasic, 104 m	1: CNS + PNS (LETM + myeloradiculitis + AIDP)	T3-T10, conus, nerve roots + CE	NCS—AIDP	Partial resolution with steroids + IVIg; SFSS 5 to 4	Serum not available
<b>Patient 2, 31 yo F</b> Monophasic, 21 m	1: CNS + PNS (LETM + myeloradiculitis)	T8-conus, nerve roots + CE	SSEPs—myelopathy	Complete resolution with steroids; SFSS 4 to 0	Serum not available
<b>Patient 3, 34 yo M</b> Monophasic, 12 m	1: CNS + PNS (meningoencephalitis + myeloradiculitis)	Lepmen + c.equina + CE; C2+S1 (2 m)	NCS—proximal nerve/nerve root	Complete resolution with steroids + IVIg; SFSS 3 to 0	Negative
<b>Patient 4, 26 yo F</b> Relapsing, 69 m	1: PNS—MMN; 2: CNS—R UON (30 m)	Normal	NCS—R median conduction block	Complete resolution with IVIg; SFSS 2 to 0	Negative
<b>Patient 5, 29 yo F</b> Relapsing, 384 m	1: CNS—RON, brainstem; 2: PNS—bilateral LL pain/paraesthesia (30 y)	Normal	NCS—axonal sensorimotor	Partial resolution with rituximab; SFSS 3 to 2	NF155 Ab positive
<b>Patient 6, 54 yo F</b> Relapsing, 57 m	1: CNS—BON; 2: PNS—L brachial neuritis (23 m)	Normal	NCS—left brachial neuritis	Spontaneous recovery; SFSS 3 to 0	Negative
<b>Patient 7, 58 yo M</b> Relapsing, 126 m	1: PNS—L brachial neuritis; 2: CNS—LETM (72 m)	T6-T10 + CE	NCS—left brachial neuritis	Partial resolution with steroids; SFSS 3 to 2	GM1 Ab positive
<b>Patient 8, 30 yo F</b> Relapsing, 86 m	1: CNS—2× R UON; 2: PNS—bilateral UL/LL + facial pain/paresthesia (48 m)	Normal initially, T1-2 (54 m)	Normal NCS and SSEPs	Steroid responsive sensory episodes and spontaneous resolution; SFSS 3 to 1	CASPR2 Ab positive
<b>Patient 9, 13 yo F</b> Relapsing, 108 m	1: CNS—4× UON; 2: PNS—bilateral UL/LL pain/paresthesia (60 m)	Normal	Normal NCS	Unresponsive to steroids or MMF. Partial response with RTX; SFSS 3 to 2	Negative
<b>Patient 10, 26 yo F</b> Relapsing, 128 m	1: CNS—RON (BON ×3, UON ×5); 2: PNS—bilateral UL/LL pain/paresthesia (8 m)	Normal	Normal NCS and SSEPs	Steroid responsive sensory episodes and spontaneous resolution; SFSS 3 to 1	Negative
<b>Patient 11, 36 yo F</b> Relapsing, 9 m	1: PNS—bilateral UL/LL pain/paresthesia; 2: CNS—UON (6 m)	Normal	Not available	No immunotherapy trialed; SFSS 2	Negative
<b>Patient 12, 45 yo F</b> Relapsing, 68 m	1: CNS—RON (BON ×2, UON); 2: PNS—bilateral LL radicular pain/paresthesia (12 m)	Normal	Normal SSEPs	Unresponsive to MMF; SFSS remained 2	Negative
<b>Patient 13, 51 yo F</b> Relapsing, 84 m	1: CNS—BON; 2: PNS—L LL radicular pain/paresthesia (24 m)	Normal	Not done	Steroid responsive sensory episodes and spontaneous resolution; SFSS 2 to 1	Negative
<b>Patient 14, 68 yo F</b> Relapsing, 35 m	1: CNS—L UON; 2: PNS—L UL/LL radicular pain/paresthesia (7 m)	Normal	Not done	No immunotherapy trialed. E4 spontaneously resolved; SFSS 1	Serum not available
<b>Patient 15, 19 yo M</b> Relapsing, 134 m	1: CNS—RON (UON ×6); 2: PNS—bilateral LL radicular pain + distal pain/paresthesia (54 m)	Normal	LL SSEPs—central to lumbar entry zone	Unresponsive to prednisone, MMF, RTX, and PLEX; SFSS remained 3	Negative
<b>Patient 16, 36 yo F</b> Relapsing, 100 m	1: CNS first—BON ×3; 2: PNS—L LL radicular pain; bilateral LL pain/paresthesia (18 m)	Normal	Normal NCS	Response to PLEX; SFSS 2 to 1	Negative
<b>Patient 17, 31 yo F</b> Relapsing, 75 m	1: PNS—migrant sensory neuritis; 2: CNS—large right cortical lesion (49 m)	Normal	Normal SSEPs and NCS	No immunotherapy trialed; SFSS 1	GM1Ab positive
<b>Patient 18, 39 yo M</b> Relapsing, 35 m	1: PNS—migrant sensory neuritis; 2: CNS—short TM (33 m)	Normal initially, C1 (33 m)	Normal NCS	Unresponsive to steroids and MMF; SFSS remained 1	Negative
<b>Patient 19, 49 yo F</b> Relapsing, 180 m	1: CNS—UON ×4; short TM; 2: PNS—migrant sensory neuritis (27 m)	Normal initially, C5 (82 m)	Normal NCS/SSEPs	Steroid-responsive sensory episodes and spontaneous resolution; SFSS 2 to 1	Negative

Abbreviations: Ab = antibody; AIDP = acute inflammatory demyelinating polyneuropathy; BON = bilateral optic neuritis; CASPR2 = contactin-associated protein-like 2; C = cervical; +CE = with contrast enhancement; c.equina = cauda equina; GM1 = ganglioside epitope; H1N1 = an influenza A virus subtype; IVIg = IV immunoglobulin; L = left; Lepmen = leptomeningeal; LETM = longitudinally extensive transverse myelitis; LL = lower limb; MMF = mycophenolate; MOGAD = myelin oligodendrocyte glycoprotein antibody-associated disorder; monos = mononuclear cells; NCS = nerve conduction study; NF155 = neurofascin 155; PLEX = plasma exchange; PNS = peripheral nervous system; R = right; RTX = rituximab; SFSS = Sensory Functions System Score (a component of the Expanded Disability Status Scale); SSEP = somatosensory evoked potentials; T = thoracic; TM = transverse myelitis; UL = upper limb; UON = unilateral optic neuritis.

<sup>a</sup> The chronology of first CNS and PNS presentations is annotated as first (1) or second (2) with the interval between these events stated in brackets [in months (m) or years (y)].

<sup>b</sup> The Sensory Functions System Scores are documented to represent the changes from preimmunotherapy to postimmunotherapy.



**Figure 1** The clinical, neurophysiological, and radiological characterization of PNS involvement in MOGAD

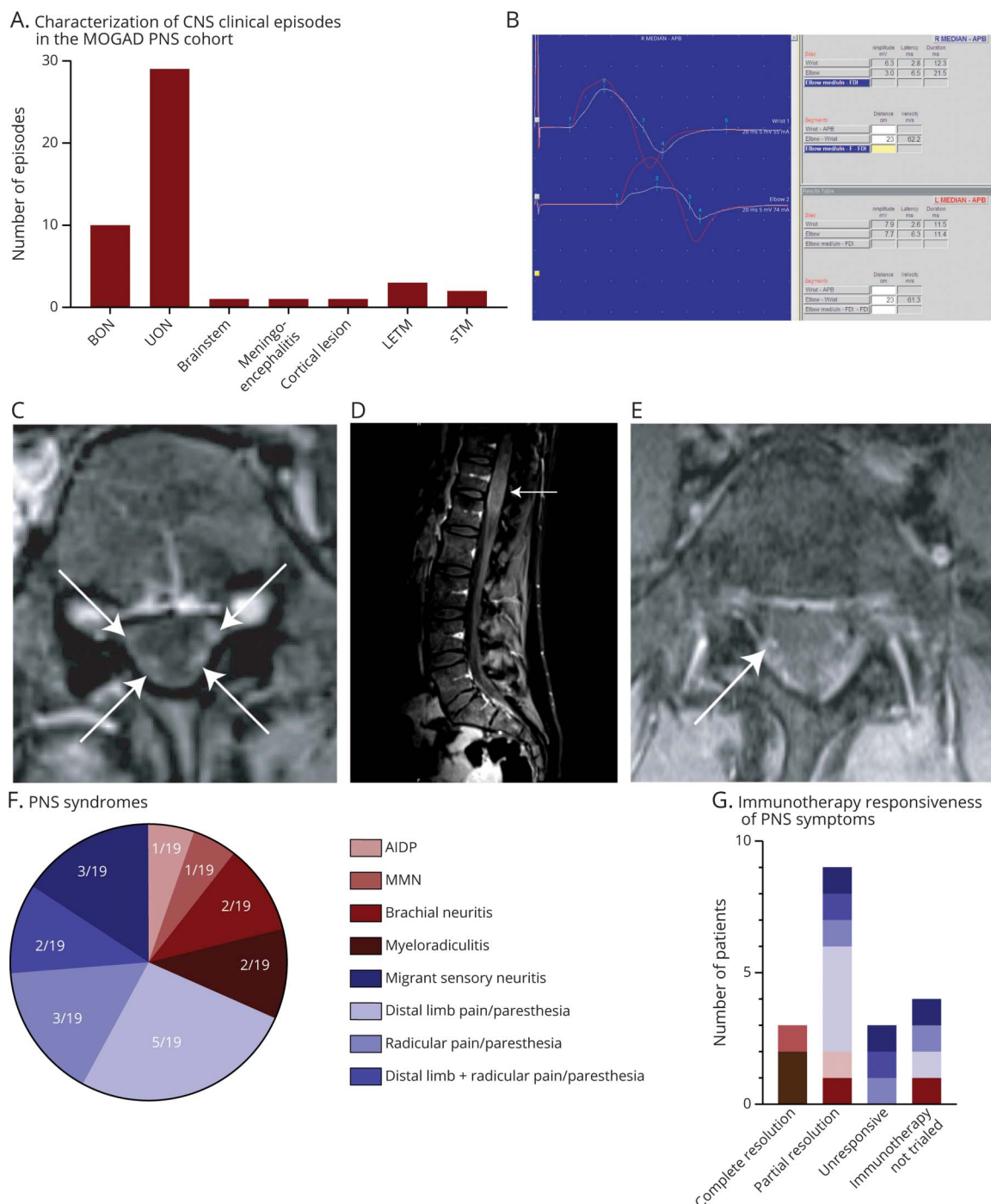

(A) Clinical phenotyping of the number of CNS episodes in patients in this cohort. ON, inclusive of both BON and UON presentations, was the most frequent clinical phenotype, making up 39/47 (83%) episodes. (B) The right median nerve motor response (white) is smaller than the left (red) with a further reduction of amplitude at the elbow and with reduced persistence of median nerve F wave responses. These findings are consistent with right median neuropathy with conduction block at the elbow in a patient diagnosed with MMN. (C) Axial T1-weighted MRI with gadolinium showing enhancement of dorsal and ventral nerve roots (white arrows). (D) Sagittal T1-weighted MRI with gadolinium showing expansion of the conus (white arrow). (E) Axial fat-suppressed T1 with gadolinium showing enhancement of intradural right S1 nerve root (white arrow). (F) Proportion of the PNS syndromes identified in this cohort of patients with MOGAD. (G) A summary of the immunotherapy responsiveness of particular PNS syndromes—complete resolution occurred in 3/15 patients in whom immunotherapy was trialed (2 with myeloradiculitis and 1 with multifocal motor neuropathy), with 9/15 having only partial resolution and 3/15 being unresponsive to immunotherapy. AIDP = acute inflammatory demyelinating polyneuropathy; BON = bilateral optic neuritis; CIDP = chronic inflammatory demyelinating polyneuropathy; LETM = longitudinally extensive transverse myelitis; MMN = multifocal motor neuropathy; MOG = myelin oligodendrocyte glycoprotein; ON = optic neuritis; PNS = peripheral nervous system; sTM = short transverse myelitis; UON = unilateral optic neuritis.

There was no significant difference in mean age at onset between the patients who had confirmed diagnoses of AIDP, myeloradiculitis, MMN, or brachial neuritis (35 years) compared with those with distal limb pain/paresthesia and/or radicular pain (36 years). None of the patients in this cohort had concomitant diabetes mellitus.

### Immunotherapy responsiveness and outcomes

The treatment of the CNS manifestations of MOGAD is detailed in supplementary e-table 1, [links.lww.com/NXI/A352](https://links.lww.com/NXI/A352). Immunotherapy was trialed for the treatment of the PNS syndromes in 15/19 patients with documented symptomatic improvement in 12/15 (80%) treated with steroids plus IV immunoglobulin (IVIg) (n = 2), steroids alone (n = 6), IVIg (n = 1), rituximab (n = 2), and plasmapheresis (n = 1). Patient responses to immunotherapy ranged from complete resolution (3/15) and partial resolution (9/15) to unresponsive (3/15) according to patient and clinician reports (figure 1G). Sensory Functions System Scores in the 15 patients in whom immunotherapy was trialed were significantly higher preimmunotherapy (mean 2.7, median 3, range 1–5) compared with postimmunotherapy (mean 1.4, median 1, range 0–4) ( $p = 0.0004$ ) (table 1, supplementary e-table 1, [links.lww.com/NXI/A352](https://links.lww.com/NXI/A352)).

Five patients reported recurrence of PNS symptoms with tapering off prednisone (n = 3), 6 months after rituximab infusion (n = 1), and repeatedly at 3 weeks following scheduled monthly plasmapheresis (n = 1). Complete resolution following immunotherapy occurred in 3 patients who had either myeloradiculitis (n = 2) or MMN (n = 1), with the patients with paresthesia and/or radicular pain either demonstrating a partial response or no response following immunotherapy. Targeted treatment for neuropathic pain was documented as being trialed and partially successful in 1 patient and unsuccessful in 4/19 patients (supplementary e-table 1, [links.lww.com/NXI/A352](https://links.lww.com/NXI/A352)).

### Evaluation of antibody-associated peripheral neuropathies

Serum collected within 6 months of the onset of PNS symptoms was available in 16/19 patients, with 7 patients having serial samples available. In patients who had a first presentation with PNS manifestations, serum samples collected at the onset of peripheral symptoms for other diagnostic tests were available to test retrospectively. A total of 26 serum samples (all of which were MOG antibody seropositive) from this cohort were tested for antibodies associated with peripheral neuropathies (table 1, supplementary e-table 1, [links.lww.com/NXI/A352](https://links.lww.com/NXI/A352) appendix e-1, [links.lww.com/NXI/A353](https://links.lww.com/NXI/A353)). Antibodies associated with peripheral autoantibody-mediated neuropathies were identified in 4/16 patients with MOGAD PNS and 0/30 controls ( $p = 0.01$ ).

Patient 5 had a nerve conduction study consistent with an axonal sensorimotor neuropathy 1 year after the onset of

her bilateral ascending foot pain/paresthesia and was seropositive for NF155 antibodies to an end-point dilution of 1:6,400 (figure 2A). Live cell-based assays analyzed by microscopy identified serum binding for total immunoglobulin G (IgG) and IgG1, IgG2, and IgG4 subclasses. This patient had initial improvement in her neuropathic symptoms following the institution of rituximab; however, her clinical response subsequently plateaued despite maintaining B-cell depletion with rituximab. Patient 8 was positive for CASPR2 antibodies in 3 serial samples taken during relapsing sensory episodes, up to end-point dilutions of 1:3,200, 1:3,200, and 1:12,800, respectively (figure 2B). She experienced pain and paresthesia starting in the feet, initially intermittent, followed by similar symptoms in the hands, in combination with additional radicular limb pain and atypical facial pain in the absence of MRI changes in the spine at onset and for over 4 years of radiologic follow-up with recurrent symptoms of pain. During exacerbations of pain on 3 occasions, she reported a marked reduction in symptoms following commencement of steroids. At 54 months postonset, and while asymptomatic, she was noted to have increased T1/2 signal on her MRI, which resolved on subsequent imaging. Two patients had low titer GM1 IgM antibodies. Patient 7 (brachial neuritis) was positive at a dilution of 1:100; however, sample exhaustion did not permit further end-point titrations. This patient had partial resolution of his symptoms with steroids, although residual deficits remain. Patient 17 (migrating sensory neuritis) was positive for GM1 IgM antibodies to an end-point dilution of 1:200. This patient was never trialed on immunotherapy.

None of the 16 patients with MOGAD PNS or 30 controls were positive for NF186, CNTN1, CASPR1, LGI1, GQ1b, or sulfatide antibodies. In addition, none of the patient or control sera revealed discernible IgG binding in myelinated sensory neuron cocultures in comparison to positive controls (figure 2C).

### Discussion

In our collective clinical experience, we have noted challenging sensory symptoms in a subgroup of patients with MOGAD suggestive of PNS involvement, prompting a structured evaluation of this phenomenon. Herein, we highlight the association of myeloradiculitis and combined central and peripheral demyelination (CCPD) in MOGAD, the immunotherapy responsiveness of many patients, and identify a subgroup who may have a coexisting antibody-mediated neuropathy.

We previously identified the presence of prominent ventral and dorsal nerve root enhancement in a series of children with MOGAD,<sup>15</sup> which has been corroborated in 2 recent case reports.<sup>16,17</sup> The first 3 patients in this MOGAD PNS cohort demonstrated diffusely swollen and enhancing nerve roots.

## Figure 2 Antibody-associated peripheral nerve involvement

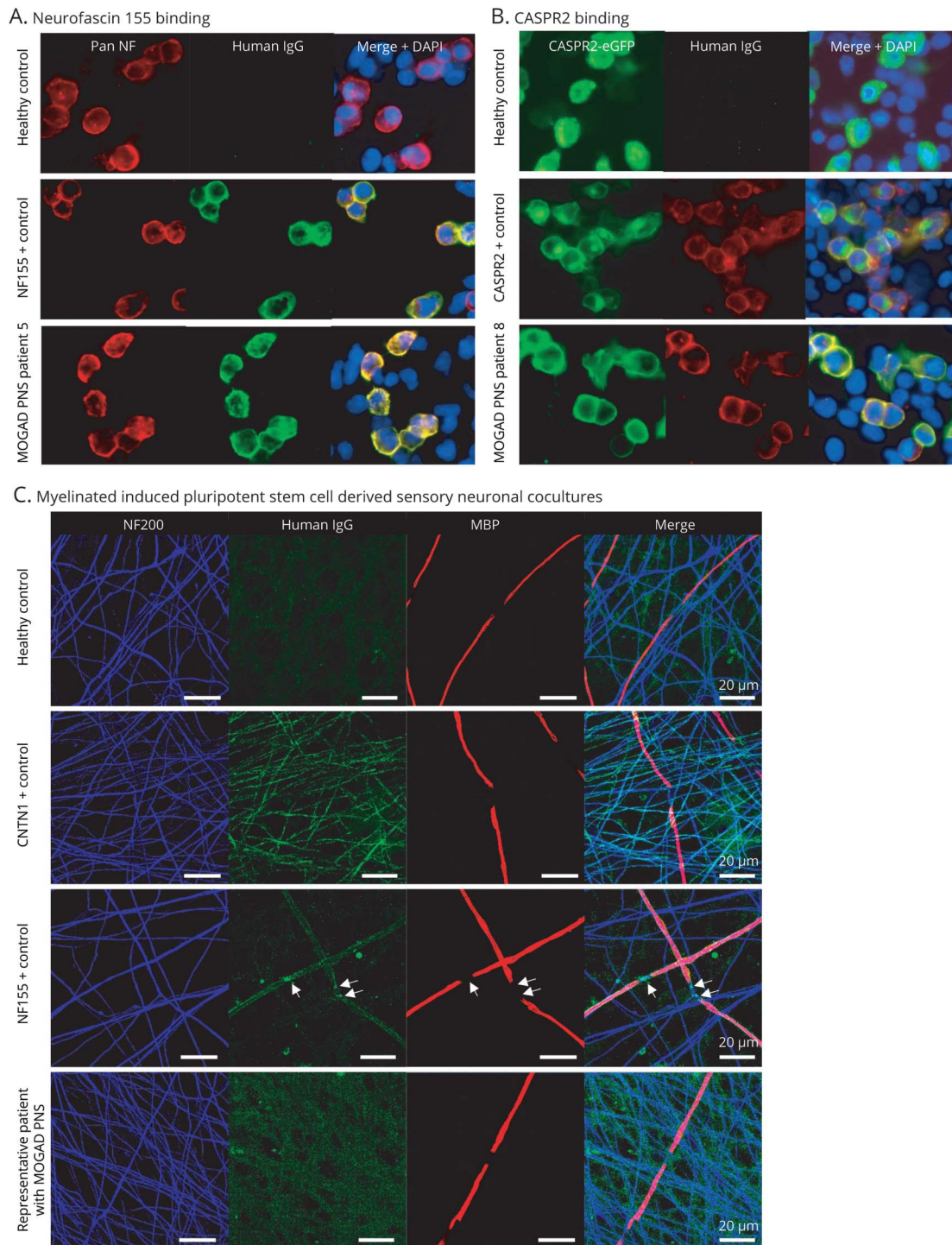

(A) Human IgG binding (green) colocalizes on the cell surface of HEK293 cells to binding of a commercial pan-neurofascin antibody (red) when cells were incubated with sera from an NF155 positive control and MOGAD PNS patient 5, but not in a healthy control. (B) Human IgG binding (red) colocalizes on the cell surface of HEK293 cells transfected with CASPR2-eGFP (green) when cells were incubated with sera from a CASPR2-positive control and MOGAD PNS patient 8, but not in a healthy control. (C) Images of serum-treated myelinating cocultures labeled with anti-human IgG antibodies (green). Anti-NF200 (blue) and anti-MBP (red) primary antibodies were used to visualize axonal processes and myelin internodes, respectively. This coculture, treated with serum from a healthy control, anti-CNTN1 antibody or anti-NF155 antibody positive controls, and a representative MOGAD PNS patient are shown. Arrows indicate the nodal/paranodal deposition of human IgG. Note lack of specific labeling in healthy control and MOGAD PNS patient serum. CASPR2 = contactin-associated protein-like 2; CNTN1 = contactin 1; DAPI 4',6-diamidino-2-phenylindole; eGFP = enhanced green fluorescent protein; IgG = immunoglobulin G; MBP = myelin basic protein; MOGAD = myelin oligodendrocyte glycoprotein antibody-associated disorder; NF = neurofascin; NF155 = neurofascin 155; NF200 = neurofilament 200; PNS = peripheral nervous system.



Although a noncompressive myeloradiculopathy would normally raise suspicion for inflammatory, infectious, and infiltrative etiologies, we propose that myeloradiculitis is increasingly identified as being associated with MOGAD and should be an early diagnostic consideration. It has long been recognized that CCPD occurs usually in the context of MS, although this is rare and biologically enigmatic.<sup>18</sup> A case report of a patient with MOGAD with CCPD who presented with multifocal demyelination and an acquired demyelinating sensory and motor neuropathy has been described.<sup>17</sup> Our case series identifies a second patient with MOGAD with CCPD who presented with concurrent LETM and AIDP.

Animal studies have identified MOG in the PNS of rodents and primates at a cytoplasmic rather than cell surface localization and have implicated contributions of MOG to neuropathic pain.<sup>19,20</sup> The significant differences in binding epitopes of MOG antibodies in humans compared with rodents<sup>5,21</sup> and the lack of surface PNS expression of MOG in humans suggest that it is less likely that MOG antibodies are driving immune-mediated PNS presentations in these patients.

A potential explanation for some patients having immunotherapy-responsive peripherally referred symptoms may be attributed to radiologically negative TM, and the patients in our cohort underwent repeated spinal imaging to exclude this possibility. A case series of 73 patients with MOGAD at first presentation of clinical myelitis highlighted an initially normal spinal MRI in 10% of patients, with half going on to develop radiologically detectable cord involvement with follow-up imaging.<sup>22</sup> Apart from the 3 patients with concurrent TM and either AIDP or myeloradiculitis, the remaining 16/19 patients in the present cohort did not have clinical or radiologic evidence suggestive of a coexistent or prior myelopathy at PNS symptom onset, and 13/16 did not have cord lesions on follow-up imaging. Although this suggests a peripheral etiology in this cohort, we acknowledge that radiologically negative cord involvement and central pain may yet be a contributing factor in some of the patients we describe with normal neurophysiology and radiology.

Another explanation for immune-mediated PNS involvement in a small group of patients with MOGAD is the presence of 2 overlapping autoantibody-mediated syndromes. Albeit rare, the coexistence of multiple autoantibodies implicated in the pathogenesis of autoimmune encephalitis and antibody-associated demyelination is now well established.<sup>23–25</sup> In this cohort, we describe 4 patients, all of whom exhibited CNS manifestations consistent with MOGAD, who were additionally positive for PNS autoantibodies.

NF155 antibodies targeting cell adhesion molecules at the paranode have been described in patients with CIDP and CCPD.<sup>26,27</sup> A previous case report demonstrates an overlap of aquaporin 4 (AQP4) antibody-positive neuromyelitis optica spectrum

disorder and NF155 antibody-associated CIDP. Our cohort highlights the novel observation of a patient with MOGAD and coexisting NF155 antibodies. Antibodies to CASPR2 are identified in autoimmune encephalitis, peripheral nerve hyperexcitability, and neuromyotonia<sup>11,28</sup> with neuropathic pain in up to 46% of patients.<sup>29,30</sup> There are reports of CASPR2 and LGI1 antibodies associated with neuropathic pain in the absence of associated CNS manifestations (<sup>29,31</sup> and Irani and Ramanathan, unpublished observations). The patient in this MOGAD PNS cohort with strongly positive CASPR2 antibodies experienced neuropathic pain with rapid amelioration of symptoms following steroid initiation. GM1 antibodies are typically associated with acute motor axonal neuropathy and MMN, although they have been described in motor neurone disease and chronic neuropathies.<sup>26,32</sup> Two patients in our cohort were positive for GM1 antibodies at low titers, with diagnoses of brachial neuritis and migrant sensory neuritis, respectively. The clinical relevance of these results requires conservative consideration.

Close to a third of patients in this cohort had distal limb pain and paresthesia either in isolation or in combination with radicular symptoms with normal neurophysiology, suggestive of a small fiber neuropathy (SFN). SFN is a painful disease characterized by the loss of unmyelinated and thinly myelinated sensory nerve fibers and often normal NCS and requires quantitative sensory testing and evaluation of intraepidermal nerve fiber density for definitive diagnosis.<sup>33</sup> The patients in this cohort who may be considered as having a SFN had the same median age at symptom onset as the patients with neurophysiologically confirmed AIDP, MMN, brachial neuritis, and myeloradiculitis; and none of the patients in this cohort had diabetes mellitus, excluding an age related or metabolic confounder. Although some of the patients with pain/paresthesia had intermittent symptoms, which were steroid responsive early in the clinical course with asymptomatic intervals, many went on to develop more long-term persistent neuropathic pain and loss of pinprick and temperature sensation in a glove and stocking distribution, suggesting that the long-term functional sequelae and pain experience of these patients are considerable.

An alternate explanation for PNS presentations identified in patients with MOGAD includes the presence of binding to as yet unidentified target antigens in the peripheral nerve sheath. However, the absence of prominent binding of patient sera IgG in a myelinating sensory neuronal co-culture system<sup>13,14</sup> does not support this assertion. Alternative etiologies include as yet unidentified immune processes that may be T cell-, cytokine-, or complement-mediated or coexisting toxic, ischemic, or metabolic processes. The partial or complete immunotherapy responsiveness of 80% of the patients with MOGAD PNS who were trialed on immunotherapy suggests an inflammatory phenomenon. Our clinical experience recognizes that PNS involvement is less common in pediatric patients with MOGAD compared with adults.



Our study is limited by the retrospective nature of case identification and characterization. Patients presenting with symptoms attributed to PNS involvement who had prior TM, which was either radiologically confirmed or clinically suspected, were excluded from this study to mitigate the confounding effect of prior TM on pain and sensory symptoms, which may have resulted in an underestimation of PNS involvement in MOGAD in this cohort. The subjective nature of how pain is experienced, the lack of SSEPs to exclude radiologically negative myelitis in some of the patients, and the lack of definitive histopathology including skin and nerve biopsies or more definitive investigations including quantitative sensory testing or autonomic function testing in the patients we describe pose additional limitations. Prospective recruitment of patients with MOGAD with PNS involvement and systematic neurophysiologic evaluation and targeted biopsies would be of value to distinguish potentially treatable inflammatory neuropathies from other etiologies including fibromyalgia.

Nevertheless, this cohort enables discussion of an emerging theme of PNS involvement in patients with MOGAD. Specifically, MOG antibodies should be considered as part of the diagnostic workup of patients who present with peripheral nerve root enhancement or enlargement, myeloradiculitis, and CCPD. In patients with known MOGAD, we now recognize challenging sensory symptoms that are attributable to the PNS, which are often immunotherapy responsive, and may be associated in a subgroup with PNS specific autoantibodies as part of an overlap syndrome. A wider awareness of autoimmune pain, detailed investigation with neurophysiology, consideration of skin or nerve biopsy, and a trial of immunotherapy in selected patients may translate to improved symptom control and quality of life in these patients and add to the literature on causes of autoimmune pain.

## Acknowledgment

The authors thank Professor Steve Vucic for allowing them to consent and recruit a number of patients from his clinic to act as controls for this study.

## Study funding

This work was supported by the National Health and Medical Research Council (NHMRC) (Australia), the Petre Foundation (Australia), Multiple Sclerosis Research Australia (Australia), the Brain Foundation, the Sydney Research Excellence Initiative 2020 Neuroimmunology Group (University of Sydney, Australia), the Wellcome Trust (UK), Medical Research Council (UK), and the GBS/CIDP Foundation International.

## Disclosure

S. Rinaldi is supported by Medical Research Council (UK), grant number MR/P008399/1 and has received speaker's honoraria from Fresenius, Alnylam, and Excemed and payments to provide expert medicolegal advice on inflammatory

neuropathies and their treatment. He has received complimentary registration and prize money from the Peripheral Nerve Society and a travel bursary from the European School of Neuroimmunology. He is a member of the GBS and Associated Inflammatory Neuropathies (GAIN) patient charity medical advisory board. He runs a not-for-profit nodal/paranodal antibody testing service at the Nuffield Department of Clinical Neurosciences, John Radcliffe Hospital, Oxford, UK, in partnership with Clinical Laboratory Immunology of Oxford University Hospitals. A. Davies receives funding from the National Institute for Health Research (NIHR) Oxford Biomedical Research Centre (BRC) and is a named inventor on a patent application (WO/2020/009437) entitled "Immune cell treatment of nerve damage." He has received speaker honorarium from the Korean Association of Immunologists and travel grants from BioLegend and the International Association for the Study of Pain. J. Fehmi reports no disclosures. H.N. Beadnall has received honoraria for presentations and advisory boards and has received educational travel support from Biogen, Sanofi-Genzyme, Merck, Novartis, and/or Roche. J. Wang reports no disclosures. T.A. Hardy has received honoraria or travel sponsorship from Bayer-Schering, Novartis, Biogen Idec, Merck Serono, Roche, Teva, Alexion, and Sanofi-Genzyme. He has received travel grant funding from MS Research Australia. He is Co-Editor of "Advances in Clinical Neuroscience and Rehabilitation." M.H. Barnett has received institutional support for research, speaking, and/or participation in advisory boards for Biogen, Merck, Novartis, Roche, Sanofi-Genzyme, and Alexion. He is a consulting neurologist for RxMx and research director for the Sydney Neuroimaging Analysis Centre. S.A. Broadley has received honoraria for attendance at advisory boards and travel sponsorship from Bayer-Schering, Biogen Idec, Merck Serono, Novartis, and Sanofi-Genzyme; has received speaker honoraria from Biogen Idec and Genzyme; and is a principal investigator for clinical trials sponsored by Biogen Idec, Novartis, ATARA, Alexion, and Genzyme. P. Waters is a coapplicant and receives royalties on patent application WO/2010/046716 (U.K. patent no. PCT/GB2009/051441) entitled "Neurological Autoimmune Disorders." The patent has been licensed to Euroimmun AG for the development of assays for LGII and other VGKC-complex antibodies. He is codirector of the Oxford Autoimmune Neurology Diagnostic Laboratory where live MOG antibody tests are run. He has received honoraria from Biogen Idec, Mereo Biopharma, Retrogenix, UBC, and Euroimmun AG; travel grants from the Guthy-Jackson Charitable Foundation; and research funding from Euroimmun AG. S.W. Reddel reports grants and personal fees from Genzyme Sanofi, personal fees and departmental support from the Government of Australia, Baxter, Biogen, CSL, and Merck; and departmental support from Novartis, outside the subject of the submitted work. S.R. Irani is supported by the Wellcome Trust (104079/Z/14/Z), the UCB- Oxford University Alliance, BMA Research Grants-Vera Down grant (2013) and Margaret Temple (2017), Fulbright UK-US commission (MS-SOCIETY research award), and Epilepsy

Research UK (P1201). The research was funded/supported by the National Institute for Health Research (NIHR) Oxford Biomedical Research Centre (BRC; the views expressed are those of the author(s) and not necessarily those of the NHS, the NIHR, or the Department of Health). S.R. Irani is a coapplicant and receives royalties on patent application WO/2010/046716 (U.K. patent no. PCT/GB2009/051441) entitled “Neurological Autoimmune Disorders.” The patent has been licensed for the development of assays for LGII and other VGKC-complex antibodies. He has received honoraria from UCB, MedImmune, ADC Therapeutics, and MedLink Neurology. F. Brilot has received research funding from the Star Scientific Foundation, The Trish Multiple Sclerosis Research Foundation, Multiple Sclerosis Research Australia, and the National Health Medical Research Council (Australia). R.C. Dale has received research funding from the Star Scientific Foundation, The Trish Multiple Sclerosis Research Foundation, Multiple Sclerosis Research Australia, the Petre Foundation, and the National Health Medical Research Council (Australia). Professor Dale has received honoraria from Biogen Idec as an invited speaker. S. Ramanathan has received research funding from the National Health and Medical Research Council (Australia), the Petre Foundation (Australia), the Brain Foundation (Australia), and the University of Sydney. She serves as a consultant on an advisory board for UCB and has been an invited speaker for Biogen and Excemed. H. Butzkueven has received an NHMRC Practitioner Fellowship; serves on advisory boards for Novartis, Biogen, and Merck; is a consultant for the MS Brain Health Steering Committee (Oxford Health Policy Forum); has received research grants from Biogen, Novartis, and Roche; and has received lecture fees from Biogen and Merck. C.L. Fraser reports no disclosures. V.S.C. Fung receives a salary from NSW Health; has received unrestricted research grants from the Michael J. Fox Foundation, AbbVie, and Merz; is on advisory boards and/or has received travel grants from AbbVie, Allergan, Cavion, Ipsen, Merz, Praxis, Seqirus, Stada, Teva, and UCB; and receives royalties from Health Press Ltd. A.P.D. Henderson and M.C. Kiernan report no disclosures. J. Lechner-Scott has accepted travel compensation from Novartis, Biogen, Roche, and Merck. Her institution receives the honoraria for talks and advisory board commitment and research grants from Biogen, Merck, Roche, Teva, and Novartis. M.P. Marriott has received travel sponsorship, honoraria, trial payments, and research and clinical support from Bayer-Schering Pharma, Biogen Idec, BioCSL, Genzyme, Novartis, and Sanofi-Aventis Genzyme. P. McCombe, M. Monif, J.D.E. Parratt, P.W. Rowe, N. Shuey, M. Slee, I. Sutton, E. Tantsis, and B. Trewin report no disclosures. A.V.d. Walt has received travel support and served on advisory boards for Novartis, Biogen, Merck Serono, Roche, and Teva. She receives grant support from the National Health and Medical Research Council of Australia and MS Research Australia. O. White and C. Yiannikas report no disclosures. Go to [Neurology.org/NN](http://Neurology.org/NN) for full disclosures.

## Publication history

Received by *Neurology: Neuroimmunology & Neuroinflammation* July 12, 2020. Accepted in final form October 16, 2020.

## Appendix 1 Authors

Name	Location	Contribution
<b>Simon Rinaldi, PhD, MRCP</b>	John Radcliffe Hospital, University of Oxford, UK	Designed and conceptualized the study; acquired and analyzed the data; drafted the manuscript and figures; and edited and revised the final draft for intellectual content
<b>Alexander Davies, PhD</b>	John Radcliffe Hospital, University of Oxford, UK	Designed and conceptualized the study; acquired and analyzed the data; drafted the manuscript and figures; and edited and revised the final draft for intellectual content
<b>Janev Fehmi, MSc</b>	John Radcliffe Hospital, University of Oxford, UK	Acquisition and analysis of data and editing and revising the final draft for intellectual content
<b>Heidi N. Beadnall, FRACP, PhD</b>	Royal Prince Alfred Hospital and Brain and Mind Centre, Sydney, Australia	Acquisition and analysis of data and editing and revising the final draft for intellectual content
<b>Justine Wang, FRACP</b>	St George Hospital, Sydney, Australia	Acquisition and analysis of data and editing and revising the final draft for intellectual content
<b>Todd A. Hardy, FRACP, PhD</b>	Concord Repatriation General Hospital, Sydney, Australia	Acquisition and analysis of data and editing and revising the final draft for intellectual content
<b>Michael H. Barnett, FRACP, PhD</b>	Royal Prince Alfred Hospital and Brain and Mind Centre, University of Sydney, Australia	Acquisition and analysis of data and editing and revising the final draft for intellectual content
<b>Simon A. Broadley, FRACP, PhD</b>	Gold Coast University Hospital and Griffith University, Australia	Acquisition and analysis of data and editing and revising the final draft for intellectual content
<b>Patrick Waters, PhD, FRCPath</b>	John Radcliffe Hospital, University of Oxford, UK	Acquisition and analysis of data and editing and revising the final draft for intellectual content
<b>Stephen W. Reddel, FRACP, PhD</b>	Concord Repatriation General Hospital and Brain and Mind Centre, Sydney, Australia	Designed and conceptualized the study; acquired and analyzed the data; and edited and revised the final draft for intellectual content
<b>Sarosh R. Irani, DPhil, FRCP</b>	John Radcliffe Hospital, University of Oxford, UK	Designed and conceptualized the study; acquired and analyzed the data; and edited and revised the final draft for intellectual content

## Appendix 1 (continued)

Name	Location	Contribution
<b>Fabienne Brilot, PhD</b>	Children's Hospital at Westmead and University of Sydney, Australia	Designed and conceptualized the study; acquired and analyzed the data; and edited and revised the final draft for intellectual content
<b>Russell C. Dale, MRCP, PhD</b>	Children's Hospital at Westmead and University of Sydney, Australia	Designed and conceptualized the study; acquired and analyzed the data; drafted the manuscript and figures; and edited and revised the final draft for intellectual content
<b>Sudarshini Ramanathan, FRACP, PhD</b>	Children's Hospital at Westmead and University of Sydney, Australia	Designed and conceptualized the study; acquired and analyzed the data; drafted the manuscript and figures; and edited and revised the final draft for intellectual content

## Appendix 2 Australian and New Zealand MOG Study Group

Helmut Butzkueven, FRACP, PhD (Multiple Sclerosis and Neuroimmunology Research Groups; Department of Neurology, Alfred Health; Department of Neuroscience, Central Clinical School, Monash University, Melbourne, Australia); Clare L. Fraser, FRANZCO (The Save Sight Institute and Sydney Eye Hospital, University of Sydney, Australia); Victor S.C. Fung, FRACP, PhD (Faculty of Medicine and Health, University of Sydney, Australia); Department of Neurology, Westmead Hospital, Sydney, Australia); Andrew P.D. Henderson, FRACP, PhD (Department of Neurology, Westmead Hospital, Sydney, Australia); Matthew C. Kiernan, FRACP, DSc (Department of Neurology, Royal Prince Alfred Hospital, Sydney, Australia); Brain and Mind Centre, University of Sydney, Australia); Jeannette Lechner-Scott, FRACP, PhD (Department of Neurology, John Hunter Hospital, Newcastle, Australia); Hunter Medical Research Institute, Faculty of Medicine and Public Health, University of Newcastle, Australia); Mark P. Marriott, FRACP, PhD (Department of Neurology, Melbourne Hospital, Australia); Eastern Health Clinical School, Monash University, Melbourne, Australia); Pamela McCombe, FRACP, PhD (University of Queensland Centre for Clinical Research, Faculty of Medicine, Brisbane, Australia); Department of Neurology, Royal Brisbane and Women's Hospital, Australia); Mastura Monif, FRACP, PhD (Multiple Sclerosis and Neuroimmunology Research Groups; Department of Neurology, Alfred Health; Department of Neuroscience, Central Clinical School, Monash University, Melbourne, Australia); John D.E. Parratt, FRACP, PhD (Faculty of Medicine and Health, University of Sydney, Australia); Department of Neurology, Royal North Shore Hospital, Sydney, Australia); Peter W. Rowe, FRACP (Department of Neurology, Perth Children's Hospital, Australia); Neil Shuey, FRACP (Neuro-ophthalmology Clinic, Royal Victorian Eye and Ear Hospital and Department of Clinical Neurosciences, St Vincent's Hospital, Melbourne, Australia); Mark Slee, FRACP, PhD (Neurology Department, College of Medicine and Public Health, Flinders University, Adelaide, Australia); Ian Sutton, FRACP (Department of Neurology, St Vincent's Hospital; University of New South Wales, Sydney, Australia); Esther Tantsis, FRACP, PhD (Brain Autoimmunity and Clinical Neuroimmunology Groups, Kids Neuroscience Centre, Kids Research at the Children's Hospital at Westmead, Sydney, Australia); TY Nelson Department of Paediatric Neurology, Children's Hospital at Westmead, Sydney, Australia); Benjamin Trewin, FRACP (Department of Neurology, Royal Prince Alfred Hospital, Sydney, Australia); Department of Neurology, Concord Repatriation General Hospital, Sydney, Australia); Anneke Van der Walt, FRACP, PhD (Multiple Sclerosis and Neuroimmunology Research Groups; Department of Neurology, Alfred Health; Department of Neuroscience, Central Clinical School, Monash University, Melbourne, Australia); Neurology Department, College of Medicine and Public Health, Flinders University, Adelaide, Australia); Owen B. White, MD, PhD (Department of Neurosciences, Central Clinical School, Monash University, Melbourne, Australia); and Con Yiannikas, FRACP, MD (Faculty of Medicine and Health, University of Sydney, Sydney, Australia); Department of Neurology, Royal North Shore Hospital, Sydney, Australia).

## References

- Schlesener HJ, Sobel RA, Linington C, Weiner HL. A monoclonal antibody against a myelin oligodendrocyte glycoprotein induces relapses and demyelination in central nervous system autoimmune disease. *J Immunol* 1987;139:4016–4021.
- Brunner C, Lassmann H, Waehneldt TV, Matthieu JM, Linington C. Differential ultrastructural localization of myelin basic protein, myelin/oligodendroglial glycoprotein, and 2',3'-cyclic nucleotide 3'-phosphodiesterase in the CNS of adult rats. *J Neurochem* 1989;52:296–304.
- Ramanathan S, Dale RC, Brilot F. Anti-MOG antibody: the history, clinical phenotype, and pathogenicity of a serum biomarker for demyelination. *Autoimmun Rev* 2016;15:307–324.
- Reindl M, Waters P. Myelin oligodendrocyte glycoprotein antibodies in neurological disease. *Nat Rev Neurol* 2019;15:89–102.
- Tea F, Lopez JA, Ramanathan S, et al. Characterization of the human myelin oligodendrocyte glycoprotein antibody response in demyelination. *Acta Neuropathol Commun* 2019;7:145.
- Reindl M, Schanda K, Woodhall M, et al. International multicenter examination of MOG antibody assays. *Neurol Neuroimmunol Neuroinflamm* 2020;7:e674. doi: 10.1212/NXI.0000000000000674.
- Ramanathan S, Reddel SW, Henderson A, et al. Antibodies to myelin oligodendrocyte glycoprotein in bilateral and recurrent optic neuritis. *Neurol Neuroimmunol Neuroinflamm* 2014;1:e40. doi: 10.1212/NXI.0000000000000640.
- Jurynczyk M, Messina S, Woodhall MR, et al. Clinical presentation and prognosis in MOG-antibody disease: a UK study. *Brain* 2017;140:3128–3138.
- Ramanathan S, Mohammad S, Tantsis E, et al. Clinical course, therapeutic responses and outcomes in relapsing MOG antibody-associated demyelination. *J Neurol Neurosurg Psychiatry* 2018;89:127–137.
- Thompson AJ, Banwell BL, Barkhof F, et al. Diagnosis of multiple sclerosis: 2017 revisions of the McDonald criteria. *Lancet Neurol* 2018;17:162–173.
- Irani SR, Alexander S, Waters P, et al. Antibodies to Kv1 potassium channel-complex proteins leucine-rich, glioma inactivated 1 protein and contactin-associated protein-2 in limbic encephalitis, Morvan's syndrome and acquired neuromyotonia. *Brain* 2010;133:2734–2748.
- Willison HJ, Veitch J, Swan AV, et al. Inter-laboratory validation of an ELISA for the determination of serum anti-ganglioside antibodies. *Eur J Neurol* 1999;6:71–77.
- Clark AJ, Kaller MS, Galino J, Willison HJ, Rinaldi S, Bennett DLH. Co-cultures with stem cell-derived human sensory neurons reveal regulators of peripheral myelination. *Brain* 2017;140:898–913.
- Wilson R, Menassa DA, Davies AJ, et al. Seronegative antibody-mediated neurology after immune checkpoint inhibitors. *Ann Clin Transl Neurol* 2018;5:640–645.
- Tantsis EM, Prelog K, Alper G, et al. Magnetic resonance imaging in enterovirus-71, myelin oligodendrocyte glycoprotein antibody, aquaporin-4 antibody, and multiple sclerosis-associated myelitis in children. *Dev Med Child Neurol* 2019;61:1108–1116.
- Sundaram S, Nair SS, Jaganmohan D, Unnikrishnan G, Nair M. Relapsing lumbosacral myeloradiculitis: an unusual presentation of MOG antibody disease. *Mult Scler* 2020;26:509–511.
- Vazquez Do Campo R, Stephens A, Marin Collazo IV, Rubin DI. MOG antibodies in combined central and peripheral demyelination syndromes. *Neurol Neuroimmunol Neuroinflamm* 2018;5:e503. doi: 10.1212/NXI.0000000000000503.
- Kamm C, Zettl UK. Autoimmune disorders affecting both the central and peripheral nervous system. *Autoimmun Rev* 2012;11:196–202.
- Pagany M, Jagodic M, Schubart A, et al. Myelin oligodendrocyte glycoprotein is expressed in the peripheral nervous system of rodents and primates. *Neurosci Lett* 2003;350:165–168.
- von Budingen HC, Mei F, Greenfield A, et al. The myelin oligodendrocyte glycoprotein directly binds nerve growth factor to modulate central axon circuitry. *J Cell Biol* 2015;210:891–898.
- Mayer MC, Breithaupt C, Reindl M, et al. Distinction and temporal stability of conformational epitopes on myelin oligodendrocyte glycoprotein recognized by patients with different inflammatory central nervous system diseases. *J Immunol* 2013;191:3594–3604.
- Sechi E, Krecke KN, Pittcock SJ, et al. Frequency and characteristics of MRI-negative myelitis associated with MOG autoantibodies. *Mult Scler* 2020;doi: 10.1177/1352458520907900.
- Titulaer MJ, Hoftberger R, Iizuka T, et al. Overlapping demyelinating syndromes and anti-N-methyl-D-aspartate receptor encephalitis. *Ann Neurol* 2014;75:411–428.
- Martinez-Hernandez E, Guasp M, Garcia-Serra A, et al. Clinical significance of anti-NMDAR concurrent with glial or neuronal surface antibodies. *Neurology* 2020;94:e2302–e2310.
- Leite MI, Coutinho E, Lana-Peixoto M, et al. Myasthenia gravis and neuromyelitis optica spectrum disorder: a multicenter study of 16 patients. *Neurology* 2012;78:1601–1607.
- Fehmi J, Scherer SS, Willison HJ, Rinaldi S. Nodes, paranodes and neuropathies. *J Neurol Neurosurg Psychiatry* 2018;89:61–71.
- Kawamura N, Yamasaki R, Yonekawa T, et al. Anti-neurofascin antibody in patients with combined central and peripheral demyelination. *Neurology* 2013;81:714–722.

28. Lang B, Makuch M, Moloney T, et al. Intracellular and non-neuronal targets of voltage-gated potassium channel complex antibodies. *J Neurol Neurosurg Psychiatry* 2017;88:353–361.
29. Xu M, Bennett DLH, Querol LA, et al. Pain and the immune system: emerging concepts of IgG-mediated autoimmune pain and immunotherapies. *J Neurol Neurosurg Psychiatry* 2020;91:177–188.
30. Gadoth A, Pittock SJ, Dubey D, et al. Expanded phenotypes and outcomes among 256 LGI1/CASPR2-IgG-positive patients. *Ann Neurol* 2017;82:79–92.
31. Klein CJ, Lennon VA, Aston PA, McKeon A, Pittock SJ. Chronic pain as a manifestation of potassium channel-complex autoimmunity. *Neurology* 2012;79:1136–1144.
32. Willison HJ, Yuki N. Peripheral neuropathies and anti-glycolipid antibodies. *Brain* 2002;125:2591–2625.
33. Devigili G, Rinaldo S, Lombardi R, et al. Diagnostic criteria for small fibre neuropathy in clinical practice and research. *Brain* 2019;142:3728–3736.



# Neurology® Neuroimmunology & Neuroinflammation

## Overlapping central and peripheral nervous system syndromes in MOG antibody–associated disorders

Simon Rinaldi, Alexander Davies, Janev Fehmi, et al.  
*Neurol Neuroimmunol Neuroinflamm* 2021;8;  
DOI 10.1212/NXI.0000000000000924

This information is current as of December 3, 2020

<b>Updated Information &amp; Services</b>	including high resolution figures, can be found at: <a href="http://nn.neurology.org/content/8/1/e924.full.html">http://nn.neurology.org/content/8/1/e924.full.html</a>
<b>References</b>	This article cites 33 articles, 10 of which you can access for free at: <a href="http://nn.neurology.org/content/8/1/e924.full.html##ref-list-1">http://nn.neurology.org/content/8/1/e924.full.html##ref-list-1</a>
<b>Subspecialty Collections</b>	This article, along with others on similar topics, appears in the following collection(s): <b>All Demyelinating disease (CNS)</b> <a href="http://nn.neurology.org/cgi/collection/all_demyelinating_disease_cns">http://nn.neurology.org/cgi/collection/all_demyelinating_disease_cns</a> <b>Neuropathic pain</b> <a href="http://nn.neurology.org/cgi/collection/neuropathic_pain">http://nn.neurology.org/cgi/collection/neuropathic_pain</a>
<b>Permissions &amp; Licensing</b>	Information about reproducing this article in parts (figures, tables) or in its entirety can be found online at: <a href="http://nn.neurology.org/misc/about.xhtml#permissions">http://nn.neurology.org/misc/about.xhtml#permissions</a>
<b>Reprints</b>	Information about ordering reprints can be found online: <a href="http://nn.neurology.org/misc/addir.xhtml#reprintsus">http://nn.neurology.org/misc/addir.xhtml#reprintsus</a>

*Neurol Neuroimmunol Neuroinflamm* is an official journal of the American Academy of Neurology. Published since April 2014, it is an open-access, online-only, continuous publication journal. Copyright Copyright © 2020 The Author(s). Published by Wolters Kluwer Health, Inc. on behalf of the American Academy of Neurology.. All rights reserved. Online ISSN: 2332-7812.

