

Happle–Tinschert, Curry–Jones and segmental basal cell naevus syndromes, overlapping disorders caused by somatic mutations in hedgehog signalling genes: the mosaic hedgehog spectrum

M.-L. Lovgren ¹, Y. Zhou,² G. Hrkčová,³ T. Dallos,³ I. Colmenero,⁴ S.R.F. Twigg² and C. Moss¹

¹Department of Dermatology and ⁴Department of Pathology, Birmingham Children's Hospital, Birmingham Women's and Children's NHS Foundation Trust, Birmingham, U.K.

²Clinical Genetics Group, MRC Weatherall Institute of Molecular Medicine, University of Oxford, John Radcliffe Hospital, Oxford, U.K.

³Department of Paediatrics, Faculty of Medicine, Comenius University in Bratislava and National Institute of Children's Diseases, Bratislava, Slovak Republic

Summary

Correspondence

Marie-Louise Lovgren.

E-mail: marie-louise.lovgren@nhs.net

Accepted for publication

17 May 2019

Funding sources

S.R.F.T. was funded by a Wellcome Senior Investigator Award (102731) to Professor Andrew O.M. Wilkie, and Y.Z. by an Action Medical Research Grant (GN2483) to S.R.F.T.

Conflicts of interest

None to declare.

Case 1 was presented as a poster at the British Association of Dermatologists Annual Meeting 2012; additional genetic information is presented in this article.^{3,4}

DOI 10.1111/bjd.18150

Happle–Tinschert syndrome (HTS) and Curry–Jones syndrome (CJS; OMIM 601707) are rare, sporadic, multisystem disorders characterized by hypo- and hyperpigmented skin patches following Blaschko's lines, plus acral skeletal and other abnormalities. The blaschkoid pattern implies mosaicism, and indeed CJS was found in 2016 to be caused by a recurrent postzygotic mutation in a gene of the hedgehog signalling pathway, namely *SMO*, c.1234C>T, p.Leu412Phe. More recently the original case of HTS was found to carry the same somatic mutation. Despite this genetic and phenotypic overlap, two significant differences remained between the two syndromes. The histological hallmark of HTS, basaloid follicular hamartomas, is not a feature of CJS. Meanwhile, the severe gastrointestinal manifestations regularly reported in CJS had not been described in HTS. We report a patient whose phenotype was entirely consistent with HTS apart from intractable constipation, and a second patient with classic features of CJS plus early-onset medulloblastoma, a feature of basal cell naevus syndrome (BCNS). Both had the same recurrent *SMO* mutation. This prompted a literature review that revealed a case with the same somatic mutation, with basaloid follicular hamartomas and other features of both CJS and BCNS. Segmental BCNS can also be caused by a somatic mutation in *PTCH1*. We thus demonstrate for the first time phenotypic and genetic overlap between HTS, CJS and segmental BCNS. All of these conditions are caused by somatic mutations in genes of the hedgehog signalling pathway and we therefore propose the unifying term 'mosaic hedgehog spectrum'.

What's already known about this topic?

- Happle–Tinschert syndrome (HTS) and Curry–Jones syndrome (CJS) are rare mosaic multisystem disorders with linear skin lesions.
- CJS is characterized by severe constipation, which has not previously been reported in HTS.
- HTS is characterized by basaloid follicular hamartomas, which are not a recognized feature of CJS.
- The recurrent mosaic *SMO* mutation found in CJS was recently reported in a patient with HTS.

What does this study add?

- We describe a patient with HTS and intractable constipation, and a case of CJS with medulloblastoma.
- Both patients had the same recurrent somatic SMO mutation also found in a case reported as segmental basal cell naevus syndrome.
- SMO functions in the hedgehog pathway, explaining phenotypic overlap between HTS, CJS and mosaic basal cell naevus syndrome.
- We propose the term 'mosaic hedgehog spectrum' for these overlapping conditions.

Curry–Jones syndrome (CJS; OMIM 601707) is characterized by, among other things, acral skeletal anomalies and hyper- and hypopigmented skin lesions following Blaschko's lines. These two features also occur in Happle–Tinschert syndrome (HTS). In 2016, Twigg *et al.* identified a recurrent postzygotic mosaic mutation in the smoothened gene (SMO), c.1234C>T, encoding p.Leu412Phe, in eight cases of CJS.¹ Prompted by the phenotypic overlap, Zenker *et al.* found the same mutation in their original patient with HTS.² There are significant differences between the two syndromes: the HTS skin lesions are typically basaloid follicular hamartomas (BFHs), which are not a known feature of CJS. Meanwhile, severe constipation characterizes CJS but is not reported in HTS. Furthermore, both have features in common with a third syndrome, mosaic basal cell naevus syndrome (BCNS).

We report two new patients with the same recurrent mutation in SMO. One has classic features of HTS with, in addition, lifelong intractable constipation. The second has classic features of CJS plus medulloblastoma. These informative patients clarify the links between the two disorders.

Case report

Case 1

A 9-year-old boy was born at term to consanguineous parents of Pakistani origin (Fig. 1a).³ He had asymmetrical congenital anomalies: rudimentary right thumb duplication, left hypoplastic thumb, great toe duplication and syndactyly, and shortened leg. There were left-sided whorled, hypopigmented lesions, some atrophic and others palpable, following Blaschko's lines on the trunk and limbs. Linear pitted hyperpigmentation affected the left palm and sole, with naevoid hypertrichosis on the dorsal foot and thigh (Fig. 1b–f). Histology of affected skin was initially reported as basal hyperpigmentation, but on review revealed BFHs (Fig. 1g) and a trichoblastoma (Fig. 1h), which was consistent with HTS.

He experienced lifelong constipation that was resistant to high-dose laxatives. Rectal biopsies and barium meal excluded Hirschsprung disease and malrotation. Abdominal radiograph and magnetic resonance imaging demonstrated large bowel distension.

DNA microarray analysis revealed a single bacterial artificial chromosome clone duplication at 5p15.2⁴ in affected skin, but not in his or his parents' blood. Higher-resolution

oligonucleotide microarray analysis did not confirm the duplication. It was considered unlikely to be clinically relevant.

Deep sequencing of SMO (Appendix S1; see Supporting Information) demonstrated the recurrent gain-of-function mutation c.1234C>T at 2.2% and 2.9% in hyper- and hypopigmented skin, respectively. The 0.2% level found in normal skin and bowel is indistinguishable from controls (data not shown); < 1% was deemed clinically insignificant (Fig. 2a).

This finding of the CJS mutation prompted review of his gastrointestinal problems. In the absence of malrotation or hamartomas, which are sometimes described in CJS, his constipation was attributed to dysmotility ('pseudo-obstruction'), also reported in CJS. Rectal washouts have been commenced and colostomy is being considered.

Case 2

A male infant was born to nonconsanguineous parents of Slovak origin, with right-sided atrophic linear hypopigmentation on the trunk and limbs and hyperpigmented pitted palmar lesions. Skeletal anomalies included right 2–3 and left 1–2 finger syndactyly, short digits and right great toe duplication with a rudimentary phalanx (Fig. 3). He also had right coloboma iridis, multiple pigmented intradermal naevi, lentigines and retained primary dentition, with two rows of teeth.

Aged 2 years, a posterior fossa medulloblastoma, World Health Organization grade IV, was successfully treated. Aged 4 years, he presented acutely with pseudo-obstruction. Magnetic resonance enterography showed small bowel nodularity and hepatic haemangiomas. Bowel resection demonstrated small bowel leiomyomas.

Aged 12 years, his height and weight remain between the 0.4th and 2nd centiles. The recurrent SMO mutation c.1234C>T was identified in the medulloblastoma (45.7% mutant SMO reads), and at insignificant levels in the blood (Fig. 2b). The skin was not biopsied. He was diagnosed with CJS.

Discussion

HTS and CJS are rare sporadic multisystem disorders. Curiously, unlike CJS, HTS has never been recognized with a McKusick number. Since 1995,⁵ 13 cases of CJS have been reported, with the causal mosaic SMO c.1234C>T mutation identified in 2016.¹ HTS was described in 2008, with

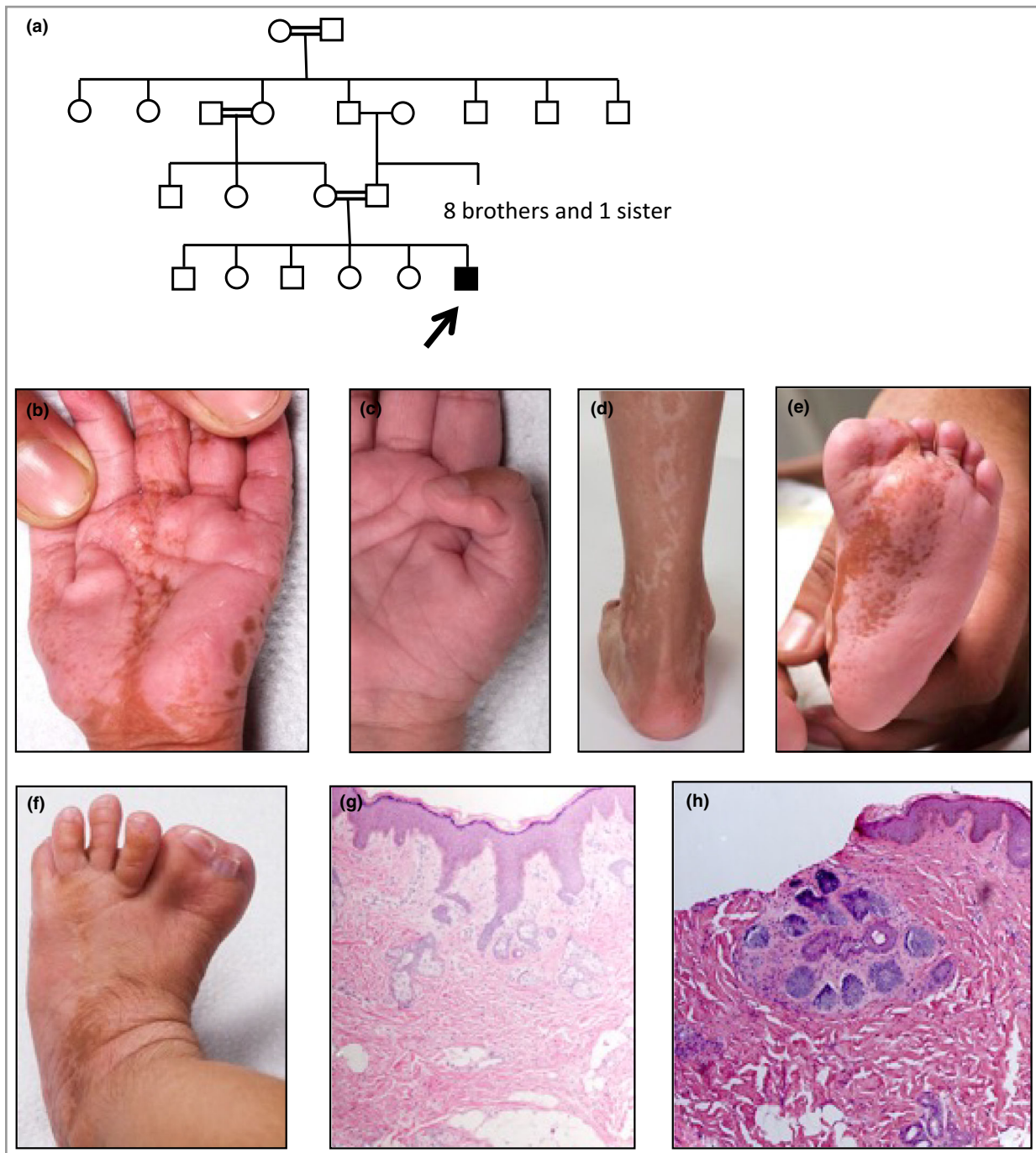

Fig 1. Pedigree, clinical images and skin histology of case 1. (a) Pedigree of case 1. The arrow indicates the proband. (b) Hypoplastic left thumb with linear hyperpigmented pitted lesions on the palm. (c) Rudimentary right thumb. (d) Linear hypopigmented streaks on the posterior left calf. (e) Linear hyperpigmented pitted lesions on the left sole. (f) Duplication and syndactyly of the left great toe. Hyperpigmented lesions with overlying hypertrichosis on the dorsum of the foot. (g) Biopsy from a hyperpigmented lesion on the left sole (e), demonstrating small buds and nests of basaloid cells arising from the epidermis with peripheral palisading, surrounded by a rim of hyalinized stroma. Within the dermis are abnormally formed sebaceous glands not associated with hairs. The features are in keeping with basaloid follicular hamartomas. Haematoxylin and eosin (HE), original magnification $\times 100$. (h) Biopsy from a hypopigmented lesion on the left calf (d), demonstrating a nodule with nests of basaloid proliferation within its own prominent stroma in the dermis, not connected to the epidermis. The features are consistent with a trichoblastoma. HE, original magnification $\times 100$.

around 14 reported cases. The genetic basis for HTS was unknown until 2018, when Zenker *et al.* demonstrated the identical mosaic *SMO* mutation in Happle's original patient

with HTS.² Our first case is only the second report of *SMO* mutation in HTS, confirming genetic overlap between HTS and CJS.

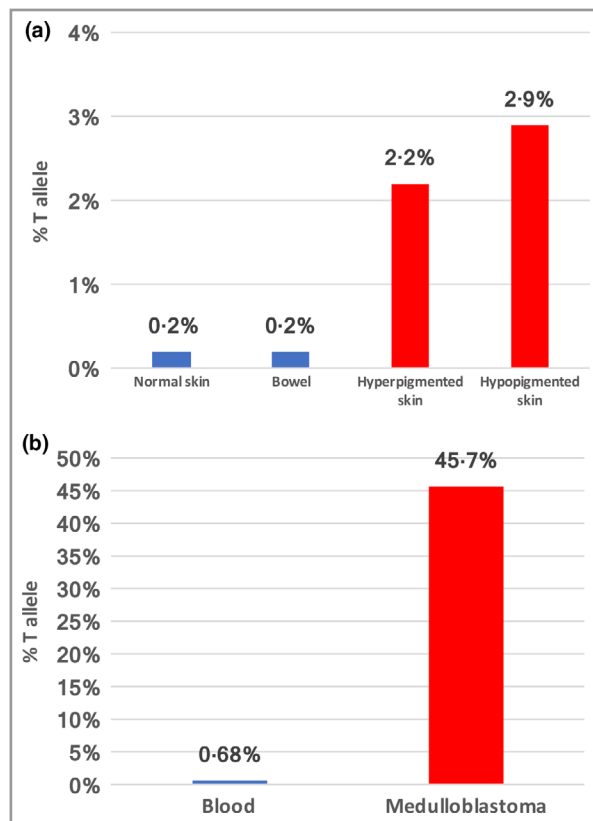

Fig 2. (a) Case 1: proportion of SMO c.1234C>T, Leu412Phe mutant T allele in the affected hyper- and hypopigmented skin (red bars) and clinically unaffected skin and bowel (blue bars). (b) Case 2: proportion of SMO c.1234C>T, Leu412Phe mutant T allele in the medulloblastoma (red bar) and blood (blue bar). Skin tissue was not available for genetic analysis.

HTS and CJS also have significant phenotypic overlap, principally cutaneous and skeletal manifestations, but also cerebral, craniofacial, ophthalmological and dental abnormalities (Table 1). The discrepant features are BFHs only reported in HTS, and gastrointestinal manifestations cardinal to CJS.⁶ Case 1 has both differentiating features: BFHs and constipation.

BFHs are benign hair follicle cell tumours presenting as atrophic or papular hypo- or hyperpigmented lesions with comedo-like plugs. Brown, punctuate lesions on plantar surfaces appear to be characteristic of HTS, and histologically show BFH. Patients with CJS show clinically similar linear hypo- or hyperpigmented lesions, including palmoplantar pitting. One case of CJS had biopsy-confirmed trichoblastomas,⁷ similar to our case, and another was reported with a naevus sebaceous.⁵ BFHs have not been reported in CJS, but our first case demonstrates that they can be missed.

Both of our cases demonstrated tissue mosaicism. Mutation levels in affected skin were low, possibly because DNA was extracted from dermal fibroblasts, while the abnormality is epidermal. The absence of mutation in bowel from case 1 may simply reflect a patchy distribution of affected cells, and we suspect the bowel sample was from an unaffected area. As

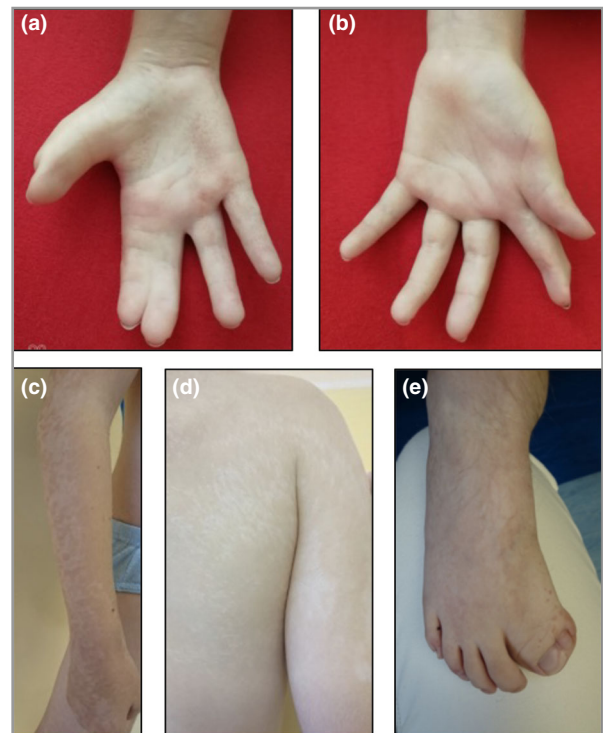

Fig 3. Clinical images of case 2. (a) Right second- and third-finger syndactyly with short digits and hyperpigmented pitted lesions. (b) Reconstructed left first- and second-finger syndactyly with brachyphalangy. (c) Right arm: linear atrophic hypopigmentation. (d) Right back and upper arm: linear atrophic hypopigmentation. (e) Right great toe duplication and syndactyly with overlying hyperpigmented lesions and hypertrichosis on the dorsum of the foot.

the levels of SMO mutation in unaffected skin and blood were also below 1% these were considered negative, as described previously.¹ In case 2, the SMO mutation was evident in medulloblastoma tissue, but other tissues were not tested. The clinical phenotype strongly suggests widespread SMO mosaicism, although this remains unproven.

Khamaysi *et al.* reported the same mosaic SMO mutation in a patient they considered to have segmental BCNS, as he fulfilled the diagnostic criteria, but whose features were interpreted by Happle and Tinschert as HTS, suggesting this is a variant of CJS.^{8,9} This patient had linear skin-coloured or pigmented lesions, comedones, pits, shortened digits and multiple basal cell carcinomas (BCCs). Interestingly he developed bowel perforation due to constipation. A palmar pit biopsy was suggestive of BFH. Khamaysi *et al.* argued that multiple BCCs were consistent with BCNS but not HTS.¹⁰ Several older reports described BCCs in patients with features suggestive of HTS,^{11–13} while basaloid hamartomas have been described in classic and segmental BCNS with PTCH1 mutations. Torrelo *et al.* reported a girl with paternally inherited BCNS and mosaicism for a second PTCH1 mutation, with asymmetrical palmar pits, hyper- and hypotrichosis, skeletal abnormalities and hyper- and hypopigmented lesions, confirmed to be BCCs and a basaloid hamartoma.¹⁴

Table 1 Clinical features of Happle–Tinschert syndrome (HTS), Curry–Jones syndrome (CJS) and basal cell naevus syndrome (BCNS)

Clinical features	HTS	CJS	BCNS
Mutation	Somatic SMO c.1234C>T	Somatic SMO c.1234C>T	SMO and PTCH1
Cutaneous	Basaloid follicular hamartomas Linear hypo- or hyperpigmented lesions Palmoplantar pitting Atrophoderma Hypertrichosis Basal cell carcinoma Hypotrichosis	Linear hypo- or hyperpigmented lesions Palmoplantar pitting Atrophoderma Hypertrichosis Trichoblastoma Naevus sebaceous	Basaloid follicular hamartomas Linear hypo- or hyperpigmented lesions Palmoplantar pitting Atrophoderma Hypertrichosis Basal cell carcinomas
Skeletal	Polydactyly or syndactyly Rib anomalies (rudimentary ribs) Limb-length anomalies	Polydactyly or syndactyly	Polydactyly or syndactyly Rib anomalies: bifid, splayed, extra rib Vertebral anomalies (bifid)
Craniofacial	Dysmorphic facies Macrocephaly Jaw tumour (ameloblastoma) Dental anomalies	Dysmorphic facies Macrocephaly Microcephaly Dental anomalies Craniosynostosis	Dysmorphic facies Macrocephaly Jaw tumour (keratocyst) Calcification of falx cerebri Cleft lip/palate
Gastrointestinal	Anal anomaly (imperforate) Colonic adenocarcinoma	Anal anomaly (stenosis) Severe constipation Myofibromas and smooth muscle hamartomas Malrotation	Severe constipation
Cerebral	Medulloblastoma Cerebral malformations Developmental delay Optic glioma or meningioma	Medulloblastoma Cerebral malformations Developmental delay	Medulloblastoma
Ophthalmic	Cataract Microphthalmia Coloboma	Cataract Microphthalmia Coloboma Glaucoma Cryptorchidism	Cataract Microphthalmia Coloboma Glaucoma, developmental defects Ovarian fibromas Cardiac fibromas
Gonadal			
Other			

Eleven features found in all three syndromes are bold. Of the 39 features listed, 15 are shared between HTS and CJS, 12 between CJS and BCNS, and 15 between HTS and BCNS.

Both our cases demonstrate features associated with BCNS. In case 1, palmar and plantar pits are a major criterion for BCNS, and polydactyly is a minor feature; radiographs did not show other skeletal BCNS manifestations. Case 2 had sufficient criteria to diagnose BCNS, having pitted palmar lesions (major criteria), with polydactyly and medulloblastoma (minor criteria). No calcification of the falx cerebri or vertebral abnormalities were detected on X-ray imaging. Thus, there is phenotypic overlap between the three conditions: HTS, CJS and BCNS.

The somatic SMO c.1234C>T mutation has been identified in isolated cases of BCC, ameloblastoma, meningioma and medulloblastoma. These tumours also occur in HTS and CJS.^{7,15} The SMO mutation leads to constitutive activation of the hedgehog–patched–GLI pathway,¹ with resultant cell proliferation and tumorigenesis. This explains the similarity of HTS and CJS to BCNS, which is usually caused by upstream heterozygous PTCH1 inactivating mutations that result in SMO activation. These three conditions – HTS, CJS and segmental BCNS – could be considered a spectrum of

mosaic hedgehog disorders caused by postzygotic mutations in hedgehog signalling genes. The phenotypic heterogeneity, despite a shared molecular basis, is likely due to timing of the mutation, tissue distribution and the consequent mutant load. Identification of the SMO mutation offers new therapeutic possibilities including vismodegib, an SMO inhibitor. Recognition of genetic overlaps between disparate conditions facilitates a fresh look at symptoms and therapeutic options.

References

- Twigg SRF, Hufnagel RB, Miller KA *et al.* A recurrent mosaic mutation in SMO, encoding the hedgehog signal transducer smoothed, is the major cause of Curry–Jones syndrome. *Am J Hum Genet* 2016; **98**:1256–65.
- Zenker M, Tinschert S, Wieland I *et al.* A postzygotic SMO mutation caused the original case of Happle–Tinschert syndrome. *Acta Derm Venereol* 2018; **98**:534–35.
- Lovgren M-L, Twigg S, Moss C. Mosaic SMO mutation in a patient with linear basal follicular hamartomas confirms Happle–Tinschert

- syndrome as a variant of Curry-Jones syndrome. *Br J Dermatol* 2018; **179** (Suppl. 1):78.
- 4 Kwok C, Merchant W, Brundler M *et al.* Happle-Tinschert syndrome: two cases with clues to the pathogenesis. *Br J Dermatol* 2012; **167** (Suppl. 1):135.
 - 5 Temple IK, Eccles DM, Winter RM *et al.* Craniofacial abnormalities, agenesis of the corpus callosum, polysyndactyly and abnormal skin and gut development – the Curry Jones syndrome. *Clin Dysmorphol* 1995; **4**:116–29.
 - 6 Wigby K, Twigg SRF, Broderick R *et al.* Gastrointestinal disorders in Curry-Jones syndrome: clinical and molecular insights from an affected newborn. *Am J Med Genet A* 2017; **173**:1586–92.
 - 7 Grange DK, Clericuzio CL, Bayliss SJ *et al.* Two new patients with Curry-Jones syndrome with trichoblastoma and medulloblastoma suggest an etiologic role of the sonic hedgehog-patched-GLI pathway. *Am J Med Genet A* 2008; **146A**:2589–97.
 - 8 Khamaysi Z, Bochner R, Indelman M *et al.* Segmental basal cell naevus syndrome caused by an activating mutation in smoothened. *Br J Dermatol* 2016; **175**:178–81.
 - 9 Happle R, Tinschert S. Happle-Tinschert syndrome can be caused by a mosaic SMO mutation and is suggested to be a variant of Curry-Jones syndrome. *Br J Dermatol* 2016; **175**:1108.
 - 10 Khamaysi Z, Sprecher E, Bergman R. Happle-Tinschert syndrome can be caused by a mosaic SMO mutation and is suggested to be a variant of Curry-Jones syndrome: reply from the authors. *Br J Dermatol* 2016; **175**:1109.
 - 11 Alpsy E, Durusoy C, Ozbilim G *et al.* Nevus comedonicus syndrome: a case associated with multiple basal cell carcinomas and a rudimentary toe. *Int J Dermatol* 2005; **44**:499–501.
 - 12 Waxweiler WT, Adigun CG, Groben P *et al.* A novel phenotype with features of basal cell nevus syndrome and basaloid follicular hamartoma syndrome. *J Am Acad Dermatol* 2011; **65**:e17–19.
 - 13 Carney RG. Linear unilateral basal-cell nevus with comedones; report of a case. *AMA Arch Dermatol Syphilol* 1952; **65**:471–6.
 - 14 Torreló A, Hernández-Martín A, Bueno E *et al.* Molecular evidence of type 2 mosaicism in Gorlin syndrome. *Br J Dermatol* 2013; **169**:1342–5.
 - 15 Itin PH. Happle-Tinschert syndrome. Segmentally arranged basaloid follicular hamartomas, linear atrophoderma with hypo- and hyperpigmentation, enamel defects, ipsilateral hypertrichosis, and skeletal and cerebral anomalies. *Dermatology* 2009; **218**:221–5.

Supporting Information

Additional Supporting Information may be found in the online version of this article at the publisher's website:

Appendix S1 SMO sequencing method.